

AperTO - Archivio Istituzionale Open Access dell'Università di Torino

Genetic analysis of a morphologically heterogeneous ovarian endometrioid carcinoma

This is the author's manuscript

Original Citation:

Availability:

This version is available <http://hdl.handle.net/2318/1640577> since 2017-05-30T15:05:18Z

Published version:

DOI:10.1111/his.13240

Terms of use:

Open Access

Anyone can freely access the full text of works made available as "Open Access". Works made available under a Creative Commons license can be used according to the terms and conditions of said license. Use of all other works requires consent of the right holder (author or publisher) if not exempted from copyright protection by the applicable law.

(Article begins on next page)



UNIVERSITÀ DEGLI STUDI DI TORINO

This is an author version of the contribution published on:

Questa è la versione dell'autore dell'opera:

Genetic analysis of a morphologically heterogeneous ovarian endometrioid carcinoma.

Geyer FC, Pareja F, Burke KA, Schultheis AM, Hussein YR, Ye J, De Filippo MR, Marchio C, Macedo GS, Piscuoglio S, Lim RS, Toy E, Murali R, Jungbluth AA, Reis-Filho JS, Soslow RA, Weigelt B.

Histopathology. 2017 Apr 18. doi: 10.1111/his.13240

The definitive version is available at:

La versione definitiva è disponibile alla URL:

<http://onlinelibrary.wiley.com/doi/10.1111/his.13240/abstract>

Genetic analysis of a morphologically heterogeneous ovarian endometrioid carcinoma

Felipe C Geyer^{1*}, Fresia Pareja^{1*}, Kathleen A Burke¹, Anne M Schultheis¹, Yaser R Hussein¹,
Jiqing Ye², Maria R De Filippo¹, Caterina Marchio^{1,3}, Gabriel S Macedo¹, Salvatore
Piscuoglio¹, Raymond S Lim¹, Eugene Toy⁴, Rajmohan Murali¹, Achim A Jungbluth¹, Jorge S
Reis-Filho¹, Robert A Soslow¹, Britta Weigelt¹

* Equal contribution.

Department of Pathology, Memorial Sloan Kettering Cancer Center, New York, NY, USA

Department of Pathology, Rochester General Hospital, Rochester, NY, USA

Department of Medical Sciences, University of Turin, Turin, Italy

Department of Obstetrics and Gynecology, Rochester General Hospital, Rochester, NY,

Correspondence to:

Britta Weigelt, PhD; Department of Pathology, Memorial Sloan Kettering Cancer
Center, 1275 York Avenue, New York, NY 10065, USA. Email: weigeltb@mskcc.org; Tel: +1-
212-639-2332, Fax: +1-212-639-2502;

Robert A Soslow, MD; Department of Pathology, Memorial Sloan Kettering Cancer Center,
1275 York Avenue, New York, NY 10065, USA. Email: soslowr@mskcc.org; Tel: +1-212-
639-5905, Fax: +1-212-717-3203

Running title: Heterogeneity in an ovarian endometrioid carcinoma

Conflicts of interest: The authors have no conflict of interest to declare.

ABSTRACT

Aims: Low-grade ovarian endometrioid carcinomas may be associated with high-grade components. Whether the latter are clonally-related to and originate from the low-grade endometrioid carcinoma remains unclear. Here we employed massively parallel sequencing to characterize the genomic landscape and clonal relatedness of an ovarian endometrioid carcinoma containing low- and high-grade components.

Methods and Results: DNA samples extracted from each tumor component (low-grade endometrioid, high-grade anaplastic, high-grade squamous) and matched normal tissue were subjected to targeted massively parallel sequencing using the 410 gene Integrated Mutation Profiling of Actionable Cancer Targets (MSK-IMPACT) sequencing assay. Somatic single nucleotide variants, small insertions and deletions, and copy number alterations were detected by state-of-the-art bioinformatics algorithms, and validated with orthogonal methods. The endometrioid carcinoma and the associated high-grade components shared copy number alterations and four clonal mutations, including *SMARCA4* mutations, which resulted in loss of BRG1 expression. Subclonal mutations and mutations restricted to single components were also identified, such as distinct *TP53* mutations restricted to each histologic component.

Conclusions: Histologically distinct components of ovarian endometrioid carcinomas may display intra-tumor genetic heterogeneity but be clonally related, harboring a complex clonal composition. In the present case, *SMARCA4* mutations were likely early events, whereas *TP53* somatic mutations were acquired later in evolution.

Keywords: Ovarian endometrioid carcinoma, high-grade transformation, massively parallel sequencing, mucinous metaplasia, copy number analysis, immunohistochemistry.

INTRODUCTION

Ovarian endometrioid carcinomas (OECs) constitute 10-15% of ovarian carcinomas¹ and closely resemble their uterine counterparts, being mostly low-grade, with frequent squamous differentiation, and unusual morphologic patterns such as mucinous differentiation.^{2, 3} Highgrade OECs are relatively uncommon,³ and their repertoire of somatic genetic alterations has yet to be fully characterized.⁴ Rarer is the coexistence of low-grade and high-grade areas within OECs.⁵

Massively parallel sequencing has revealed the phenomenon of intra-tumor genetic heterogeneity in cancer,⁶ which may correlate with histologic heterogeneity.⁷ Here we analyze a case of a low-grade OEC with mucinous differentiation and histologically distinct high-grade components to define their repertoire of somatic genetic alterations, their clonal relatedness, and whether the low-grade OEC constituted the substrate from which the highgrade components originated.

MATERIALS AND METHODS

Histopathologic, immunohistochemical and fluorescence *in situ* hybridization (FISH) analysis

Upon approval from the local Institutional Review Board and written informed consent from the patient, the case was retrieved from the Department of Pathology, Rochester General Hospital and histologically characterized based on WHO criteria.¹ The details of the immunohistochemical analysis (Supplementary Table S1) and *ERBB2* (*HER2*) dual-color FISH⁸ are described in Supplementary Methods.

Targeted capture massively parallel and Sanger sequencing

DNA samples extracted from histologically distinct tumor components, separately microdissected as previously described,⁷ and normal tissue were subjected to MSK-IMPACT (410 key cancer genes), as previously described.^{9, 10} Bioinformatic analyses for the identification of somatic mutations, their potential functional effect, copy number alterations (CNAs), cancer cell fractions (CCFs) and mutational signatures,^{9, 11-17} and for assessing clonal relatedness⁹ were performed as previously described (Supplementary Methods).⁹ Sequencing data were deposited into the NCBI Sequence Read Archive, under accession code SRP059543. Selected somatic mutations identified by MSK-IMPACT sequencing and restricted to one or two of the tumor components (n=64) were validated using high-depth targeted amplicon re-sequencing (Supplementary Table S2), and confirmed the accuracy of MSK-IMPACT results, with a validation rate of 98.7%.^{9, 11, 12, 18} Sanger sequencing was employed to investigate the presence of hotspot somatic mutations of *POLD1*, as previously described¹⁸ (Supplementary Methods; Supplementary Table S3).

RESULTS

Case presentation

A 68-year-old female presented with a left complex solid-cystic ovarian mass, measuring 20.0x15.0 cm. Histologically the tumor was a grade 1 endometrioid carcinoma with mucinous differentiation and microscopically discrete foci of high-grade anaplastic carcinoma with rhabdoid/undifferentiated features, high-grade squamous cell carcinoma, and spindle cell sarcoma-like areas (Figure 1A). Tumor stage was pT1aN0. The patient did not receive adjuvant chemotherapy or radiotherapy, and is currently without evidence of disease 28 months after diagnosis.

Repertoire of somatic genetic alterations

Whilst the reactive sarcoma-like component lacked CNAs and likely constituted reactive stroma, the low-grade endometrioid carcinoma and high-grade anaplastic and squamous cell carcinomas displayed relatively simple genomes but shared focal similar CNAs (Figure 1B, Supplementary Figure S1, Supplementary Table S4), including 17p losses and 17q gains. Amplification of 17q, encompassing the *ERBB2* locus, was identified in the endometrioid carcinoma, whereas the anaplastic carcinoma and squamous cell carcinoma harbored gains of 17q (Figure 1B, Supplementary Figure S1). FISH analysis validated these CNAs, but revealed heterogeneous *ERBB2* amplification across components, characterized by an anatomically distinct amplified tumor population within the endometrioid carcinoma, and by admixed amplified and non-amplified cells in the anaplastic and squamous cell carcinomas (Figure 1C).

MSK-IMPACT yielded a median depth of coverage of 425x (range 409x-536x; Supplementary Table S5) and, at variance with CNAs, revealed a high mutation burden. In total, we identified 101 non-synonymous somatic mutations affecting 69 genes, 39 of which were pathogenic or potentially pathogenic mutations (Figure 2A, Supplementary Figure S2, Supplementary Table S6). No mutations were found in the sarcoma-like area, confirming its likely non-neoplastic nature.

Given the high mutation load, we sought to define whether this case harbored genetic alterations consistent with a mutator phenotype.¹⁹ A clonal somatic missense *POLE* mutation (E349K) was identified by MSK-IMPACT in both high-grade carcinoma components, however it did not target a hotspot and was predicted to be non-pathogenic. *POLD1* somatic hotspot mutations were not identified by Sanger sequencing (data not shown). All carcinomas retained MSH2, MSH6, MLH1 and PMS2 immunohistochemical expression, indicating DNA mismatch repair (MMR)-proficiency (Supplementary Figure S3). Furthermore, germline hereditary cancer gene testing (Myriad myRisk), including MMR genes, revealed no mutations (data not

shown). Given the lack of evidence of a hyper- or ultra-mutator phenotype, we investigated the mutational signatures that shaped the genomes of the histologically distinct components.²⁰ All samples harboring somatic mutations displayed the mutational signature 2 (Figure 2B), which has been linked to tumors with a high mutation burden and is associated with the APOBEC cytidine deaminase activity. No somatic mutations or CNAs affecting APOBEC family genes were detected in the samples analyzed.

In agreement with the CNA analysis, the carcinoma components shared nine identical somatic mutations. Four of these shared mutations were clonal (i.e. estimated by ABSOLUTE²¹ to be present in virtually all cancer cells of the lesion analyzed) and truncal (i.e. present as clonal events in all neoplastic components analyzed). These likely early genetic events included missense mutations targeting *NOTCH3* and *MDC1*, and concurrent nonsense and missense mutations affecting *SMARCA4* (Y439* and K1390N, Figure 2A, Supplementary Figure S2, Supplementary Table S6), suggesting an early bi-allelic inactivation of *SMARCA4*. Indeed, immunohistochemistry revealed no expression of BRG1, the protein product of *SMARCA4*, in all carcinoma components (Figure 2C).

Of 101 non-synonymous mutations, 9%, 12% and 52% were restricted to the squamous cell, anaplastic and endometrioid carcinoma components, respectively, some of which may contribute to the distinct phenotype of each specific component of this case (Figure 2A, Supplementary Figure S2, Supplementary Table S6). Nineteen mutations were shared solely by the high-grade squamous cell and anaplastic carcinomas, including likely-pathogenic mutations affecting *CDKN2A*, *PTEN*, *PIK3R1* and *APC*. Consistent with these findings, *PTEN* expression was detected in the endometrioid carcinoma, whereas it was markedly reduced in the anaplastic and squamous cell carcinomas (Figure 2C). *TP53* was inactivated in the endometrioid, anaplastic and squamous cell carcinomas by distinct clonal somatic mutations (E180K, Q331*, and E285K mutations, respectively), all coupled with LOH of the wild-type

allele (Figure 2A, Supplementary Table S6), providing evidence of convergent evolution.²² As expected,²³ the two missense mutations present in the endometrioid and squamous cell carcinoma resulted in p53 overexpression, whereas the truncating mutation in the anaplastic carcinoma resulted in weak patchy p53 protein expression (Figure 2C).

Clonal relatedness and decomposition

A formal clonal relatedness analysis based on all somatic mutations demonstrated that the endometrioid, anaplastic and squamous cell carcinoma components were clonally related ($p < 0.05$, Supplementary Figure S4). Given the clonal nature of the components, we next performed a clonal decomposition analysis (Figure 2D), which suggested that *SMARCA4* mutations were among the earliest genetic events. The endometrioid carcinoma evolved separately with the acquisition of clonal mutations affecting *CDK12*, *MLH1* and *MAPK1*, whereas the anaplastic and squamous cell carcinomas stemmed from a common ancestor, sharing several clonal mutations, including those affecting *CDKN2A*, *POLE* and *ERBB2*. *TP53* mutations and *ERBB2* amplification likely constituted later events in the tumor evolution.

DISCUSSION

Coexisting low-grade OEC and high-grade carcinoma components may be clonally related and display complex clonal architecture, with substantial intra-tumor heterogeneity. In the present case, bi-allelic inactivation of *SMARCA4* associated with lack of BRG1 expression was a truncal genetic event, potentially driving its early development. Subclonal alterations, as well as mutations restricted to one or two components were identified. The presence of unique *TP53* somatic mutations and subclonal heterogeneous *ERBB2* amplification in the different components suggest clonal evolution and a convergent evolution²² in the progression to the histologically distinct carcinoma components.

SMARCA4 encodes for BRG1, a catalytic unit of the ATP-dependent switching and sucrose non-fermenting (SWI/SNF) chromatin regulators complex, frequently mutated in human malignancies.^{24, 25} Somatic and germline *SMARCA4* mutations underpin a panoply of carcinomas, often displaying a rhabdoid phenotype,²⁶ such as ovarian small cell carcinoma, hypercalcemic type.²⁶⁻²⁹ and the undifferentiated components of dedifferentiated endometrial carcinomas.^{30, 31} Our observation of bi-allelic inactivation of *SMARCA4* in this case illustrates that loss of function of this gene is not necessarily restricted to tumors with a rhabdoid phenotype.

The marked morphologic heterogeneity and high mutational burden of the case presented herein are reminiscent of those observed in *POLE* ultra-mutated or MMR-deficient hypermutated endometrial carcinomas.^{32, 33} This case, however, harbored neither DNA mismatch repair alterations nor *POLD* or *POLE* hotspot mutations. Rather, an enrichment for mutations consistent with the action of APOBEC cytidine deaminases was detected. Importantly, however, loss of *SMARCA4* function has been linked to genetic instability and high mutational burden,³⁴ and may provide another basis for the high mutational load and genetic and morphologic intra-tumor heterogeneity observed in the present case.

In conclusion, our study revealed that intra-tumor histologic heterogeneity in an OEC may be underpinned by, or at least coincidental with, genetic heterogeneity. The unusual high-grade histologic components were however clonally related to the low-grade OEC, and the genetic alterations detected are consistent with convergent evolution in the progression of this tumor. Finally, our findings warrant further investigation of the role of chromatin remodeling genes in the development of genetically unstable low-grade OEC undergoing progression to high-grade carcinomas.

ACKNOWLEDGEMENTS

Research reported in this paper was supported in part by a Cancer Center Support Grant of the National Institutes of Health/National Cancer Institute (P30CA008748). The content is solely the responsibility of the authors and does not necessarily represent the official views of the National Institutes of Health. AMS was funded by a stipend from the German Cancer Aid (Dr. Mildred Scheel Stiftung). CM is funded by the Italian Association of Cancer Research (AIRC, MFAG13310). JSR-F is funded in part by a Breast Cancer Research Foundation grant.

AUTHORS' CONTRIBUTIONS

J.S.R.-F, R.A.S. and B.W conceived the study. J.Y. provided tissue samples and clinical data. F.C.G., A.M.S., Y.R.H, R.M. and R.A.S. performed pathology review. F.C.G., F.P., A.M.S, G.S.M., S.P., E.T. and A.A.J. performed experiments. K.A.B., M.R.F. and R.S.L. performed bioinformatics analyses. F.C.G, F.P., J.S.R.-F. and B.W. wrote the first manuscript, which was reviewed by all co-authors.

LIST OF ABBREVIATIONS

Cancer cell fraction (CCF), copy number alteration (CNA), fluorescence *in situ* hybridization (FISH), loss of heterozygosity (LOH), Memorial Sloan Kettering Cancer Center (MSKCC), Integrated Mutation Profiling of Actionable Cancer Targets (MSK-IMPACT).

LIST OF ONLINE SUPPORTING INFORMATION

Supplementary Methods

Supplementary Table S1: Antibodies, dilutions, antigen retrieval methods and scoring systems for the immunohistochemical analyses performed.

Supplementary Table S2: List of primers used for the validation of mutations identified by targeted massively parallel sequencing (MSK-IMPACT) using amplicon re-sequencing.

Supplementary Table S3: Primer sets used for *POLD1* Sanger sequencing.

Supplementary Table S4: List of copy number alterations identified by massively parallel sequencing (MSK-IMPACT) in the different tumor components.

Supplementary Table S5: Sequencing statistics of the targeted massively parallel sequencing (MSK-IMPACT) performed.

Supplementary Table S6: List of mutations identified by targeted massively parallel sequencing (MSK-IMPACT) in the different tumor components.

Supplementary Figure S1: Genome plots of the endometrioid carcinoma with mucinous differentiation, and the anaplastic carcinoma, squamous cell carcinoma and sarcoma-like components.

Supplementary Figure S2: Repertoire of somatic mutations of the endometrioid carcinoma with mucinous differentiation, and the anaplastic carcinoma and squamous cell carcinoma components.

Supplementary Figure S3: Immunohistochemical analysis of DNA mismatch repair proteins.

Supplementary Figure S4: Clonal relatedness analysis of the endometrioid carcinoma with mucinous differentiation, and the anaplastic carcinoma and squamous cell carcinoma components.

REFERENCES

1. Kurman RJ, Carcangiu ML, Herrington CS, Young RH, World Health Organization, International Agency for Research on Cancer eds. *WHO classification of tumours of female reproductive organs*. Lyon: IARC, 2014.
2. McCluggage WG. My approach to and thoughts on the typing of ovarian carcinomas. *J Clin Pathol* 2008;**61**;152-163.
3. Lim D, Murali R, Murray MP, Veras E, Park KJ, Soslow RA. Morphological and immunohistochemical reevaluation of tumors initially diagnosed as ovarian endometrioid carcinoma with emphasis on high-grade tumors. *Am J Surg Pathol* 2016;**40**;302-312.
4. Ryland GL, Hunter SM, Doyle MA *et al*. Mutational landscape of mucinous ovarian carcinoma and its neoplastic precursors. *Genome Med*, 2015;87.
5. Chen L, Pang S, Shen Y *et al*. Low-grade endometrioid carcinoma of the ovary associated with undifferentiated carcinoma: Case report and review of the literature. *Int J Clin Pathol* 2014;**7**;4422-4427.
6. McGranahan N, Swanton C. Biological and therapeutic impact of intratumor heterogeneity in cancer evolution. *Cancer Cell* 2015;**27**;15-26.
7. Geyer FC, Weigelt B, Natrajan R *et al*. Molecular analysis reveals a genetic basis for the phenotypic diversity of metaplastic breast carcinomas. *J Pathol* 2010;**220**;562-573.
8. Sakr RA, Weigelt B, Chandralapaty S *et al*. Pi3k pathway activation in high-grade ductal carcinoma in situ--implications for progression to invasive breast carcinoma. *Clin Cancer Res* 2014;**20**;2326-2337.
9. Schultheis AM, Ng CK, De Filippo MR *et al*. Massively parallel sequencing-based clonality analysis of synchronous endometrioid endometrial and ovarian carcinomas. *J Natl Cancer Inst* 2016;**108**;djv427.
10. Cheng DT, Mitchell T, Zehir A *et al*. Msk-impact: A hybridization capture-based nextgeneration sequencing clinical assay for solid tumor molecular oncology. *J Mol Diagn* 2015;**7**;251-264.

11. Li H, Durbin R. Fast and accurate short read alignment with burrows-wheeler transform. *Bioinformatics* 2009;**25**;1754-1760.
12. McKenna A, Hanna M, Banks E *et al*. The genome analysis toolkit: A mapreduce framework for analyzing next-generation DNA sequencing data. *Genome Res* 2010;**20**;1297-
13. Cibulskis K, Lawrence MS, Carter SL *et al*. Sensitive detection of somatic point mutations in impure and heterogeneous cancer samples. *Nat Biotechnol* 2013;**31**;213-219.
14. Saunders CT, Wong WS, Swamy S, Becq J, Murray LJ, Cheetham RK. Strelka: Accurate somatic small-variant calling from sequenced tumor-normal sample pairs. *Bioinformatics* 2012;**28**;1811-1817.
15. Koboldt DC, Zhang Q, Larson DE *et al*. VarScan 2: Somatic mutation and copy number alteration discovery in cancer by exome sequencing. *Genome Res* 2012;**22**;568-
16. Shen R, Seshan VE. Facets: Allele-specific copy number and clonal heterogeneity analysis tool for high-throughput DNA sequencing. *Nucleic Acids Res* 2016;**44**;e131.
17. Carter H, Chen S, Isik L *et al*. Cancer-specific high-throughput annotation of somatic mutations: Computational prediction of driver missense mutations. *Cancer Res* 2009;**69**;6660-6667.
18. Weinreb I, Piscuoglio S, Martelotto LG *et al*. Hotspot activating prkd1 somatic mutations in polymorphous low-grade adenocarcinomas of the salivary glands. *Nat Genet* 2014;**46**;1166-1169.
19. Palles C, Cazier JB, Howarth KM *et al*. Germline mutations affecting the proofreading domains of pole and pold1 predispose to colorectal adenomas and carcinomas. *Nat Genet* 2013;**45**;136-144.
20. Alexandrov LB, Nik-Zainal S, Wedge DC *et al*. Signatures of mutational processes in human cancer. *Nature* 2013;**500**;415-421.
21. Carter SL, Cibulskis K, Helman E *et al*. Absolute quantification of somatic DNA alterations in human cancer. *Nat Biotechnol* 2012;**30**;413-421.
22. Ashworth A, Lord CJ, Reis-Filho JS. Genetic interactions in cancer progression and treatment. *Cell* 2011;**145**;30-38.

23. Yemelyanova A, Vang R, Kshirsagar M *et al.* Immunohistochemical staining patterns of p53 can serve as a surrogate marker for tp53 mutations in ovarian carcinoma: An immunohistochemical and nucleotide sequencing analysis. *Mod Pathol* 2011;**24**;1248-1253.
24. Kadoch C, Hargreaves DC, Hodges C *et al.* Proteomic and bioinformatic analysis of mammalian swi/snf complexes identifies extensive roles in human malignancy. *Nat Genet* 2013;**45**;592-601.
25. Shain AH, Pollack JR. The spectrum of swi/snf mutations, ubiquitous in human cancers. *PLOS one* 2013;**8**;e55119.
26. Witkowski L, Carrot-Zhang J, Albrecht S *et al.* Germline and somatic smarca4 mutations characterize small cell carcinoma of the ovary, hypercalcemic type. *Nat Genet* 2014;**46**;438-443.
27. Jelinic P, Mueller JJ, Olvera N *et al.* Recurrent smarca4 mutations in small cell carcinoma of the ovary. *Nat Genet* 2014;**46**;424-426.
28. Kupryjanczyk J, Dansonka-Mieszkowska A, Moes-Sosnowska J *et al.* Ovarian small cell carcinoma of hypercalcemic type - evidence of germline origin and smarca4 gene inactivation. A pilot study. *Pol J Pathol* 2013;**64**;238-246.
29. Ramos P, Karnezis AN, Craig DW *et al.* Small cell carcinoma of the ovary, hypercalcemic type, displays frequent inactivating germline and somatic mutations in smarca4. *Nat Genet* 2014;**46**;427-429.
30. Karnezis AN, Hoang LN, Coatham M *et al.* Loss of switch/sucrose non-fermenting complex protein expression is associated with dedifferentiation in endometrial carcinomas. *Mod Pathol* 2016;**29**;302-314.
31. Strehl JD, Wachter DL, Fiedler J *et al.* Pattern of smarcb1 (ini1) and smarca4 (brg1) in poorly differentiated endometrioid adenocarcinoma of the uterus: Analysis of a series with emphasis on a novel smarca4-deficient dedifferentiated rhabdoid variant. *Ann Diag Pathol* 2015;**19**;198-202.
32. Cancer Genome Atlas Research N, Kandoth C, Schultz N *et al.* Integrated genomic characterization of endometrial carcinoma. *Nature* 2013;**497**;67-73.

33. Hussein YR, Weigelt B, Levine DA *et al.* Clinicopathological analysis of endometrial carcinomas harboring somatic pole exonuclease domain mutations. *Mod Pathol* 2015;**28**;505-514.
34. Huang HT, Chen SM, Pan LB, Yao J, Ma HT. Loss of function of swi/snf chromatin remodeling genes leads to genome instability of human lung cancer. *Oncol Reports* 2015;**33**;283-291.
35. Wolff AC, Hammond ME, Hicks DG *et al.* Recommendations for human epidermal growth factor receptor 2 testing in breast cancer: American society of clinical oncology/college of american pathologists clinical practice guideline update. *J Clin Oncol* 2013;**31**;3997-4013.

FIGURE LEGENDS

Figure 1: Histological features, repertoire of copy number alterations, and dual-color *ERBB2* FISH analysis in an ovarian endometrioid carcinoma with mucinous differentiation and associated high-grade anaplastic carcinoma, squamous cell carcinoma and sarcoma-like components.

(A) Representative micrographs (H&E; original magnification - 20x) of low-grade endometrioid carcinoma with mucinous differentiation, high-grade anaplastic carcinoma, high-grade squamous cell carcinoma and reactive sarcoma-like components. **(B)** Copy number alterations detected in the histologically distinct components of the tumor. Chromosomes are represented on the y-axis, with gains (light blue), losses (salmon), amplifications (dark blue) and homozygous deletions (dark red) plotted according to their respective genomic locations. **(C)** FISH analysis for *ERBB2* in the histologically distinct components using dual-color probes for *ERBB2* (red) and reference chromosome 17 (green). Note that the endometrioid carcinoma component, albeit considered to be *ERBB2* amplified according to the ASCO/CAP guidelines,³⁵ displayed a heterogeneous distribution of *ERBB2* gene amplification (anatomically distinct amplified population, mean *ERBB2* absolute number 5.5, ratio *ERBB2*/CEN17 2.6; non-amplified population, mean *ERBB2* absolute number 1.6, ratio *ERBB2*/CEN17 1.6), whereas the anaplastic (mean *ERBB2* absolute number 5.7, ratio *ERBB2*/CEN17 1.5) and squamous cell carcinoma (mean *ERBB2* absolute number 4.6, ratio *ERBB2*/CEN17 1.8) components harbored *ERBB2*-amplified neoplastic cells (48% and 26% of cells with ≥ 6 *ERBB2* copies, respectively) intermingled with neoplastic cells lacking *ERBB2* gene amplification. The reactive sarcoma-like components displayed diploid *ERBB2* status (mean *ERBB2* absolute number 1.7, ratio *ERBB2*/CEN17 1.1). FISH, fluorescence *in situ* hybridization.

Figure 2: Repertoire of non-synonymous somatic mutations, mutational signatures and clonal decomposition of the ovarian endometrioid carcinoma with mucinous differentiation, anaplastic carcinoma and squamous cell carcinoma components.

(A) Heatmap depicting the cancer cell fraction of the somatic SNVs identified in each component. Each column represents one sample; mutations are reported in rows. The cancer cell fraction and clonality of the mutations were defined using ABSOLUTE.²¹ Note that no somatic mutations were detected in the sarcoma-like component. **(B)** The barplots illustrating the mutational signatures of all somatic SNVs of a given histologic component according to the 96 substitution classification defined by the substitution classes (i.e. C>A, C>G, C>T, T>A, T>C and T>G bins), and the 5' and 3' sequence context. The height of colored bars represents the normalized fraction of mutations attributed to each of the 96 subbins. The pie charts show the mutational signatures present in a given component, the sizes of the pie slices are proportional to the normalized fraction of the mutation types (i.e. C>A, C>G, C>T, T>A, T>C and T>G).⁹ **(C)** Representative micrographs of BRG1, p53 and PTEN expression in the endometrioid carcinoma, anaplastic carcinoma component and squamous cell carcinoma component (10x magnification). Loss of BRG1 protein expression is seen in the three components (lymphocytes and stromal cells serve as internal positive control); the p53 protein expression pattern differs between tumor components, consistent with their distinct private *TP53* mutations; PTEN expression is retained in the endometrioid carcinoma areas, while the anaplastic carcinoma and squamous cell carcinoma components display marked reduction of PTEN expression. **(D)** Phylogenetic tree depicting the clonal evolution of the different histologic components. The length of the branches is proportional to the number of mutations that distinguish a given clone from its ancestral clone, and selected somatic mutations that define a given clone are shown. AC, anaplastic carcinoma component; CCF, cancer cell fraction; OEC, ovarian endometrioid carcinoma; SCC, squamous cell carcinoma component.

SUPPLEMENTARY FIGURE LEGENDS

Supplementary Figure S1: Genome plots of the low-grade endometrioid carcinoma with mucinous differentiation, and the anaplastic carcinoma, squamous cell carcinoma and sarcoma-like components.

In the genome plots the Log₂ ratios, depicted on the y-axis, are plotted according to their genomic positions, shown in the x-axis. The chromosomes are delimited by alternating blue and gray bands.

Supplementary Figure S2: Repertoire of somatic mutations of the endometrioid carcinoma with mucinous differentiation, and the anaplastic carcinoma and squamous cell carcinoma components.

Heatmap depicting the SNVs indicated in each component. Each row represents one sample; mutations are reported in columns. Mutation types are color-coded according to the legend. Please note that the results of the sarcoma-like component are not included in this figure, given that no somatic mutations were detected. AC, anaplastic carcinoma component; OEC, endometrioid carcinoma; SCC, squamous cell carcinoma component; SNV, single nucleotide variant.

Supplementary Figure S3: Immunohistochemical analysis of DNA mismatch repair proteins.

Representative micrographs of immunohistochemical analysis of (A) MSH2, (B) MSH6, (C) MLH1, (D) PMS2 expression in the endometrioid carcinoma (10x magnification).

Supplementary Figure S4: Clonal relatedness analysis of the endometrioid carcinoma with mucinous differentiation, and the anaplastic carcinoma and squamous cell carcinoma components.

Clonality index of the different histologic components of the case, defined as the likelihood of the different histologic components sharing mutations not expected to have co-occurred by chance. The cut-off for defining two samples as being clonally related not by chance on the basis of the somatic mutations identified is highlighted by the red dashed line. This analysis revealed that the anaplastic carcinoma and the squamous cell carcinoma components were clonally related, and both were clonally related to the endometrioid carcinoma. AC, anaplastic carcinoma component; OEC, endometrioid carcinoma; SCC, squamous cell carcinoma component.

Figure 1

A



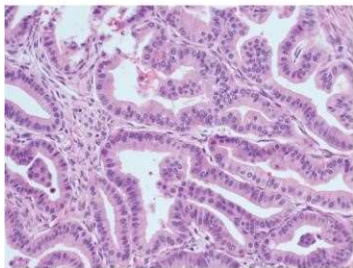

Endometrioid Carcinoma



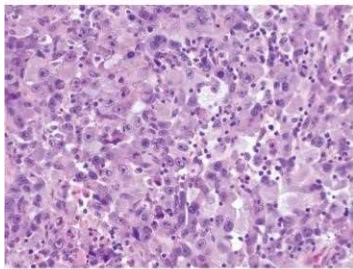

Anaplastic Carcinoma

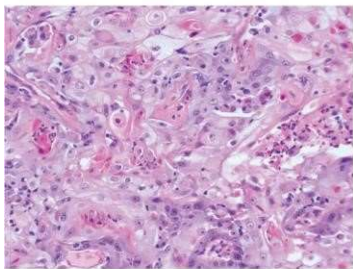

Squamous Cell Carcinoma

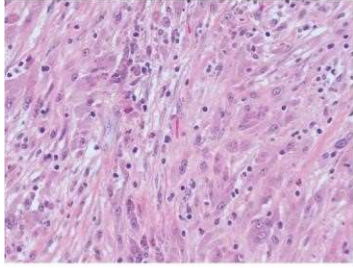

Sarcoma-like

B



C



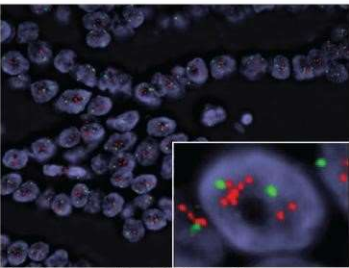

Endometrioid Carcinoma



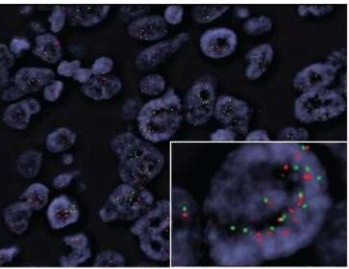

Anaplastic Carcinoma



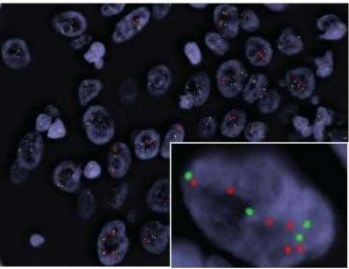

Squamous Cell Carcinoma



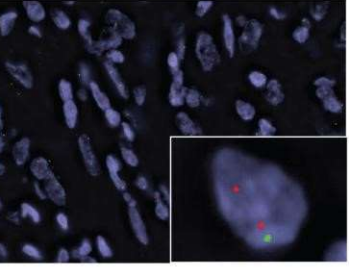

Sarcoma-like

Figure 2

