

AperTO - Archivio Istituzionale Open Access dell'Università di Torino

International histopathology consensus for unilateral primary aldosteronism

This is the author's manuscript

Original Citation:

Availability:

This version is available <http://hdl.handle.net/2318/1764567> since 2020-12-16T21:56:55Z

Published version:

DOI:10.1210/clinem/dgaa484

Terms of use:

Open Access

Anyone can freely access the full text of works made available as "Open Access". Works made available under a Creative Commons license can be used according to the terms and conditions of said license. Use of all other works requires consent of the right holder (author or publisher) if not exempted from copyright protection by the applicable law.

(Article begins on next page)

International histopathology consensus for unilateral primary aldosteronism

Tracy Ann Williams PhD^{1,2*}, Celso E. Gomez-Sanchez MD³, William E. Rainey PhD^{4,5}, Thomas J. Giordano MD PhD^{5,6}, Alfred K. Lam MD PhD⁷, Alison Marker MD⁸, Ozgur Mete MD^{9,10}, Yuto Yamazaki MD PhD¹¹, Maria Claudia Nogueira Zerbini MD PhD¹², Felix Beuschlein MD^{1,13}, Fumitoshi Satoh MD PhD¹⁴, Jacopo Burrello MD², Holger Schneider MD¹, Jacques W.M. Lenders MD, PhD^{15,16}, Paolo Mulatero MD², Isabella Castellano MD¹⁷, Thomas Knösel MD¹⁸, Mauro Papotti MD¹⁹, Wolfgang Saeger MD²⁰, Hironobu Sasano MD, PhD^{11*#}, Martin Reincke MD^{1#}

Disclosure summary: The authors have nothing to disclose

¹Medizinische Klinik und Poliklinik IV, Klinikum der Universität München, Ludwig-Maximilians-Universität München, Germany (TA Williams, F Beuschlein, H Schneider, M Reincke)

²Division of Internal Medicine and Hypertension, Department of Medical Sciences, University of Turin, Turin, Italy (TA Williams, J Burrello, P Mulatero)

³Endocrine Division, G.V. (Sonny) Montgomery VA Medical Center, and Department of Pharmacology and Toxicology and Medicine, University of Mississippi Medical Center, Jackson, MS, USA (CE Gomez-Sanchez)

⁴Department of Molecular and Integrative Physiology, University of Michigan, Ann Arbor (WE Rainey)

⁵Division of Metabolism, Endocrine, and Diabetes, Department of Internal Medicine, University of Michigan, Ann Arbor (WE Rainey and TJ Giordano)

⁶Department of Pathology and Rogel Cancer Center, University of Michigan, Ann Arbor (TJ Giordano)

⁷School of Medicine, Griffith University, Gold Coast, QLD, Australia (AK Lam)

⁸Department of Histopathology, Cambridge University NHS Foundation Trust, Cambridge, UK (A Marker)

⁹Department of Pathology, University Health Network, Toronto, ON, Canada (O Mete)

¹⁰Department of Laboratory Medicine and Pathobiology, University of Toronto, Toronto, ON, Canada (O Mete)

¹¹Department of Pathology, Tohoku University Graduate School of Medicine, Sendai, Japan (Y Yamazaki and H Sasano)

¹²Departamento de Patologia, Faculdade de Medicina da Universidade de Sao Paulo, Sao Paulo, Brazil (MCN Zerbini)

¹³Klinik für Endokrinologie, Diabetologie und Klinische Ernährung, Universitätsspital Zürich, Zürich, Switzerland (F Beuschlein)

¹⁴Division of Clinical Hypertension, Endocrinology and Metabolism, Tohoku University Graduate School of Medicine, Sendai, Japan (F Satoh)

¹⁵Department of Internal Medicine, Radboud University Medical Center, Nijmegen, The Netherlands (JWM Lenders)

¹⁶Department of Medicine III, University Hospital Carl Gustav Carus, Technical University Dresden, Dresden, Germany (JWM Lenders)

¹⁷Division of Pathology, Department of Medical Sciences, University of Turin, Turin, Italy (I Castellano)

¹⁸Institute of Pathology, Ludwig-Maximilians-Universität München, Germany (T Knösel)

¹⁹Department of Oncology, University of Turin, Turin, Italy (M Papotti)

²⁰Institute of Pathology, Universität Hamburg, Germany (W Saeger)

Equal contribution

***Co-corresponding authors:**

Tracy Ann Williams PhD, Medizinische Klinik und Poliklinik IV, Klinikum der Universität München, LMU München, Ziemssenstr. 1, D-80336 München, Germany. Tel: +49 89 4400 52941; Fax: +49 89 4400 54428; Email: Tracy.Williams@med.uni-muenchen.de

Hironobu Sasano MD, PhD, Department of Pathology, Tohoku University School of Medicine, 2-1 Seiryō-machi, Aoba-Ku, Sendai, Japan 980-8575. Tel : +81-22-717-7450; Fax: +81-22-273-5976; Email: hsasano@patholo2.med.tohoku.ac.jp

Manuscript length: 4,439 words (excluding references and figure legends), 2 tables and 3 figures.

Supplemental data with accession number cited in references section

Running title: Histopathology of unilateral primary aldosteronism

Abstract:

Objective: Develop a consensus for the nomenclature and definition of adrenal histopathologic features in unilateral primary aldosteronism (PA)

Context: Unilateral PA is the most common surgically-treated form of hypertension. Morphologic examination combined with CYP11B2 (aldosterone synthase) immunostaining reveals diverse histopathologic features of lesions in the resected adrenals.

Patients and Methods: Surgically removed adrenals (n= 37) from 90 patients operated from 2015 to 2018 in Munich, Germany, were selected to represent the broad histologic spectrum of unilateral PA. Five pathologists (Group 1 from Germany, Italy and Japan) evaluated the histopathology of haematoxylin-eosin and CYP11B2 immunostained sections and a consensus was established to define the identifiable features. The consensus was subsequently used by six additional pathologists (Group 2 from Australia, Brazil, Canada, Japan, UK, USA) for the assessment of all adrenals with disagreement for histopathologic diagnoses among group 1 pathologists.

Results: Consensus was achieved to define histopathologic features associated with PA. Use of CYP11B2 immunostaining resulted in a change of the original haematoxylin-eosin morphology-driven diagnosis in 5 (14%) of 37 cases. Using the consensus criteria, group 2 pathologists agreed for the evaluation of 11 of the 12 cases of disagreement among group 1 pathologists.

Conclusion: The HISTALDO (histopathology of primary aldosteronism) consensus is useful to standardize nomenclature and achieve consistency among pathologists for the histopathologic diagnosis of unilateral PA. CYP11B2 immunohistochemistry should be incorporated into the routine clinical diagnostic workup to localize the likely source of aldosterone production.

23 **Key words:** Primary aldosteronism, diagnostic histopathology, CYP11B2, adrenal gland,

24 immunohistochemistry

25

Introduction:

Primary aldosteronism (PA) is characterized by hypertension and aldosterone overproduction relative to a suppressed renin-angiotensin system. The main causes of PA are a unilateral aldosterone-producing adenoma (APA) or bilateral adrenal cortical hyperplasia. Other causes could include unilateral adrenal cortical hyperplasia and very rarely, an aldosterone-producing adrenocortical carcinoma (1). Unilateral forms of PA are mainly treated by laparoscopic adrenalectomy of the overactive gland in contrast to pharmacotherapy with mineralocorticoid receptor antagonists for bilateral forms (2).

Aldosterone is produced in the zona glomerulosa (ZG) of the adrenal cortex by common enzymes of all three adrenocortical layers and a specific enzyme of the ZG called aldosterone synthase (CYP11B2, cytochrome P450 family 11, subfamily B, member 2). CYP11B2 displays a high level (93%) of amino acid sequence similarity to 11 β -hydroxylase (CYP11B1, cytochrome P450 family 11, subfamily B, member 1) which produces cortisol from 11-deoxycortisol located only in the zona fasciculata (3). Haematoxylin-eosin (HE) staining differentiates the relatively small and compact appearance of ZG cells from the larger, lipid-rich and clear cell features of the zona fasciculata (4). Adrenocortical tumours of patients with PA are composed of clear (lipid rich) or compact (eosinophilic) cells or a mixture of both (4-6). The variation in cytomorphology is associated with somatic aldosterone-driver mutations which are prevalent in these tumours (7-9).

The generation and availability of specific monoclonal antibodies to CYP11B2 and CYP11B1 represented a major advance in understanding the pathophysiology of PA (10). Visualization of the localization of CYP11B2 in resected adrenals identifies the potential source of aldosterone excess. CYP11B2 immunohistochemistry (IHC) is widely used in scientific studies to examine the functional morphology of normal and pathological adrenals (11-14) and occasionally in surgical pathology for

49 interpretation of the adrenal histology of the resected gland (15). These studies demonstrated the
50 highly variable histopathologic features of surgically resected adrenals from patients with
51 unilateral PA. The classical solitary APA (with homogeneous or heterogeneous CYP11B2
52 immunoreactivity) is often associated with a hyperplastic ZG negative for CYP11B2-
53 immunoreactivity in the same adrenal. Because an atrophic ZG would be expected in the context
54 of a suppressed renin-angiotensin system, this is referred to as paradoxical hyperplasia (16). Other
55 features have been described including multiple macro or micronodules with CYP11B2 positive
56 immunostaining or diffuse hyperplasia (17). Much focus has centered on relatively small
57 micronodules of cells beneath the adrenal capsule with marked CYP11B2 immunoreactivity,
58 usually referred to as aldosterone-producing cell clusters but also as micronodular hyperplasia,
59 foci, or cell nests. These features are present in normal adrenals as well as in the same adrenal as
60 an APA or in adrenals without an adenoma from patients operated for both unilateral and bilateral
61 PA (8, 13, 14, 18-21).

62 The objectives of this study were to establish consensus among pathologists toward the
63 standardization of nomenclature and definition of adrenal histopathologic features detected in
64 specimens from unilateral PA. We hypothesized that using a uniform terminology and defined
65 criteria should improve consistency and reproducibility of the histopathologic diagnosis of
66 unilateral PA and help classify the likely pathophysiologic source of aldosterone excess.

Methods:

The study comprised 3 phases: (I) assessment of the utility of CYP11B2 IHC by a first group of pathologists (from Germany, Italy, and Japan); (II) identification of histopathologic features requiring uniform nomenclature and definition, and consensus criteria building for recommendations; (III) validation of recommendations by histologic consensus-based evaluation of a subset of adrenals by a second group of pathologists with a diverse geographical distribution (Australia, Brazil, Canada, Japan, UK, and USA) (**Figure 1**).

Patient samples

The study included 37 patients diagnosed with unilateral PA and treated at Klinikum der Universität München, LMU München, Germany in accordance with the Endocrine Society Guideline (2). Unilateral forms of PA were identified by adrenal venous sampling and treated by total laparoscopic adrenalectomy according to criteria used in the Munich centre (22).

Catheterization of the right adrenal vein was unsuccessful in 3 cases. These 3 patients all presented with a florid phenotype including hypokalaemia. Two cases displayed a contralateral ratio less than 0.8 (where contralateral ratio is defined as the aldosterone/cortisol concentration ratio of the non-dominant adrenal vein divided by the aldosterone/cortisol concentration ratio of a peripheral vein) which may indicate that the source of aldosterone production was the adrenal contralateral to the cannulated gland. In one case, this was also consistent with computer tomography findings of an adrenocortical nodule in the left gland and a normal right gland. The third patient was 42 years-old, with hypertension since age 23 and had a unilateral left nodule at computed tomography imaging. In all 3 cases, the post-surgical evaluation demonstrated a complete biochemical remission indicating that the localisation of unilateral disease was correct.

The 37 adrenal specimens were selected from 90 consecutively adrenalectomized patients for unilateral PA over a four-year period from 2015 to 2018. Surgical handling and processing of the resected adrenals was according to standard pathology procedures (23). Whole adrenals were removed by laparoscopic adrenalectomy. All resected adrenals were prospectively sectioned and stained for HE and CYP11B2 IHC for multiple blocks from the same adrenal according to routine practice in the Munich centre. Sample inclusion criteria was based on HE staining and CYP11B2 IHC of the paraffin-embedded adrenals to encompass the entire adrenal pathology spectrum in this cohort over the four-year period and was enriched for unusual cases which pathologists may encounter in this disease (assessed by T Knösel, CE Gomez-Sanchez, and TA Williams).

Written informed consent for the scientific study of adrenal specimens (including genotype analysis and histopathology) and use of patient data was approved by the local ethics committee.

Evaluation of the utility of CYP11B2 immunohistochemistry

Whole slide images were created by scanning the complete histologic slide to produce high-resolution digital files of the HE and CYP11B2 immunostained sections. Images were navigated using Aperio ImageScope software. The utility of CYP11B2 IHC was evaluated by comparing two rounds of adrenal assessment: with HE staining alone (phase I, round A) and with the additional examination of CYP11B2 IHC (phase I, round B) (**Figure 1**). The pathologists were blinded to the CYP11B2 IHC during the first-round evaluation of HE slides.

In round A, whole slide images stained with HE were independently evaluated by five pathologists (Group 1 pathologists: H. Sasano [Sendai, Japan], W. Saeger [Hamburg, Germany], M. Papotti and I. Castellano [Torino, Italy], and T. Knösel [Munich, Germany]) and examined for histopathologic findings of “classical” (solitary well circumscribed APA) or “non-classical” (absence of an APA) unilateral PA. Evaluations were returned to the core group (CE Gomez-Sanchez, WE Rainey, M

112 Reincke, TA Williams) before round B in which the same 37 adrenals were examined by group 1
113 pathologists based on both HE staining and CYP11B2 IHC.

114 Histopathologic features of these adrenal specimens were identified for the development of
115 consensus recommendations from the histopathologic assessments of group 1 pathologists by the
116 core group. The histologic findings referred to as classical or non-classical unilateral PA based on
117 HE alone or with HE and CYP11B2 immunostaining were then compared to assess the utility of
118 CYP11B2 IHC.

119 **Assessment of agreement level between group 1 pathologists**

120 Agreement between pathologists for the assessment of each adrenal was defined when four or
121 more group 1 pathologists (n=6) reached the same histopathologic diagnosis of classical unilateral
122 PA or non-classical. Cases with disagreement were used for the validation phase by group 2
123 pathologists.

124 **Consensus building for nomenclature and definition of features**

125 To achieve definitions for specific histopathologic features in the adrenals with PA, group 1
126 pathologists responded to an open questionnaire requesting criteria for the differentiation
127 between CYP11B2 positive lesions identified from their assessments. Putative definitions were
128 derived from responses and feedback from expert clinicians in PA and adrenal experts was
129 requested (CE Gomez-Sanchez, JWM Lenders, P Mulatero, WE Rainey). A dichotomous
130 questionnaire to assess agreement or disagreement with the proposed criteria was sent to group
131 1 pathologists with comments from clinicians and adrenal experts.

132 A subsequent face-to-face meeting for the discussion of all nomenclature and histopathologic
133 criteria of features was held in Munich, Germany (Medizinische Klinik und Poliklinik IV, Klinikum

der Universität München, LMU München) on 13th October 2019. The core group (CE Gomez-Sanchez, WE Rainey, M Reincke, TA Williams), group 1 pathologists (I Castellano, T Knösel, M Papotti, W Saeger, H Sasano), clinical advisors (JWM Lenders, P Mulatero) were all in attendance.

Validation of consensus

The consensus criteria were subsequently validated by a group of six additional pathologists (group 2 pathologists) selected to cover a wide geographical distribution over five continents (TJ Giordano [Ann Arbor, USA], AK Lam [Gold Coast, Australia], A Marker [Cambridge, UK], O Mete [Toronto, Canada], Y. Yamazaki [Sendai, Japan], MC Nogueira Zerbini [Sao Paolo, Brazil]). Group 2 pathologists were asked to evaluate whole slide images of matched HE and CYP11B2 immunostained slides from 18 of the original set of 37 adrenals evaluated by group 1 pathologists. The 18 adrenals comprised all 12 adrenals for which group 1 pathologists showed disagreement and 6 adrenals for which the Group 1 pathologists had reached agreement (3 cases of agreement for histopathologic findings of “classical” unilateral PA; 3 cases of agreement for “non-classical” unilateral PA).

The pathologists involved in this study had a special interest in adrenal pathology, but for some of them, the adrenal was not their primary research interest. All pathologists were blinded to the others’ diagnoses.

Statistical analyses

Unadjusted analyses were performed using IBM SPSS Statistics version 22.0. Quantitative normally distributed variables are shown as means with SDs; quantitative non-normally distributed variables are given as medians and IQRs. Categorical variables are shown as absolute numbers and percentages. A student t-test was used to compare quantitative normally distributed variables. A Mann-Whitney U test was applied for the analysis of group differences of quantitative non-

normally distributed variables and a Chi-square or Fisher's exact tests for categorical variables. The absolute number and proportion of patients in each post-surgical outcome category (complete, partial and absent clinical and biochemical success at 6-12 months after surgery) were assessed by the PASO criteria (24). Patients classified with absent biochemical success after surgery all failed to suppress aldosterone production below 277 pmol/L (10 ng/dL) with a post-surgical saline infusion confirmatory test (2).

Results:

Supplemental tables and figures can be downloaded directly at:
<https://github.com/MedIVLMUMunich/HISTALDOconsensus> (25).

Phase I - Assessment of adrenalectomy specimens and identification of histopathologic features requiring uniform nomenclature and definition

With HE-based assessment alone (Phase I, Round A), group 1 pathologists agreed with the histopathologic diagnosis in 21 (56.8%) of 37 cases, but, disagreed in the remaining 16 (43.2%) cases. The 21 cases consisted of 18 diagnoses of classical histopathologic findings of unilateral PA, and the three remaining cases were non-classical histopathologic findings. With the additional examination of CYP11B2 IHC (Phase I, Round B), disagreement between group 1 pathologists was reduced from 16 (43.2%) to 12 (32.4%) of 37 cases. The 25 cases with mutual agreement (67.6%) comprised 16 adrenals with histopathologic findings of classical unilateral disease, and nine non-classical cases (**Figure 2**).

Comparison of adrenal scoring based on HE staining alone (round A) with assessment including CYP11B2 IHC (round B, group 1 pathologists) demonstrated that the visualization of CYP11B2

(aldosterone synthase) resulted in three or more of the five pathologists changing their original histopathologic diagnosis for five cases (14%). These cases comprised adrenals #10, #11, #14, #19 and #20 (25, **Figures S1 and S2**).

Histopathologic features derived from the evaluations included the following terminologies: (i) APA, (ii) non-functioning adenoma, (iii) CYP11B2 positive nodule, (iv) aldosterone-producing cell clusters, (v) CYP11B2 positive micronodule, (vi) micronodular hyperplasia and (vii) diffuse hyperplasia.

Phase II - consensus building for recommendations

After two rounds of questionnaires and the face-to-face meeting, unanimous consensus was reached for recommendations for nomenclature and for the distinction of specific lesions (**Table 1**). This resulted in the criteria below for the histopathology of unilateral PA.

Aldosterone-producing adenoma:

An APA is a solitary neoplasm of at least 10 mm diameter composed of clear cells, compact eosinophilic cells, or a mixture of both (26). An APA and a nonfunctioning adenoma are morphologically similar and cannot be differentiated by HE staining alone. Differentiation is based on clinical information including functional assessment of aldosterone overproduction by adrenal venous sampling and histologic findings of CYP11B2 positive immunostaining in tumour cells using a validated CYP11B2 antibody (10) (**Figure 3**). Terminology such as “glomerulosa-like” and “fasciculata-like” should not be used for the description of small compact or lipid-rich cells of an APA in favour of the correct pathologic description of compact eosinophilic or clear cells in surgical pathology reports. Macroscopic criteria relating to the colour of the cut surface of the adrenal specimen and microscopic criteria related to the presence of spironolactone bodies in tumour cells are unreliable and should not be considered in the diagnosis of APA.

201 **Aldosterone-producing nodule:**

202 An aldosterone-producing nodule is a CYP11B2 positive lesion of less than 10 mm diameter
203 composed of clear cells, compact eosinophilic cells, or a mixture of both. An aldosterone-
204 producing nodule and an APA display similar morphology but HE staining can help distinguish the
205 smaller size of a nodule from an adenoma if the lesion has been sectioned appropriately at its
206 greatest diameter. Aldosterone-producing nodules often show polarity of CYP11B2
207 immunostaining with decreasing intensity of immunoreactivity from the outer to the inner part of
208 the lesion (**Figure 3**). This contrasts with the CYP11B2 immunoreactivity in most APAs in which a
209 gradient of CYP11B2-positive staining is absent and replaced by either a homogeneous or a
210 diffusely heterogeneous pattern of CYP11B2 immunoreactivity throughout the lesion.

211 **Aldosterone-producing micronodule:**

212 An aldosterone-producing micronodule is a CYP11B2 positive lesion measuring less than 10 mm (in
213 the greatest dimension), located in the outer margin of the subcapsular ZG (**Figure 3**). An
214 aldosterone-producing micronodule cannot be distinguished by HE from the surrounding ZG. In
215 contrast, an aldosterone-producing nodule is morphologically visible with HE staining and can be
216 located elsewhere within the adrenal cortex. Therefore, both CYP11B2 IHC and HE staining are
217 needed to distinguish these two lesions. Aldosterone-producing micronodules also often show
218 polarity of CYP11B2 immunostaining with decreasing intensity of immunoreactivity from the outer
219 to the inner part of the lesion. There is no evidence that an aldosterone-producing micronodule
220 can be distinguished from the feature described in the scientific literature as an aldosterone-
221 producing cell cluster. The term “cell cluster” is an unclear term which does not describe the
222 histology and therefore, “aldosterone-producing cell cluster” should be replaced by the
223 recommended term of “aldosterone-producing micronodule”.

Multiple aldosterone-producing nodules or micronodules:

Multiple aldosterone-producing nodules or micronodules are characterized by the separation of aldosterone-producing nodules or micronodules by histologically normal non-hyperplastic ZG (**Figure 3**). The terminology “nodular hyperplasia” or “micronodular hyperplasia” should be replaced by the recommended terms of “multiple aldosterone-producing nodules” or “multiple aldosterone-producing micronodules” which describe the histologic features of these lesions more precisely. When aldosterone-producing nodules and aldosterone-producing micronodules are found concurrently, the histologic findings should be described as multiple aldosterone-producing nodules and micronodules.

Aldosterone-producing diffuse hyperplasia:

Aldosterone-producing diffuse hyperplasia is distinguished from multiple aldosterone-producing micronodules by both cytomorphology and CYP11B2 IHC. Aldosterone-producing diffuse hyperplasia is the occurrence of a broad and uninterrupted strip of hyperplastic ZG cells with CYP11B2 positive immunostaining in more than 50% of cells (**Figure 3**). The term aldosterone-producing diffuse hyperplasia is applied irrespective of the presence of aldosterone-producing nodules in the same adrenal gland.

Importance of tissue handling and sectioning:

During the face-to-face meeting, tissue handling, and sectioning of surgically removed adrenal specimens were also discussed.

Pre-analytical conditions affect the results of CYP11B2 IHC and recommendations for tissue preparation and fixation are the same as described in detail elsewhere (23). Pathology reporting should follow standard procedures. Histologic diagnosis is more challenging by adrenal resection in multiple pieces. Surgical removal of the entire adrenal specimen in a single piece including the

tumour nodule with the attached adrenal cortex with minimal damage is recommended for improved morphologic assessment. Equatorial and vertical sectioning of adrenal tissue is recommended because tangential sections may distort the architecture of lesions. Sectioning should be performed at the greatest lesion diameter to avoid misclassification of an adenoma (at least 10 mm diameter) as a nodule (less than 10 mm diameter).

The whole surgically resected specimen should be submitted for histopathologic examination to allow the management of conventional cases with different protocols *versus* complex cases. Thus, solitary APAs with classical pathological features can be processed with a limited number of sections because there is a low risk of missing relevant histological data in the deeper levels of the paraffin block. Conversely, for more complex specimens, especially those with apparently negative CYP11B2 immunostaining, analyzing the entire specimen on multiple sectioning maximizes the possibility of visualizing the culprit lesion with CYP11B2 IHC.

Phase III – validation of consensus

The consensus criteria and recommendations (**Panel 1**) were provided to group 2 pathologists for the evaluation of whole slide images generated from HE stained and CYP11B2 immunostaining of all 12 adrenals with disagreement for histopathologic assessment between group 1 pathologists as well as six additional adrenals with agreement (**Figure 2**). Agreement between pathologists was maintained for these six cases by the group 2 pathologists. In the assessment of the 12 adrenals with disagreement between group 1 pathologists, using the consensus criteria, at least five of the six group 2 pathologists agreed for the histopathologic diagnosis of nine adrenals and four pathologists agreed for the assessment of two of the remaining three adrenals. Disagreement was maintained for the classification of adrenal #18 as classical *versus* non-classical unilateral PA (25, **Figure S3**). The individual pathologists' assessments are shown in **Table S2** (25). This adrenal was

resected from a patient with complete biochemical success and partial clinical success after surgery.

Pathology findings of resected adrenals

Among 24 adrenals categorized as classical histopathology of unilateral PA, 21 had an APA and the remaining three had an aldosterone-producing cortical nodule (25, **Figure S1**). The non-tumorous adrenal cortex adjacent to the APA frequently displayed paradoxical ZG hyperplasia with negative CYP11B2 immunostaining, aldosterone-producing micronodules or nodules or aldosterone-producing diffuse hyperplasia (25, **Figure S1**).

Among 12 adrenals with features of non-classical unilateral PA, three had aldosterone-producing diffuse hyperplasia (adrenals #4, #9, and #29), two showed a nonfunctioning cortical adenoma with aldosterone-producing diffuse hyperplasia in the adjacent cortex (#8, and #19), and the remaining seven cases had multiple aldosterone-producing nodules (#5, #6, #21, and #31), aldosterone-producing micronodules (#30) or a mixed phenotype of aldosterone-producing nodules and aldosterone-producing micronodules (#7 and #33) (25, **Table S1, Figure S2**).

Clinical parameters stratified by histopathologic diagnosis

Unadjusted clinical data at baseline and follow-up are shown for all patients with inter-pathologist agreement with respect to histopathologic findings (**Table 2**). The histopathologic diagnosis of classical unilateral PA was identified in 24 of the 36 cases and a non-classical histopathology was assigned to 12 cases (**Figure 2**). There was no agreement among pathologists for the histopathology of the remaining case (25, **Figure S3**). Therefore, from pathology assessments, this adrenal could not be categorized as either classical or non-classical unilateral PA and was excluded from the descriptive statistical analysis (**Table 2**).

Patients with histopathologic findings of non-classical unilateral PA displayed a longer known duration of hypertension compared with the classical group (114 months [48 to 176] *versus* 11 months [3 to 100], $p=0.010$) and a smaller nodule size at pathology (6 mm [3 to 10] *versus* 12 mm [8 to 20], $p=0.019$). The lateralization index (a ratio indicating the level of asymmetry of aldosterone production from the adrenal glands) was also lower in the non-classical compared with the classical group (5.8 [4.4 to 11.5] *versus* 13.9 [6.7 to 36.2], $p=0.048$). The serum potassium ion concentration at baseline was relatively higher in the non-classical compared with the classical group ($3.4 \text{ mmol/L} \pm 0.62$ *versus* 3.0 ± 0.43), but lower at 6-12 months after surgery ($3.9 \text{ mmol/L} \pm 0.42$ *versus* $4.4 \text{ mmol/L} \pm 0.41$, $p=0.006$). During the post-surgical follow-up, the non-classical group also displayed a higher aldosterone-to-renin ratio (used as a screening test for PA) than the classical group (48 [28 to 115] *versus* 21 [6 to 32], $p=0.006$).

Post-surgical follow-up data was available for 34 of the 36 patients with agreement among pathologists for the histopathologic assessment. The two patients with missing follow-up data were included because the adrenals were considered of interest for histopathologic findings of a principal CYP11B2 positive lesion with additional CYP11B2 positive lesions of different forms and dimensions in the adjacent cortex.

The assessment of post-surgical outcomes using the PASO criteria (24) demonstrated no significant differences in clinical outcomes between the two groups ($p=0.286$) but biochemical outcomes were different ($p=0.009$ for group difference). Complete biochemical success (biochemical remission) was achieved in 81.9% (18 of 22) of patients with classical histopathologic findings of unilateral PA compared with 33.3% (4 of 12) of patients in the non-classical group ($p=0.008$) (**Table 2**). A higher proportion of patients with a non-classical histopathology of unilateral PA displayed absent biochemical success after surgery (41.7%, 5 of 12 patients) than patients in the classical group (4.5%, 1 of 22 patients, $p=0.014$) (**Table 2**).

Discussion:

This study developed consensus recommendations for the nomenclature and definitions of the histopathologic features associated with unilateral PA. The consensus was built and validated with the participation of an international group of expert pathologists from five continents (Asia, Australia, Europe, North America, and South America) and contributed to an improved consistency among pathologists for the histopathologic diagnosis of this disease.

The pathologic examination of the adrenalectomy specimens from patients with unilateral PA identifies the morphologic changes associated with the disorder. IHC for CYP11B2 (aldosterone synthase), which catalyzes the terminal, and rate limiting steps of aldosterone biosynthesis, is not widely used in clinical pathology but helps visualize the most likely site of aldosterone production (10, 11, 27). For instance, in an early study in which a patient's adrenal was subjected to CYP11B2 IHC staining, aldosterone-producing micronodules were the presumed source of aldosterone overproduction rather than the primary cortical macronodule which was negative for CYP11B2 (16). This finding is clinically relevant because an adrenal-sparing surgical approach, guided by computed tomography imaging data rather than total adrenalectomy, may not necessarily remove the culprit lesion.

Studies with CYP11B2 immunostaining on normal and pathological adrenal glands have also demonstrated the frequent presence of aldosterone-producing micronodules (18, 19). These micronodules are widely referred to as aldosterone-producing cell clusters but the term "cell cluster" is ambiguous and not used in pathology and therefore should be replaced with aldosterone-producing micronodule. Aldosterone-producing micronodules have also been reported in adrenals without an APA from patients with preoperative unilateral PA (13), in a small series of adrenals from patients with presurgical bilateral PA (21) and in normal adrenals from

kidney donors (20). The aldosterone-producing micronodules in the adrenals from these different groups of patients and individuals appear to differ by the prevalence of mutations in the genes implicated in constitutive aldosterone production (primarily in *CACNA1D* encoding the calcium channel Cav1.3), by their size or relative number of aldosterone-producing micronodules per adrenal (20, 21). In addition, a subset of APMs display convergent *in situ* metabolic profiles to APAs (28) and may represent the progression of APMs to APAs (29).

The current study showed that the evaluation of CYP11B2 immunostaining in addition to routine morphologic assessment based on HE staining resulted in a change of the original histopathologic interpretation in 14% of patients. In addition, this approach also highlighted several cases of a nonfunctional adrenocortical adenoma in association with an aldosterone-producing nodule, multiple aldosterone-producing micronodules or aldosterone-producing diffuse hyperplasia. These findings above underscore the utility of CYP11B2 IHC in the diagnostic workup of unilateral PA.

This series also demonstrated an association of histopathology with post-surgical biochemical outcomes. Around 40% of cases with non-classical histopathologic findings of unilateral PA (absence of an APA) were associated with post-surgical absent biochemical success (indicating persistent aldosteronism) compared with under 5% with a classical histopathology of a solitary APA. Because biochemical outcomes indicate if the presurgical diagnosis of unilateral disease was accurate, histopathology may compliment biochemical follow-up to provide reassurance that the clinical diagnosis was correct or highlight patients requiring close post-surgical follow-up (14, 30).

This is also clinically relevant because PA is associated with a high incidence of cardiovascular, metabolic and renal complications (31) and incomplete treatment is associated with an increased rate of adverse events (32).

For the first time since the historical description of adrenocortical pathology in 1985 by Neville and O'Hare (4), this study provides consensus recommendations to define the various pathologic findings in adrenals from patients with unilateral PA which include immunohistochemical evaluation with a CYP11B2 monoclonal antibody available since 2014 (10).

The strengths of our study include the participation of 11 pathologists from five continents to evaluate the adrenals using stringent criteria to assess agreement for histopathologic diagnoses. In addition, a sample set of adrenal specimens was assessed covering the broad spectrum of adrenal histopathology with a wide variety of features. A further strength is the independent assessment of morphology from CYP11B2 immunostaining which allowed us to assess the utility of functional immunostaining.

The main limitation of the study in the clinical setting is the inability to provide consensus criteria for the histopathology of adrenals from patients operated for bilateral PA because these patients are rarely operated and tissue samples are usually unavailable.

In conclusion, the HISTALDO consensus provides recommendations and criteria for the histopathologic diagnosis of unilateral PA. We identified the main histologic features associated with this disease and demonstrated that using a standardized set of criteria improves diagnostic agreement between pathologists. Our findings demonstrate the relevance of histopathology with morphologic and IHC evaluation in the clinical management of unilateral PA. Histopathologic examination of adrenalectomy specimens with CYP11B2 IHC is therefore recommended for all patients operated for unilateral PA.

Acknowledgements:

The technical assistance of Isabella-Sabrina Kinker and the support of the clinical primary aldosteronism team in Munich are gratefully acknowledged.

Glossary:

APA	aldosterone-producing adenoma
APACC	aldosterone-producing adrenocortical carcinoma
APDH	aldosterone-producing diffuse hyperplasia
APM	aldosterone-producing micronodule
APN	aldosterone-producing nodule
ARR	aldosterone-to-renin ratio
BMI	body mass index
BP	blood pressure
DDD	defined daily dose
DRC	direct renin concentration
HE	haematoxylin-eosin
IHC	immunohistochemistry
HTN	hypertension
MAPM	multiple aldosterone-producing micronodules
MAPN	multiple aldosterone-producing nodules
PA	primary aldosteronism
ZG	zona glomerulosa

Financial Support:

This work was supported by the European Research Council (ERC) under the European Union's Horizon 2020 research and innovation programme (grant agreement No [694913] to M Reincke) and by the Deutsche Forschungsgemeinschaft (DFG, German Research Foundation) project number: 314061271-TRR 205 to F Beuschlein, JWM Lenders, M Reincke and TA Williams and the Clinician Scientist Program In Vascular Medicine (PRIME) project number MA 2186/14-1 to H Schneider. This work was also supported by the Else Kröner-Fresenius Stiftung in support of the German Conn Registry-Else-Kröner Hyperaldosteronism Registry (2015_A171, and 2019_A104 to M Reincke) and by the Clinical Research Priority Program of the University of Zurich for the CRPP Hypertension Research Network (HYRENE) to F Beuschlein. CE Gomez-Sanchez is supported by

National Heart, Lung and Blood Institute grant R01 HL144847, and the National Institute of General Medical Sciences grant U54 GM115428 and WE Rainey is supported by National Institute of Diabetes and Digestive and Kidney Diseases grant R01 DK106618. F Satoh is supported by JSPS KAKENHI (Japan Society for the Promotion of Science, Grants-in-Aid for Scientific Research) grant number JP18K08500 and Health Labour Sciences Research grant number H29-Nanji-Ippan-046.

References:

- (1) Mulatero P, Monticone S, Rainey WE, Veglio F, Williams TA. Role of KCNJ5 in familial and sporadic primary aldosteronism. *Nat Rev Endocrinol*. 2013; **9**: 104-112.
- (2) Funder JW, Carey RM, Mantero F, Murad MH, Reincke M, Shibata H, Stowasser M, Young WF Jr. The management of primary aldosteronism: case detection, diagnosis, and treatment: an Endocrine Society clinical practice guideline. *J Clin Endocrinol Metab*. 2016; **101**: 1889-1916.
- (3) Stowasser M, Gordon RD. Primary aldosteronism: changing definitions and new concepts of physiology and pathophysiology both inside and outside the kidney. *Physiol Rev*. 2016; **96**: 1327-1384.
- (4) Neville AM, O'Hare MJ. Histopathology of the human adrenal cortex. *Clin Endocrinol Metab*. 1985; **14**: 791-820.
- (5) Gordon RD, Klemm SA, Tunny TJ, Stowasser M. Primary aldosteronism: hypertension with a genetic basis. *Lancet*. 1992; **340**: 159-161.
- (6) Gordon RD, Stowasser M, Klemm SA, Tunny TJ. Primary aldosteronism-some genetic, morphological, and biochemical aspects of subtypes. *Steroids*. 1995; **60**: 35-41.
- (7) Azizan EA, Lam BY, Newhouse SJ, Zhou J, Kuc RE, Clarke J, Happerfield L, Marker A, Hoffman GJ, Brown MJ. Microarray, qPCR, and KCNJ5 sequencing of aldosterone-producing adenomas reveal

differences in genotype and phenotype between zona glomerulosa- and zona fasciculata-like tumors. *J Clin Endocrinol Metab.* 2012; **97**: E819-E829.

(8) Monticone S, Castellano I, Versace K, Lucatello B, Veglio F, Gomez-Sanchez CE, Williams TA, Mulatero P. Immunohistochemical, genetic and clinical characterization of sporadic aldosterone-producing adenomas. *Mol Cell Endocrinol.* 2015; **411**: 146-154.

(9) Ono Y, Yamazaki Y, Omata K, Else T, Tomlins SA, Rhayem Y, Williams TA, Reincke M, Carling T, Monticone S, Mulatero P, Beuschlein F, Ito S, Satoh F, Rainey WE, Sasano H. Histological characterization of aldosterone-producing adrenocortical adenomas with different somatic mutations. *J Clin Endocrinol Metab.* 2020;105(3). pii: dgz235.

(10) Gomez-Sanchez CE, Qi X, Velarde-Miranda C, Plonczynski MW, Parker CR, Rainey W, Satoh F, Maekawa T, Nakamura Y, Sasano H, Gomez-Sanchez EP. Development of monoclonal antibodies against human CYP11B1 and CYP11B2. *Mol Cell Endocrinol.* 2014; **383**: 111-117.

(11) Nakamura Y, Maekawa T, Felizola SJ, Satoh F, Qi X, Velarde-Miranda C, Plonczynski MW, Ise K, Kikuchi K, Rainey WE, Gomez-Sanchez EP, Gomez-Sanchez CE, Sasano H. Adrenal CYP11B1/2 expression in primary aldosteronism: immunohistochemical analysis using novel monoclonal antibodies. *Mol Cell Endocrinol.* 2014; **392**: 73-79.

(12) Fernandes-Rosa FL, Giscos-Douriez I, Amar L, Gomez-Sanchez CE, Meatchi T, Boulkroun S, Zennaro MC. Different somatic mutations in multinodular adrenals with aldosterone-producing adenoma. *Hypertension.* 2015; **66**: 1014-1022.

(13) Yamazaki Y, Nakamura Y, Omata K, Ise K, Tezuka Y, Ono Y, Morimoto R, Nozawa Y, Gomez-Sanchez CE, Tomlins SA, Rainey WE, Ito S, Satoh F, Sasano H. Histopathological classification of cross-sectional image-negative hyperaldosteronism. *J Clin Endocrinol Metab.* 2017; **102**: 1182-1192.

- (14) Meyer LS, Wang X, Sušnik E, Burrello J, Burrello A, Castellano I, Eisenhofer G, Fallo F, Kline GA, Knösel T, Kocjan T, Lenders JWM, Mulatero P, Naruse M, Nishikawa T, Peitzsch M, Rump LC, Beuschlein F, Hahner S, Gomez-Sanchez CE, Reincke M, Williams TA. Immunohistopathology and steroid profiles associated with biochemical outcomes after adrenalectomy for unilateral primary aldosteronism. *Hypertension*. 2018; **72**: 650-657.
- (15) Volpe C, Höög A, Ogishima T, Mukai K, Lu M, Thorén M, Hamberger B. Immunohistochemistry improves histopathologic diagnosis in primary aldosteronism. *J Clin Pathol*. 2013; **66**: 351-354.
- (16) Ito A, Yamazaki Y, Sasano H, Matsubara D, Fukushima N, Tamba M, Tabata K, Ashizawa K, Takei A, Koizumi M, Sakuma Y, Sata N, Oshiro H. A case of primary aldosteronism caused by unilateral multiple adrenocortical micronodules presenting as muscle cramps at rest: The importance of functional histopathology for identifying a culprit lesion. *Pathol Int*. 2017; **67**: 214-221.
- (17) Gomez-Sanchez CE, Kuppusamy M, Reincke M, Williams TA. Disordered CYP11B2 expression in primary aldosteronism. *Horm Metab Res*. 2017; **49**: 957-962.
- (18) Nishimoto K, Nakagawa K, Li D, Kosaka T, Oya M, Mikami S, Shibata H, Itoh H, Mitani F, Yamazaki T, Ogishima T, Suematsu M, Mukai K. Adrenocortical zonation in humans under normal and pathological conditions. *J Clin Endocrinol Metab*. 2010; **95**: 2296-2305.
- (19) Boulkroun S, Samson-Couterie B, Dzib JF, Lefebvre H, Louiset E, Amar L, Plouin PF, Lalli E, Jeunemaitre X, Benecke A, Meatchi T, Zennaro MC. Adrenal cortex remodeling and functional zona glomerulosa hyperplasia in primary aldosteronism. *Hypertension*. 2010; **56**: 885-892.
- (20) Nishimoto K, Tomlins SA, Kuick R, Cani AK, Giordano TJ, Hovelson DH, Liu CJ, Sanjanwala AR, Edwards MA, Gomez-Sanchez CE, Nanba K, Rainey WE. Aldosterone-stimulating somatic gene mutations are common in normal adrenal glands. *Proc Natl Acad Sci U S A*. 2015; **112**: E4591-E4599.

- (21) Omata K, Satoh F, Morimoto R, Ito S, Yamazaki Y, Nakamura Y, Anand SK, Guo Z, Stowasser M, Sasano H, Tomlins SA, Rainey WE. Cellular and genetic causes of idiopathic hyperaldosteronism. *Hypertension*. 2018; **72**: 874-880.
- (22) Williams TA, Reincke M. MANAGEMENT OF ENDOCRINE DISEASE: Diagnosis and management of primary aldosteronism: the Endocrine Society guideline 2016 revisited. *Eur J Endocrinol*. 2018; **179**: R19-R29.
- (23) Lam A, Chong G, Dahlstrom J, McNicol AM, Gill A, Sullivan L. Adrenal gland tumours structured protocol, 1st edition, 2013 Published on web by Royal College of Pathologists of Australasia. <http://www.rcpa.edu.au/Library/Practising-Pathology/Structured-Pathology-Reporting-of-Cancer/Cancer-Protocols>
- (24) Williams TA, Lenders JWM, Mulatero P, Burrello J, Rottenkolber M, Adolf C, Satoh F, Amar L, Quinkler M, Deinum J, Beuschlein F, Kitamoto KK, Pham U, Morimoto R, Umakoshi H, Prejbisz A, Kocjan T, Naruse M, Stowasser M, Nishikawa T, Young WF Jr, Gomez-Sanchez CE, Funder JW, Reincke M; Primary Aldosteronism Surgery Outcome (PASO) investigators. Outcomes after adrenalectomy for unilateral primary aldosteronism: an international consensus on outcome measures and analysis of remission rates in an international cohort. *Lancet Diabetes Endocrinol*. 2017; **5**: 689-699.
- (25) Williams TA, Gomez-Sanchez CE, Rainey WE, Giordano TJ, Lam AK, Marker A, Mete O, Yamazaki Y, Zerbini MCN, Beuschlein F, Satoh F, Burrello J, Schneider H, Lenders JWM, Mulatero P, Castellano I, Knösel T, Papotti M, Saeger W, Sasano H, Reincke M. Data from: International histopathology consensus for unilateral primary aldosteronism. Deposited 10th June 2020 <https://github.com/MedIVLMUMunich/HISTALDOconsensus/raw/master/Supplemental%20data.pdf>

- (26) Yamazaki Y, Omata K, Tezuka Y, Ono Y, Morimoto R, Adachi Y, Ise K, Nakamura Y, Gomez-Sanchez CE, Shibahara Y, Kitamoto T, Nishikawa T, Ito S, Satoh F, Sasano H. Tumor cell subtypes based on the intracellular hormonal activity in KCNJ5-mutated aldosterone-producing adenoma. *Hypertension*. 2018; **72**: 632-640.
- (27) Seccia TM, Caroccia B, Gomez-Sanchez EP, Gomez-Sanchez CE, Rossi GP. The biology of normal zona glomerulosa and aldosterone-producing adenoma: pathological implications. *Endocr Rev*. 2018; **39**: 1029-1056.
- (28) Sun N, Meyer LS, Feuchtinger A, Kunzke T, Knösel T, Reincke M, Walch A, Williams TA. Mass spectrometry imaging establishes 2 distinct metabolic phenotypes of aldosterone-producing cell clusters in primary aldosteronism. *Hypertension*. 2020; **75**: 634-644.
- (29) Nishimoto K, Seki T, Kurihara I, Yokota K, Omura M, Nishikawa T, Shibata H, Kosaka T, Oya M, Suematsu M, Mukai K. Case report: nodule development from subcapsular aldosterone-producing cell clusters causes hyperaldosteronism. *J Clin Endocrinol Metab*. 2016; **101**: 6-9.
- (30) Volpe C, Hamberger B, Höög A, Mukai K, Calissendorff J, Wahrenberg H, Zedenius J, Thorén M. Primary aldosteronism: functional histopathology and long-term follow-up after unilateral adrenalectomy. *Clin Endocrinol (Oxf)*. 2015; **82**: 639-647.
- (31) Monticone S, D'Ascenzo F, Moretti C, Williams TA, Veglio F, Gaita F, Mulatero P. Cardiovascular events and target organ damage in primary aldosteronism compared with essential hypertension: a systematic review and meta-analysis. *Lancet Diabetes Endocrinol*. 2018; **6**: 41-50.
- (32) Hundemer GL, Curhan GC, Yozamp N, Wang M, Vaidya A. Cardiometabolic outcomes and mortality in medically treated primary aldosteronism: a retrospective cohort study. *Lancet Diabetes Endocrinol*. 2018; **6**: 51-59.

Figure Legends:

Figure 1: HISTALDO consensus procedure

Paraffin-embedded adrenals were selected from HE staining and CYP11B2 immunohistochemistry to cover the wide spectrum of adrenal histopathology observed in surgically-treated patients for unilateral PA (37 of 90 adrenals). Whole slide images of the 37 HE-stained adrenals were assessed by 5 pathologists (group 1 pathologists, round A) for histopathology associated with “classical” or “non-classical” unilateral PA. Group 1 pathologists subsequently assessed the same adrenals based on HE and CYP11B2 (aldosterone synthase) immunostaining (round B) to evaluate the utility of CYP11B2 IHC in the diagnostic pathology of unilateral PA. Diverse features associated with unilateral PA for the consensus building phase were identified from histopathologic findings. Consensus was achieved by two rounds of questionnaires comprising an open questionnaire, a dichotomous questionnaire (agree or disagree) and a face-to-face meeting (see Methods for further details). The consensus criteria were provided to a group of 6 additional pathologists (group 2 pathologists) as a guide for HE and CYP11B2 IHC-based examination of 18 of the 37 adrenals assessed by the group 1 pathologists. The 18 adrenals comprised 6 adrenals for which group 1 pathologists showed agreement (3 cases of agreement for classical and 3 cases of agreement for non-classical histology of unilateral PA (25, adrenals #1 to #6) and all 12 adrenals for which group 1 pathologists showed a high level of disagreement (25, adrenals #7 to #18).

Figure 2. Agreement between group 1 and group 2 pathologists for the histopathologic diagnosis of unilateral primary aldosteronism.

Agreement was defined as at least 4 of the 5 group 1 pathologists or at least 4 of the 6 group 2 pathologists reaching the same histopathologic diagnosis. Classical, indicates “classical” histopathology associated with unilateral PA of a solitary APA or APN; non-classical, indicates “non-classical” histopathology of MAPM or MAPN (or MAPM and MAPN together) or APDH.

Figure 3. Histopathologic features in surgically removed adrenals from patients with unilateral primary aldosteronism

Paraffin-embedded adrenal sections (3 μm) were processed and stained for haematoxylin-eosin (H&E) and immunostained for CYP11B2 (aldosterone synthase) using the mouse monoclonal anti-human CYP11B2 antibody (clone 17B) (10). APAs are shown with homogeneous (**Panel A**) and heterogeneous (**Panel B**) CYP11B2 immunostaining. The CYP11B2 positive immunostaining in tumour cells distinguishes an APA from a nonfunctioning adenoma (**Panel C**). APNs (aldosterone-producing nodules) are morphologically visible with HE staining (**Panel D**) whereas APMs (aldosterone-producing micronodules) are morphologically indistinct from adjacent adrenocortical cells (**Panel E**).

Black scale bar, 2 mm; white scale bar, 200 μm .

Histopathological entity	Abbreviation	Definition
Aldosterone-producing adrenocortical carcinoma	APACC	Aldosterone-producing malignant neoplasms, including variants, follow the same pathologic criteria of other adrenocortical cancers.
Aldosterone-producing adenoma	APA	Well circumscribed CYP11B2*-positive solitary neoplasm (≥ 10 mm diameter) composed of clear or compact eosinophilic cells or both cell types.
Aldosterone-producing nodule	APN	CYP11B2-positive lesion (< 10 mm diameter)** morphologically visible with haematoxylin-eosin staining. An APN often displays a gradient of CYP11B2 immunostaining decreasing in intensity from the outer to the inner part of the lesion.
Aldosterone-producing micronodule (formally known as aldosterone-producing cell cluster)	APM	CYP11B2-positive lesion (< 10 mm diameter)** composed of zona glomerulosa cells located beneath adrenal capsule that do not differ in morphology from adjacent adrenocortical cells by haematoxylin-eosin staining. An APM often displays a gradient of CYP11B2 immunostaining decreasing in intensity from the outer to the inner part of the lesion.
Multiple aldosterone-producing nodules or multiple aldosterone-producing micronodules (formally known as micronodular hyperplasia)	MAPN or MAPM	Multiple APN or multiple APM located beneath the adrenal capsule with intermittent regions of normal zona glomerulosa. MAPN and MAPM can coexist in the same adrenal.
Aldosterone-producing diffuse hyperplasia (APDH)	APDH	Relatively broad and uninterrupted strip of zona glomerulosa cells with more than half of these cells displaying CYP11B2-positive immunostaining.

Table 1. HISTALDO consensus for nomenclature and histopathology of adrenal cortical lesions in unilateral primary aldosteronism.

*CYP11B2= aldosterone synthase. CYP11B2 immunostaining must be performed using a well validated antibody (10)

**The histopathologic diagnosis of small lesions requires appropriate tissue sectioning to allow assessment of greatest diameter or dimension and to avoid distortion of lesion architecture

Variable	N	Total Cohort [n=36]	Classical [n=24]	Non-classical [n=12]	P-value
Age at surgery (years)	36	49 (13.4)	49 (13.6)	49 (13.6)	0.959
Sex* (ref. female)	36	20 (55.6%)	13 (54.2%)	7 (58.3%)	0.813
BMI (kg/m ²)	36	26.7 (4.83)	26.5 (4.51)	27.0 (5.62)	0.800
Known duration of HTN (months)	35	50 (4 to 134)	11 (3 to 100)	114 (48 to 176)	0.010
Genotype: KCNJ5 mutated	29	12 (41.4%)	11 (50.0%)	1 (14.3%)	0.187
Largest nodule size at pathology (diameter, mm)	30	9 (7 to 18]	12 (8 to 20)	6 (3 to 10)	0.019
Clinical parameters at baseline					
Plasma aldosterone (pmol/L)	36	627 (457 to 870)	659 (457 to 922)	567 (409 to 754)	0.518
DRC (mU/L)	36	3.3 (2.0 to 7.1)	2.2 (2.0 to 7.1)	4.4 (2.0 to 13.8)	0.416
ARR ([pmol/L]/[mU/L])	36	162 (71 to 356)	170 (82 to 356)	139 (41 to 355)	0.476
Lowest serum potassium (mmol/L)	36	3.1 (0.52)	3.0 (0.43)	3.4 (0.62)	0.031
Systolic BP (mmHg)	36	147 (21.4)	148 (24.1)	147 (15.7)	0.927
Diastolic BP (mmHg)	36	92 (18.1)	92 (19.8)	93 (14.8)	0.853
AntiHTN medication (defined daily dose)	36	2.13 (1.00 to 3.88)	2.38 (1.13 to 3.88)	2.00 (0.81 to 3.75)	0.608
Lateralization index	33	12.9 (5.1 to 27.2)	13.9 (6.7 to 36.2)	5.8 (4.4 to 11.5)	0.048
Clinical parameters at follow-up					
Plasma aldosterone (pmol/L)	34	323 (183 to 584)	276 (155 to 494)	473 (240 to 1086)	0.058
DRC (mU/L)	34	14.5 (6.6 to 25.4)	17.0 (9.2 to 28.9)	6.5 (4.4 to 18.4)	0.044
ARR ([pmol/L]/[mU/L])	34	28 (8 to 52)	21 (6 to 32)	48 (28 to 115)	0.006
Lowest serum potassium (mmol/L)	34	4.2 (0.46)	4.4 (0.41)	3.9 (0.42)	0.006
Systolic BP (mmHg)	34	136 (16.2)	134 (17.2)	140 (14.0)	0.338
Diastolic BP (mmHg)	34	87 (12.6)	86 (14.2)	88 (9.5)	0.758
AntiHTN medication (defined daily dose)	34	0.83 (0.00 to 2.13)	0.58 (0.00 to 2.53)	1.00 (0.50 to 1.88)	0.423
Clinical Outcome					
Complete (n; %)		4 (11.8%)	4 (18.2%)	0 (0.0%)	
Partial (n; %)	34	22 (64.7%)	13 (59.1%)	9 (75.0%)	0.286
Absent (n; %)		8 (23.5%)	5 (22.7%)	3 (25.0%)	
Biochemical Outcome					
Complete (n; %)		22 (64.8%)	18 (81.9%)	4 (33.3%)	0.008**
Partial (n; %)	34	6 (17.6%)	3 (13.6%)	3 (25.0%)	0.641**
Absent (n; %)		6 (17.6%)	1 (4.5%)	5 (41.7%)	0.014**

Table 2. Clinical characteristics of patients stratified by histopathologic findings of classical and non-classical unilateral primary aldosteronism

Unadjusted analysis of clinical parameters with data shown as the mean (SD), n (%), or median (IQR). P values less than 0.05 were considered significant. Patient data from all cases of agreement between pathologists (36 of 37 resected adrenals with 25 cases of agreement between group 1 pathologists and 11 cases of agreement between group 2 pathologists (Figure 2). The remaining patient with disagreement between pathologists was excluded from the analysis.

Classical, indicates “classical” histopathology associated with unilateral PA of a solitary APA or APN; non-classical, indicates “non-classical” histopathology of MAPM or MAPN (or MAPM and MAPN together) or APDH. Adrenal nodule diameter refers to the size of the largest nodule measured at pathology; lowest serum potassium refers to the lowest recorded serum potassium ion concentration and antihypertension medication is expressed as defined daily dose (DDD) which is the assumed average maintenance dose per day for a drug used for its main indication in adults (ATC/DDD Index 2010). The catheterization of the right adrenal gland was unsuccessful for three of 36 patients (lateralization indices could not be calculated). Follow-up measurements were unavailable for two of the 36 patients. Pairwise differences are shown for biochemical outcomes which displayed an overall group difference ($p=0.017$). Genotype data was available for 29 of the 36 patients: a *KCNJ5* mutation positive group ($n=12$), and a *KCNJ5* mutation negative group ($n=17$). The latter group comprised those with no mutation detected ($n=13$), *ATP1A1* mutations ($n=2$), a *CACNA1D* mutation, and a *PRKACA* mutation. Clinical and biochemical outcomes after unilateral adrenalectomy were assessed in accordance with the PASO criteria at 6-12 months after surgery (24).

ARR, aldosterone-to-renin ratio; BMI, body mass index; BP, blood pressure; DRC direct renin concentration; HTN, hypertension; *KCNJ5*, potassium inwardly rectifying channel subfamily J member 5; ref., reference.

*The p-value is for sex in general; **overall p-value for biochemical outcomes= 0.009.

Figure 1

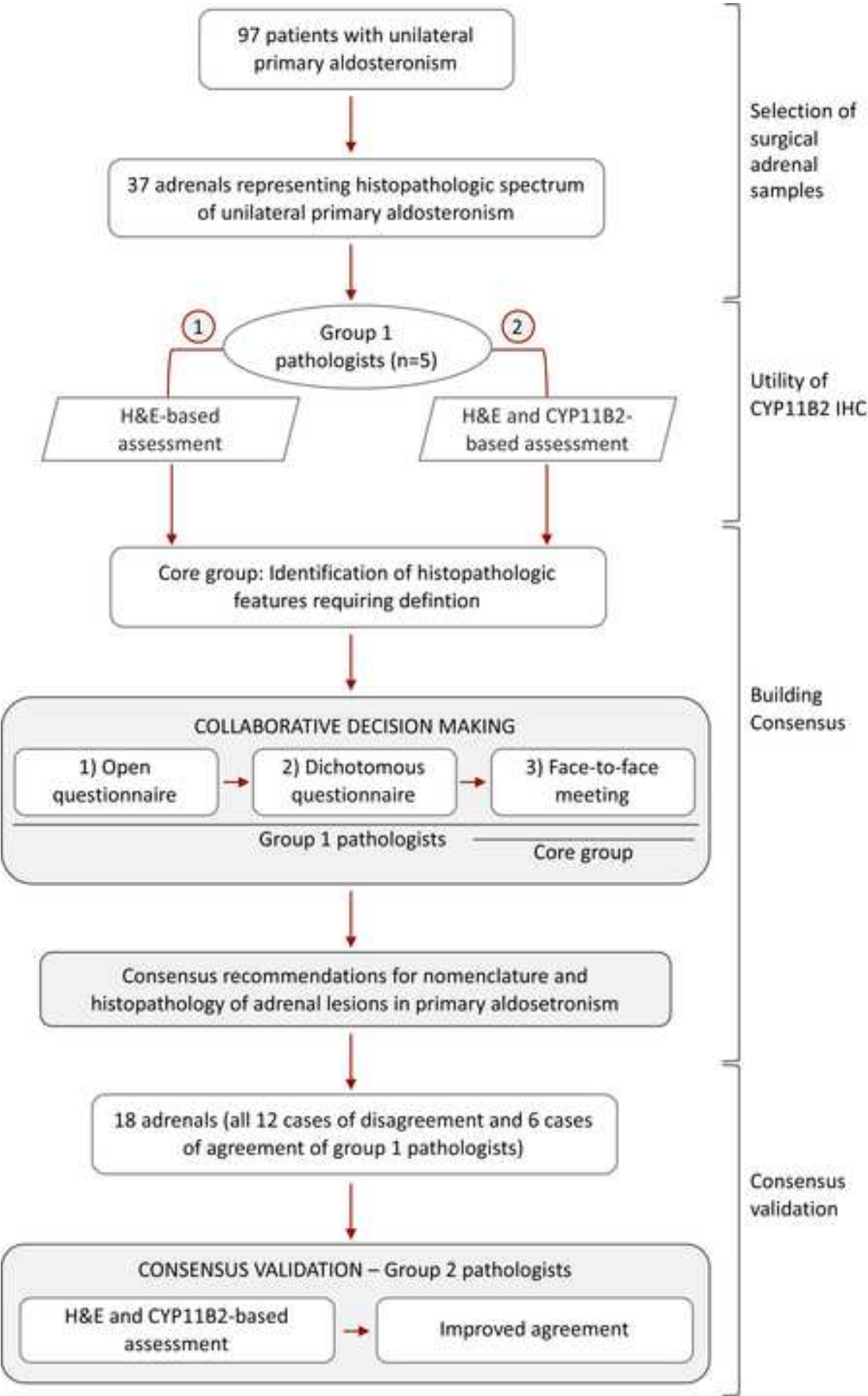

Figure 2

[Click here to access/download;Figure;Figure 2.tiff](#)

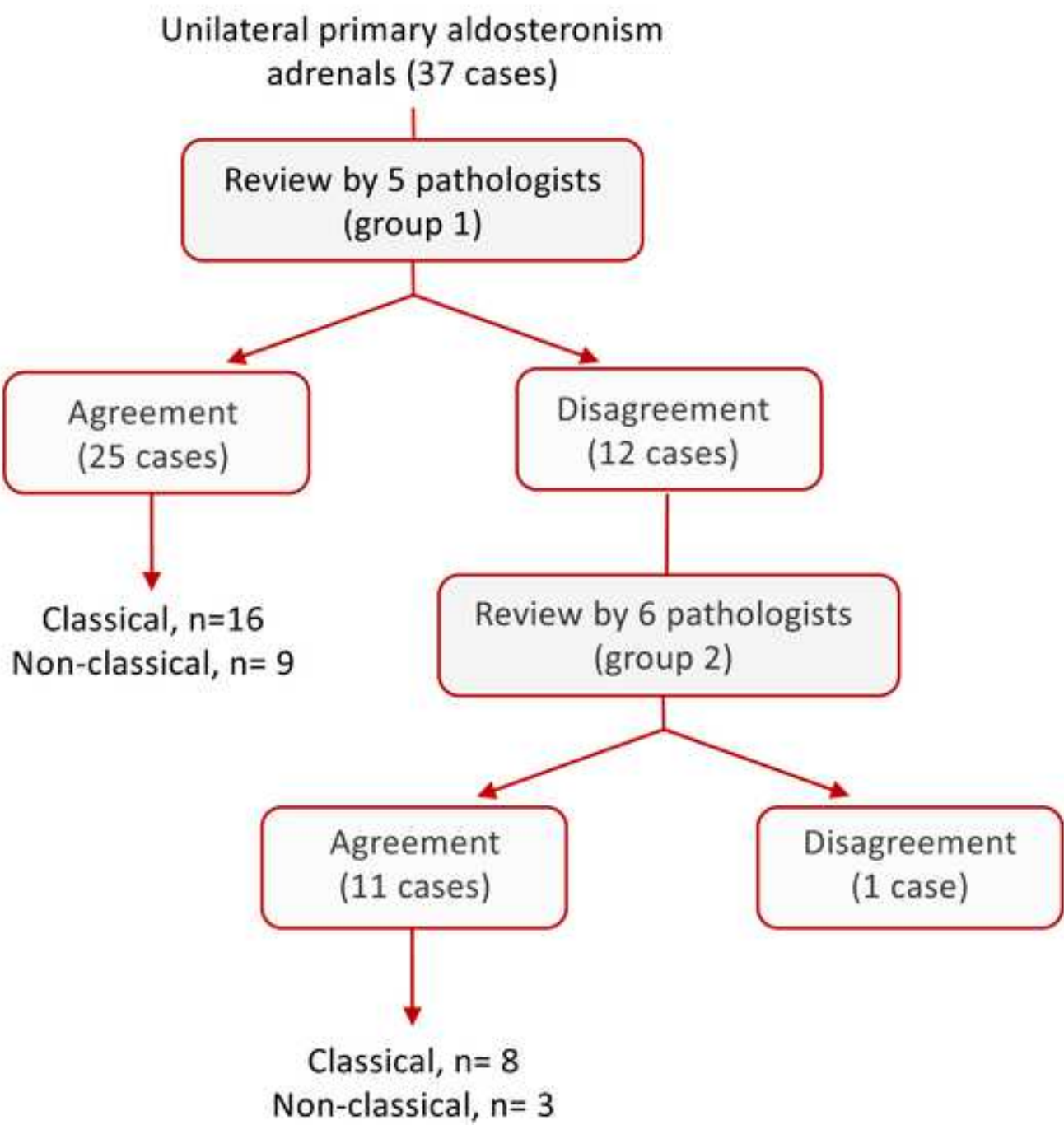

Figure 3

[Click here to access/download;Figure;FIGURE 3.tif](#)

