

AperTO - Archivio Istituzionale Open Access dell'Università di Torino

Mammalian target of rapamycin signaling activation patterns in neuroendocrine tumors of the lung.

This is the author's manuscript

Original Citation:

Availability:

This version is available <http://hdl.handle.net/2318/84518> since

Published version:

DOI:10.1677/ERC-10-0157

Terms of use:

Open Access

Anyone can freely access the full text of works made available as "Open Access". Works made available under a Creative Commons license can be used according to the terms and conditions of said license. Use of all other works requires consent of the right holder (author or publisher) if not exempted from copyright protection by the applicable law.

(Article begins on next page)



UNIVERSITÀ DEGLI STUDI DI TORINO

This is an author version of the contribution published on:

Questa è la versione dell'autore dell'opera:

[Endocrine related cancer, 17 (4), 2010, DOI 10.1677/ERC-10-0157]

*ovvero [Righi L, Volante M, Rapa I, Tavaglione V, Inzani F, Pelosi G, Papotti M.,
17 (4), Bio Scientifica, 2010, pagg.977-987]*

The definitive version is available at:

La versione definitiva è disponibile alla URL:

[<http://erc.endocrinology-journals.org/content/17/4/977.long>]

**MAMMALIAN TARGET OF RAPAMYCIN (mTOR) SIGNALLING ACTIVATION
PATTERNS IN NEUROENDOCRINE TUMORS OF THE LUNG**

**Luisella Righi¹, Marco Volante¹, Ida Rapa¹, Veronica Tavaglione¹, Frediano Inzani²,
Giuseppe Pelosi³, Mauro Papotti¹.**

¹Divisions of Pathology, Department of Clinical & Biological Sciences, University of Turin at San
Luigi Hospital, Orbassano, Torino; ²Division of Pathology, University of Parma, Parma;
³Diagnostic Histopathology Unit, European Institute of Oncology and Department of Medicine,
Surgery and Dentistry at the University of Milan, Milano, Italy.

Short Title: mTOR signalling pathway in lung neuroendocrine tumors.

Keywords: lung, neuroendocrine tumors, carcinoid, mTOR, signalling.

Address for correspondence:

Luisella Righi, MD

Department of Clinical & Biological Sciences, University of Turin at San Luigi Hospital,
Regione Gonzole 10, 10043 Orbassano, Torino, Italy.

Tel: +390119026018

Fax +390119026753;

e-mail: luisella.righi@unito.it

ABSTRACT

Among alternative therapeutic strategies in clinically aggressive neuroendocrine tumors (NET) of the lung, promising results have been obtained in experimental clinical trials with mTOR inhibitors, though in the absence of a proven mTOR signalling activation status. This study was aimed at analyzing the expression of phosphorylated mTOR (p-mTOR) and of its major downstream activation molecules p70-S6K (p-S6K) and 4EBP1 (p-4EBP1) in a large series of 218 surgically resected, malignant lung NETs, including 24 metastatising typical carcinoids, 73 atypical carcinoids, 60 large cell neuroendocrine carcinomas (LCNEC) and 61 small cell carcinomas (SCLC). By immunohistochemistry, higher levels of p-mTOR and p-S6K were detected in low-to intermediate grade tumors in comparison with high grade tumors ($p<0.001$), at variance with p-4EBP1 which was mainly expressed in LCNEC and SCLC ($p<0.001$). Western blot analysis of NET tumor samples and lung NET cell lines confirmed such findings. A strong correlation between p-mTOR and p-S6K expression ($p<0.0001$) proved the activated status of mTOR pathway. Moreover, p-mTOR protein expression was positively associated with somatostatin receptor(s) expression. None of the investigated molecules impacted on survival. However, in low grade tumors, low p-mTOR expression correlated with lymph node metastases ($p=0.016$), recurrent disease and survival ($p=0.005$). In conclusion, these data demonstrate a differential mTOR activation status in the spectrum of pulmonary NETs, possibly suggesting that mTOR pathway profiling might play a predictive role in patients candidate for mTOR-targeted therapies.

1 INTRODUCTION

2

3 The management of lung neuroendocrine tumors (NET) mainly depends on both grade of
4 differentiation (low-to intermediate *vs* high grade) and clinical stage at diagnosis (localized *vs*
5 metastatic). Surgery is the treatment of choice for low-to intermediate grade (i.e. typical or atypical
6 carcinoids) and localized tumors, while in high grade and/or disseminated lesions chemotherapy is
7 generally preferred (Pelosi *et al.* 2006; Garcia-Yuste *et al.* 2008). Traditional therapies offer limited
8 benefits to patients with advanced disease: the traditional DNA-damaging cytotoxic agents (i.e.
9 platinum-based drugs) have low efficacy and although a large number of therapeutic options have
10 been explored, there is little consensus on a single standard treatment approach (Srirajaskanthan *et*
11 *al.* 2008), especially in the group of clinically aggressive bronchial carcinoids.

12 Emerging data on the molecular mechanisms of carcinogenesis and tumor progression prompted
13 a new era of molecular therapeutics with the development of selective targeted agents. In this
14 context, there are several, yet poorly explored, potential therapeutic options for lung NET including
15 somatostatin analogs, inhibitors of the VEGF pathway, and inhibitors of the mammalian Target Of
16 Rapamycin (mTOR) which have shown promising activity in recent clinical studies (Duran *et al.*
17 2007; Kulke 2007; Yao *et al.* 2008).

18 mTOR is a serine threonine kinase that participates in the regulation of proliferation, cell growth
19 and apoptosis through modulation of cell cycle progression (Vignot *et al.* 2005). The activated
20 (phosphorylated) mTOR kinase leads to the subsequent phosphorylation of downstream effectors:
21 the ribosomal p70S6-kinase (S6K) and the eukaryotic initiation factor 4E-binding protein 1
22 (4EBP1), two key proteins that regulate translation of mRNAs into proteins required for cell cycle
23 progression from G1 to S phase (Podsypanina *et al.* 2001; Dancey 2006). Recent insights revealed a
24 significant complexity of the mTOR pathway that seems to cross talk with other well-characterized
25 signalling cascades, thus paving the way to the use of combined therapies (Bjornsti and Houghton
26 2004; Guertin and Sabatini 2007; Meric-Bernstam and Gonzalez-Angulo 2009). mTOR signalling

1 pathway can be upstream activated - most commonly via the PI3 Kinase/AKT pathway - by
2 receptors such as somatostatin receptors or insulin-like growth factor receptor 1 or by loss of
3 inhibiting molecules, such as PTEN (von Wichert *et al.* 2000; Wang *et al.* 2002). Rapamycin
4 (Sirolimus, Wyeth, Philadelphia, PA) and its derivatives are immunosuppressive macrolides that
5 specifically block mTOR signalling and have been shown to possess anti-proliferative activity in a
6 variety of malignancies both *in vitro* (Zitzmann *et al.* 2007) and in phase II clinical trials (Yao *et al.*
7 2008). Inhibition of mTOR prevents phosphorylation of S6K, 4EBP1 and, indirectly, other proteins
8 involved in the transcription and cell cycle control, leading to G1 phase cell growth arrest.

9 Two rapamycin derivatives have recently been evaluated in patients with NETs: Temsirolimus
10 (CCI-779; Wyeth, Madison, NJ) and Everolimus (RAD001; Novartis, Basel, Switzerland). A
11 multicentric study has recently demonstrated that Temsirolimus effectively down-regulates the
12 phosphorylation of S6K and that higher baseline levels of phospho-S6K and phospho-mTOR seem
13 to predict a better response in advanced neuroendocrine (NE) carcinomas (Duran *et al.* 2006),
14 although Temsirolimus does not modified the progression-free survival in advanced small cell lung
15 cancer patients (Pandya *et al.* 2007). New perspectives flow from phase I trials aimed at
16 determining the safety, tolerability, pharmacokinetics and pharmacodynamics of novel mTOR
17 inhibitors such as Deforolimus (AP23573, Ariad Pharmaceuticals, Cambridge, MA), that was well
18 tolerated and showed encouraging antitumor activity (Mita *et al.* 2008). Furthermore, *in vitro*
19 studies and *in vivo* clinical trials combining mTOR inhibitors and the somatostatin analog octreotide
20 have recently been published with controversial results in terms of additive anti-tumoral effects of
21 the two compounds (Grozinsky-Glasberg *et al.* 2008; Moreno *et al.* 2008; Yao *et al.* 2008).

22 Despite all the above pre-clinical and clinical studies on the anti-neoplastic efficacy of mTOR
23 inhibitors in a variety of tumors, data on the activation status of mTOR signalling cascade in
24 pulmonary NET are still lacking. In this respect, a detailed protein expression map of mTOR
25 pathway-related molecules in lung NET, could not only define specific expression patterns
26 predictive of clinical response, as suggested for other malignancies (Lam *et al.* 2007), but also

investigate the prognostic implications of these molecules. Therefore, aim of this study was to evaluate the expression of activated mTOR related proteins in a large series of pulmonary NET - with special reference to clinically malignant cases.

MATERIALS AND METHODS

Case selection. Eight hundred eighty three surgically resected NETs of the lung were recorded between 1989 and 2007 in the pathology files of the Universities of Turin and Parma and the European Institute of Oncology of Milan (467, 188 and 217 cases, respectively). Among them, a series of 218 clinically malignant lesions (129 cases from Turin, 40 from Parma and 49 from Milan) was collected, including 24 typical carcinoids (TC) with lymph node metastases at the time of the diagnosis (TC mets), 73 atypical carcinoids (AC) with or without lymph node metastases, 60 large cell neuroendocrine carcinomas (LCNEC) and 61 small cell carcinomas (SCLC). Pathological samples corresponded to primaries in all but 15 cases, where lymph node metastases were the only available material. In 15 cases, primary tumor and corresponding lymph node metastasis was analyzed. All cases were classified according to the last 2004 WHO Classification on Lung Tumors (Travis *et al.* 2004) and the clinical and pathological characteristics collected elsewhere (Righi *et al.* 2009) and including sex, age, primary tumour size, Ki-67 labeling index (expressed as the percentage of positive cells in highest labeling areas), nodal status, stage, follow up and site of distant metastases were detailed in Table 1. Forty consecutive non metastatic TC were raised from the files of the University of Turin to be used as control group for baseline expression of the markers under evaluation. All cases were anonymized by a pathology staff member not involved in the study. Clinical data were compared and analysed through coded data, only. The study was approved by the institutional review board of the Hospital

Immunohistochemistry. Immunohistochemistry was performed using monoclonal antibodies against Ser2448-phospho-mTOR (p-mTOR, rabbit 49F9, diluted 1/100), Thr389-phospho-p70S6K, (p-S6K, mouse 1A5, diluted 1/400) and Thr37/46-phospho-4EBP1 (p-4EBP1, rabbit 236B4, diluted 1/300); all antibodies were purchased from Cell Signalling Technologies, Beverly, MA. Five micron-thick paraffin sections were collected onto charged slides, deparaffinized and re-hydrated in water. After antigen retrieval in pH 6.0 citrate buffer for 5 minutes at 125°C in a pressure cooker, the relevant primary antibodies were incubated overnight at 4°C. Immunoreactions were revealed by a biotin-free dextran-chain detection system (Envision, DakoCytomation, Glostrup, Denmark), and developed using 3'-3'-diaminobenzidine as the chromogen. The specificity of all reactions was validated in parallel control sections omitting the primary antibodies for each immunohistochemical run.

Immunohistochemical data interpretation. Immunohistochemical findings were evaluated independently by two of us (LR and MV) and cases with conflicting scores were reviewed jointly at a multi-head microscope until a consensus was reached. All cases were evaluated using a semi-quantitative histological score (H-score) (Huang *et al.* 2005; Cappia *et al.* 2008) taking into account both the percentage of positive tumor population within the whole section and the immunostaining intensity evaluated subjectively as being negative (0), weak (1), moderate (2) and strong (3). For each case, the H-score was obtained multiplying the percentages of reactive cells by the corresponding immunostaining intensity obtaining a final score ranging from 0 to 300.

Western Blot analysis. Four lung neuroendocrine tumor cell lines (from typical - H727 - and atypical - H720 - carcinoids, and from small cell carcinomas, H69 and H526) were available from ATCC (Manassan, VA, USA). In addition, 14 frozen lung NET samples, not included in the present

series of 218 cases, were available from the tissue bank of the Pathology Unit at the University of Turin.

All samples were homogenized and lysated in TNE lysis buffer supplemented with 1% protease inhibitor cocktail (Complete, Roche Diagnostic Corporation, IN). The protein concentration was evaluated using BCA protein assay Kit (Pierce, Milwaukee, WI), and 50 micrograms of protein were resolved in 8% SDS-PAGE and transferred to nitrocellulose membranes for each experiment. The membrane blots were blocked for 1h with 5% BSA in TBS-Tween 0,1% and incubated overnight 4°C with primary antibody: anti-p-AKT (Thr 308, 1:1000), anti-p-mTOR (Ser2884, 1:1000), anti-p-p70S6K (Thr 389, 1: 2000) (all from Cell Signalling Technology, Beverly, MA). Anti- β -Actin (1:1000, Santa Cruz Biotechnology, Santa Cruz, CA) was used as the loading control. Immunoreactive proteins were visualized using horseradish peroxidase–conjugated anti-mouse or anti-rabbit antibody (1:3,000 and 1:1,000, respectively) and Enhanced Chemiluminescence (ECL) (Amersham, Biosciences, Piscataway, NJ) as the substrate.

Statistical analysis. Statistical analysis was performed using Graphpad 4 software and the results were considered statistically significant at a level of $p < 0.05$. One-way ANOVA and non parametric Mann-Whitney *U* tests were used to compare the distribution of the markers investigated among the different tumor groups and with respect to clinical pathological variables. The Spearman test was used to analyze the correlation index among markers expression. Overall survival analysis was performed using the Kaplan-Meier method and Log-Rank test.

RESULTS

Distribution of mTOR signalling molecules in lung NETs. Immunohistochemical staining for p-mTOR and p-4EBP1 provided the expected cytoplasmic pattern, while p-S6K showed either a cytoplasmic perinuclear dot-like or a diffuse nuclear pattern of staining.

1 In peri-tumoral non neoplastic parenchyma, a weak p-mTOR, p-S6K and p-4EBP1
2 immunoreactivity was observed in normal bronchial epithelium and endothelia. Alveolar histiocytes
3 were also reactive for p-S6K and p-4EBP1, whereas a strong p-mTOR immunoreactivity was
4 detected in reactive alveolar epithelial cells at the periphery of the tumors (data not shown).

5 Distribution of p-mTOR and its downstream activation molecules was significantly different
6 among the various NET types (all $p < 0.0001$, Figure 1). In particular, p-mTOR and p-S6K were
7 expressed at higher levels in low-to-intermediate grade tumors (LG, corresponding to TC mets and
8 AC) as compared to high-grade carcinomas (HG, corresponding to LCNEC and SCLC) ($p < 0.001$
9 and $p = 0.027$, respectively), whereas an opposite distribution held true for p-4EBP1 in LG and HG
10 tumors, respectively ($p < 0.001$). In the group of LG tumors, TC mets showed the highest mean H-
11 score values for p-mTOR and p-4EBP1, albeit statistically not different as compared to the control
12 TC and AC groups. At variance, p-S6K H-score distribution was similar in control TC and TC
13 mets, but significantly lower in AC as compared to both TC mets and control TC ($p < 0.001$).
14 Notably, a wide dispersion of H-score values was detected within individual tumor groups (range of
15 H-score being 0-220, 0-220, 0-170 and 0-110 for TC mets, AC, LCNEC and SCLC, respectively).
16 In the 15 cases where metastatic tumor tissue was compared to the primary lesion, no significant
17 differences were observed in terms of both the intensity and the percentage of positive cells for any
18 of the three markers under investigation.

19 Western blot analysis (Figure 2) confirmed the heterogeneity of mTOR pathway activation in
20 lung NETs. Phospho-mTOR and, more markedly, p-AKT and p-S6K proteins were expressed
21 consistently in carcinoid samples, both typical and atypical. Interestingly, the two lung carcinoid
22 cell lines showed opposite activation patterns thus proving to be potential models for functional
23 tests aimed at clarifying the mechanisms of mTOR pathway activation. By contrast, in HG tumor
24 samples both p-mTOR and p-S6K were negative or weakly positive, except for one case. In parallel,
25 p-AKT expression was preserved, though to a generally lower extent, thus suggesting the activation
26 of alternative AKT-mediated signalling pathways in these tumors.

Clinical pathological associations. The distribution of p-mTOR, p-S6K and p-4EBP1 expression according to H-score values and clinical pathological variables is shown in Table 2.

Phospho-mTOR and its downstream effectors did not correlate with proliferation or disease stage. By contrast, in LG tumors high p-mTOR expression associated with parameters indicative of a more favorable outcome, such as negative nodal status (in AC group, $p=0.016$) and disease free status ($p=0.005$). Phospho-S6K followed the same association, although slightly below statistical significance, whereas p-4EBP1 did not. Moreover, p-S6K and p-4EBP1 were expressed at higher levels in small tumors, with a strong significance in LG (p-S6K, $p=0.006$) and HG (p-4EBP1, $p=0.008$) tumors, respectively.

No association was found between p-mTOR, p-S6K and p-4EBP1 and overall survival, in either LG or HG tumors.

Correlation among mTOR signalling and somatostatin receptor expression. The functional activation of mTOR signalling pathway was defined by analyzing the correlation of expression between p-mTOR and its downstream molecules. A strong positive correlation was observed between p-mTOR and its effector p-S6K. The strong correlation was maintained in LG and HG tumors when analyzed separately. Phospho-4EBP1 weakly correlated with p-mTOR but maintained a significant association with p-S6K (Table 3).

Moreover, data obtained by our group on the expression distribution of somatostatin receptor (SSTR) type 2A and 3 (Righi *et al.* 2009) in the same series, demonstrate an heterogeneous but significant progressive decrease of expression from low to high grade forms. Somatostatin receptor type 2A was over-expressed in metastatic typical carcinoids as compared to atypical carcinoids and clinically benign typical carcinoids. Furthermore a positive correlation was detected between p-mTOR (and p-S6K) and SSTR type 2A. This finding was evident both in LG and HG tumor groups ($p=0.034$ and $p=0.0075$, respectively). In addition, although to a lower extent, p-mTOR correlated

1 to SSTR type 3 expression (p=0.034). By contrast p-4EBP1 did not correlate with SSTRs
2 expression.

3 4 5 **DISCUSSION**

6
7 In the current study, we present the first evidence of activated mTOR signalling pathway in
8 pulmonary NETs, with a specific focus on aggressive forms of these tumors, which are a challenge
9 for the correct clinical management and could benefit from mTOR targeted therapies.

10 The functional activation of the PI3K/AKT/mTOR signalling pathway has never been
11 extensively investigated in pulmonary or other NETs, except for indirect evidence of the expression
12 of functionally related molecules such as PTEN (Wang *et al.* 2002), tuberous sclerosis complex
13 (TSC) (Yao 2007), AKT (Shah *et al.* 2006) and IGF1R (von Wichert *et al.* 2000).

14 Nevertheless, the clinical interest in mTOR has increased in recent years, since the development
15 of selective inhibitors, and several preclinical trials have been conducted to test their efficacy in
16 different human malignancies, including NETs (Duran *et al.* 2006; Kulke 2007; Zitzmann *et al.*
17 2007). However, controversial results in terms of clinical response to mTOR inhibitors have been
18 obtained in NETs, possibly reflecting the heterogeneity of mTOR pathway functional status among
19 different NET entities and within individual tumors of the same histotype.

20 A growing body of the literature regarding molecular drugs, such as EGFR tyrosine kinase
21 inhibitors, supports the view that the selection of patients is always the fundament to benefit from
22 these therapies at the best. Therefore, the clinical effort on the development of mTOR targeting
23 therapies should be guided by the definition of its pathway activation status within individual NETs,
24 also identifying specific profiles of pathogenetic and predictive interest.

25 In this context, immunohistochemistry is the most reliable, reproducible, cost-effective and
26 clinically applicable technique to investigate large tumor series, after assuming that specific

1 antibodies against phosphorylated (active) forms of the target molecules are used through a semi-
2 quantitative evaluation. An example supporting this point of view derives from a phase II trial on
3 the effect of Temsirolimus (a rapamycin derivative) in advanced NE carcinomas. Although this
4 study concluded that this agent had little activity, not warranting further single-agent evaluation in
5 this neoplastic setting, it was clearly shown that Temsirolimus inhibited S6K phosphorylation and
6 that higher baseline levels and lower levels after therapy of p-mTOR were predictive factors of
7 better response (Duran *et al.* 2006).

8 Our study demonstrates that mTOR is consistently found in pulmonary NETs of different
9 histological types, with a higher expression in low-to-intermediate grade tumors. The correlation
10 between mTOR and its downstream molecules, confirmed also by Western Blot analysis, strongly
11 supports the view that mTOR pathway is functionally activated in a subset of pulmonary NETs.
12 Such correlation was stronger and more significant with p-S6K that is directly involved in mTOR
13 signalling cascade (Guertin and Sabatini 2007) than with p-4EBP1 that, conversely, may be
14 phosphorylated by other kinases, too (Heesom *et al.* 2001; Wang *et al.* 2003). Moreover, the
15 heterogeneous distribution of the molecules under investigation within individual histological
16 subtypes indicates the existence of different functional levels of the pathway, and reinforces the
17 contention that typing different mTOR pathway-related molecules might help to correctly select
18 patients for mTOR inhibitor-guided treatments (Meric-Bernstam and Gonzalez-Angulo 2009). In
19 this respect, a weakness of the present study is its retrospective character and the lack of clinical
20 correlates between mTOR and related molecule(s) expression, and the clinical response of patients
21 to mTOR inhibitor treatments. This limitation partly reflects the current lack of standardized
22 therapeutic approaches to the use of these drugs in the setting of clinically aggressive lung NETs.

23 Another interesting finding is the correlation that mTOR demonstrated with SSTR expression of
24 both 2A and 3 types. Biologically, this observation seems to support the view that mTOR activity
25 might be modulated also by SSTR in the light of experimental observations on octreotide capability
26 to down-regulate mTOR-upstream molecules, such as PI3 Kinase and AKT, eventually leading to

1 anti-proliferative activity (Theodoropoulou *et al.* 2006). Such cross-talk between SSTRs and mTOR
2 might explain the results of recent *in vitro* and *in vivo* studies on the anti-tumoral efficacy of
3 combined mTOR inhibitor and octreotide treatment in NETs (Grozinsky-Glasberg *et al.* 2008;
4 Moreno *et al.* 2008; Yao *et al.* 2008).

5 In the current tumor series, all the mTOR-related molecules failed to show a significant impact
6 on overall survival. However, higher levels of p-mTOR and p-S6K expression were associated to
7 more favorable clinico-pathological parameters; for example, they were found in LG tumor groups
8 and associated with negative nodal status (in the AC group, only) or with disease free status (in LG
9 tumor group). By contrast, 4EBP1 was unrelated to clinical pathological characteristics, suggesting
10 activation from alternative kinase pathways other than mTOR. The literature on the prognostic role
11 of mTOR pathway activation status in human tumors is scanty and controversial, supporting a
12 favorable impact in some models, such as ovarian cancer (Noske *et al.* 2008), and an adverse
13 prognostic effect in others, such as renal cell (Pantuck *et al.* 2007; Campbell *et al.* 2008), breast
14 (Noh *et al.* 2008) and biliary tract (Herberger *et al.* 2007) carcinomas. However, no study was
15 previously designed to investigate the prognostic implications of mTOR pathway activation players
16 in NETs.

17 In conclusion, we first described the activation pattern of mTOR/S6K/4EBP1 signalling
18 pathway in a large series of aggressive pulmonary NETs, also providing evidence for cross-talking
19 with the SSTR pathway. These data support the concept that a detailed protein mapping of mTOR
20 pathway-related molecules in lung (and possibly other) NETs may drive a more selective strategy
21 for targeting mTOR in individual neuroendocrine tumors.

22

1 **Declaration of interest:** all Authors declare the absence of any conflict of interest.

2

3 **Financial support:** Work supported by grants from the Italian Ministry of University (ex 60% to
4 MV and MP) and from un-restricted grants from Novartis Pharma to MV (FT75/08) and MP
5 (FT81/07).

6

7 **Acknowledgements:** We are grateful to Professors G. Bussolati and F. Ardissonne (University of
8 Turin) and to Professors G. Rindi and M. Rusca (University of Parma) for their helpful suggestions.

9

1 REFERENCES

2
3 Bjornsti MA & Houghton PJ 2004 The TOR pathway: a target for cancer therapy. *Nat Rev*
4 *Cancer* 4 335-348.

5 Campbell L, Jasani B, Edwards K, Gumbleton M & Griffiths DF 2008 Combined expression
6 of caveolin-1 and an activated AKT/mTOR pathway predicts reduced disease-free survival in
7 clinically confined renal cell carcinoma. *Br J Cancer* 98 931-940.

8 Cappia S, Righi L, Mirabelli D, Ceppi P, Bacillo E, Ardisson F, Molinaro L, Scagliotti GV
9 & Papotti M 2008 Prognostic role of osteopontin expression in malignant pleural mesothelioma. *Am*
10 *J Clin Pathol* 130 58-64.

11 Dancey JE 2006 Therapeutic targets: MTOR and related pathways. *Cancer Biol Ther* 5
12 1065-1073.

13 Duran I, Kortmansky J, Singh D, Hirte H, Kocha W, Goss G, Le L, Oza A, Nicklee T, Ho J
14 et al. 2006 A phase II clinical and pharmacodynamic study of temsirolimus in advanced
15 neuroendocrine carcinomas. *Br J Cancer* 95 1148-1154.

16 Duran I, Salazar R, Casanovas O, Arrazubi V, Vilar E, Siu LL, Yao J & Tabernero J 2007
17 New drug development in digestive neuroendocrine tumors. *Ann Oncol* 18 1307-1313.

18 Garcia-Yuste M, Matilla JM & Gonzalez-Aragoneses F 2008 Neuroendocrine tumors of the
19 lung. *Curr Opin Oncol* 20 148-154.

20 Grozinsky-Glasberg S, Franchi G, Teng M, Leontiou CA, Ribeiro de Oliveira A, Jr., Dalino
21 P, Salahuddin N, Korbonits M & Grossman AB 2008 Octreotide and the mTOR inhibitor RAD001
22 (everolimus) block proliferation and interact with the Akt-mTOR-p70S6K pathway in a neuro-
23 endocrine tumour cell Line. *Neuroendocrinology* 87 168-181.

24 Guertin DA & Sabatini DM 2007 Defining the role of mTOR in cancer. *Cancer Cell* 12 9-
25 22.

1 Heesom KJ, Gampel A, Mellor H & Denton RM 2001 Cell cycle-dependent
2 phosphorylation of the translational repressor eIF-4E binding protein-1 (4E-BP1). *Curr Biol* 11
3 1374-1379.

4 Herberger B, Puhalla H, Lehnert M, Wrba F, Novak S, Brandstetter A, Gruenberger B,
5 Gruenberger T, Pirker R & Filipits M 2007 Activated mammalian target of rapamycin is an adverse
6 prognostic factor in patients with biliary tract adenocarcinoma. *Clin Cancer Res* 13 4795-4799.

7 Huang WC, Xie Z, Konaka H, Sodek J, Zhau HE & Chung LW 2005 Human osteocalcin
8 and bone sialoprotein mediating osteomimicry of prostate cancer cells: role of cAMP-dependent
9 protein kinase A signaling pathway. *Cancer Res* 65 2303-2313.

10 Kulke MH 2007 New developments in the treatment of gastrointestinal neuroendocrine
11 tumors. *Curr Oncol Rep* 9 177-183.

12 Lam JS, Pantuck AJ, Belldegrun AS & Figlin RA 2007 Protein expression profiles in renal
13 cell carcinoma: staging, prognosis, and patient selection for clinical trials. *Clin Cancer Res* 13 703s-
14 708s.

15 Meric-Bernstam F & Gonzalez-Angulo AM 2009 Targeting the mTOR signaling network
16 for cancer therapy. *J Clin Oncol* 27 2278-2287.

17 Mita MM, Mita AC, Chu QS, Rowinsky EK, Fetterly GJ, Goldston M, Patnaik A, Mathews
18 L, Ricart AD, Mays T et al. 2008 Phase I trial of the novel mammalian target of rapamycin inhibitor
19 deforolimus (AP23573; MK-8669) administered intravenously daily for 5 days every 2 weeks to
20 patients with advanced malignancies. *J Clin Oncol* 26 361-367.

21 Moreno A, Akcakanat A, Munsell MF, Soni A, Yao JC & Meric-Bernstam F 2008
22 Antitumor activity of rapamycin and octreotide as single agents or in combination in
23 neuroendocrine tumors. *Endocr Relat Cancer* 15 257-266.

24 Noh WC, Kim YH, Kim MS, Koh JS, Kim HA, Moon NM & Paik NS 2008 Activation of
25 the mTOR signaling pathway in breast cancer and its correlation with the clinicopathologic
26 variables. *Breast Cancer Res Treat* 110 477-483.

1 Noske A, Lindenberg JL, Darb-Esfahani S, Weichert W, Buckendahl AC, Roske A, Sehouli
2 J, Dietel M & Denkert C 2008 Activation of mTOR in a subgroup of ovarian carcinomas:
3 correlation with p-eIF-4E and prognosis. *Oncol Rep* 20 1409-1417.

4 Pandya KJ, Dahlberg S, Hidalgo M, Cohen RB, Lee MW, Schiller JH & Johnson DH 2007
5 A randomized, phase II trial of two dose levels of temsirolimus (CCI-779) in patients with
6 extensive-stage small-cell lung cancer who have responding or stable disease after induction
7 chemotherapy: a trial of the Eastern Cooperative Oncology Group (E1500). *J Thorac Oncol* 2 1036-
8 1041.

9 Pantuck AJ, Seligson DB, Klatte T, Yu H, Leppert JT, Moore L, O'Toole T, Gibbons J,
10 Belldegrun AS & Figlin RA 2007 Prognostic relevance of the mTOR pathway in renal cell
11 carcinoma: implications for molecular patient selection for targeted therapy. *Cancer* 109 2257-
12 2267.

13 Pelosi G, Volante M, Papotti M, Sonzogni A, Masullo M & Viale G 2006 Peptide receptors
14 in neuroendocrine tumors of the lung as potential tools for radionuclide diagnosis and therapy. *Q J*
15 *Nucl Med Mol Imaging* 50 272-287.

16 Podsypanina K, Lee RT, Politis C, Hennessy I, Crane A, Puc J, Neshat M, Wang H, Yang L,
17 Gibbons J et al. 2001 An inhibitor of mTOR reduces neoplasia and normalizes p70/S6 kinase
18 activity in Pten^{+/-} mice. *Proc Natl Acad Sci U S A* 98 10320-10325.

19 Righi L, Volante M, Tavaglione V, Billè A, Daniele L, Angusti T, Inzani F, Pelosi G, Rindi
20 G & Papotti M 2009 Somatostatin Receptor tissue distribution in lung neuroendocrine tumours: a
21 clinicopathologic and immunohistochemical study of 218 “clinically aggressive” cases. *Annals of*
22 *Oncology* in press.

23 Shah T, Hochhauser D, Frow R, Quaglia A, Dhillon AP & Caplin ME 2006 Epidermal
24 growth factor receptor expression and activation in neuroendocrine tumours. *J Neuroendocrinol* 18
25 355-360.

1 Srirajaskanthan R, Toumpanakis C, Karpathakis A, Marelli L, Quigley AM, Dusmet M,
2 Meyer T & Caplin ME 2008 Surgical management and palliative treatment in bronchial
3 neuroendocrine tumours: A clinical study of 45 patients. *Lung Cancer*.

4 Theodoropoulou M, Zhang J, Laupheimer S, Paez-Pereda M, Erneux C, Florio T, Pagotto U
5 & Stalla GK 2006 Octreotide, a somatostatin analogue, mediates its antiproliferative action in
6 pituitary tumor cells by altering phosphatidylinositol 3-kinase signaling and inducing Zac1
7 expression. *Cancer Res* 66 1576-1582.

8 Travis WD, Brambilla E, Muller-Hermelink HK & Harris CC 2004 *Tumours of the Lung,
9 Pleura, Thymus and Heart*. Lyon: IARC Press.

10 Vignot S, Faivre S, Aguirre D & Raymond E 2005 mTOR-targeted therapy of cancer with
11 rapamycin derivatives. *Ann Oncol* 16 525-537.

12 von Wichert G, Jehle PM, Hoeflich A, Koschnick S, Dralle H, Wolf E, Wiedenmann B,
13 Boehm BO, Adler G & Seufferlein T 2000 Insulin-like growth factor-I is an autocrine regulator of
14 chromogranin A secretion and growth in human neuroendocrine tumor cells. *Cancer Res* 60 4573-
15 4581.

16 Wang L, Ignat A & Axiotis CA 2002 Differential expression of the PTEN tumor suppressor
17 protein in fetal and adult neuroendocrine tissues and tumors: progressive loss of PTEN expression
18 in poorly differentiated neuroendocrine neoplasms. *Appl Immunohistochem Mol Morphol* 10 139-
19 146.

20 Wang X, Li W, Parra JL, Beugnet A & Proud CG 2003 The C terminus of initiation factor
21 4E-binding protein 1 contains multiple regulatory features that influence its function and
22 phosphorylation. *Mol Cell Biol* 23 1546-1557.

23 Yao JC 2007 Neuroendocrine tumors. Molecular targeted therapy for carcinoid and islet-cell
24 carcinoma. *Best Pract Res Clin Endocrinol Metab* 21 163-172.

25 Yao JC, Phan AT, Chang DZ, Wolff RA, Hess K, Gupta S, Jacobs C, Mares JE, Landgraf
26 AN, Rashid A et al. 2008 Efficacy of RAD001 (everolimus) and octreotide LAR in advanced low-

1 to intermediate-grade neuroendocrine tumors: results of a phase II study. *J Clin Oncol* 26 4311-
2 4318.

3 Zitzmann K, De Toni EN, Brand S, Goke B, Meinecke J, Spottl G, Meyer HH &
4 Auernhammer CJ 2007 The novel mTOR inhibitor RAD001 (everolimus) induces antiproliferative
5 effects in human pancreatic neuroendocrine tumor cells. *Neuroendocrinology* 85 54-60.

6

1 **FIGURE LEGENDS**

2

3 **Figure 1.** Immunohistochemical distribution of p-mTOR, p-S6K and p-4EBP1 in lung NETs.

4 Upper panels illustrate an intense p-mTOR and p-S6K as well as a weak p-4EBP1 expression in a
5 case of TC mets as compared to a case of LCNEC (middle panels) showing the opposite features. In
6 lower panels the histograms of mTOR related molecules distribution are represented (with levels of
7 significance for overall differences in black, for LG as compared to HG tumors in red, and for
8 individual groups as compared to control TC at the top of each column; ns: not significant; *: $p<0.01$; **: $p<0.001$). Abbreviations: TC mets: typical carcinoids with lymph node metastases; AC:
9 atypical carcinoids; LCNEC: large cell neuroendocrine carcinoma; SCLC: small cell lung
10 carcinoma; LG tumors: low grade tumors, including typical carcinoids with metastases and atypical
11 carcinoids; HG tumors: high grade carcinomas, including large and small cell neuroendocrine
12 carcinomas.
13

14

15 **Figure 2:** Western blot analysis of 15 cases of lung NETs and 4 lung NET cell lines.

16 Abbreviations: TC: typical carcinoid; AC: atypical carcinoid; LCNEC: large cell neuroendocrine
17 carcinoma; SCLC: small cell lung carcinoma; LG: low grade; HG: high grade carcinomas.

1 **Table 1.** Clinicopathologic features of 218 aggressive pulmonary neuroendocrine tumors (Righi et
2 al, 2009).

	TC mets (#24) <i>No.a.</i>		AC (#73) <i>No.a.</i>		LCNEC (#60) <i>No.a.</i>		SCLC (#61) <i>No.a.</i>	
Sex	24		73		60		61	
M		12		42		53		49
F		12		31		7		12
Age (y)	24		73		60		61	
Range		15-78		11-77		35-87		44-84
Mean		48		55		64		65
Median		49		57		65		66
Primary tumour size (mm)	23		62		51		47	
≤10		1		6		2		0
11-29		14		24		16		15
≥30		8		32		33		32
Mean		25		32		42		38
Ki67 (%)	18		49		39		44	
Mean		3		16		70		76
Range		0,3-8		1-70		30-90		40-95
Nodal status	23		61		49		57	
N0		0		32		30		22
N1		16		16		11		14
N2-3		7		13		8		21
Stage	23		57		50		51	
1A-1B		0		13-17		9-14		9-11
2A-2B		9-6		6-8		1-12		3-9
3A-3B		8-0		9-4		7-3		15-2
4		0		0		4		2
Follow-up (mos)	24		72		58		61	
Follow up time:								
range		2-175		1-215		1-214		1-120
mean		47		57		41		27
Mean OS		<i>n.r</i>		122		30		23
Disease status	24		72		58		61	
NED/DOC		22		47		20		21
AWD		2		5		0		0
DOD		0		20		38		40
Site of distant metastases		Liv: 1 Lu: 1		Adr: 1 BM: 1 Bo: 3 CNS: 1 Liv: 5 Lu: 1 Med: 2 Ov:1 Pc:1 Thy:1		Bo: 4 ChW: 1 CNS: 1 Liv: 3 Lu: 3		Adr: 1 AxLN:1 Bo: 6 ChW: 1 CNS: 7 Liv: 9 Lu: 6 Med: 3

1 Abbreviations: TC mets: typical carcinoid with metastases; AC: atypical carcinoid; LCNEC: large
2 cell neuroendocrine carcinoma; SCLC: small cell lung carcinoma; No.a= number of available
3 cases; M: male; F: female; RUL: right upper lobe; RML: right medium lobe; RIL: right inferior
4 lobe; LUL: left upper lobe; LIL: left inferior lobe; n.a= not applicable; mos= months; NED: not
5 evidence of disease; DOC: death of other causes; AWD: alive with disease; DOD: death of disease;
6 OS: overall survival; nr: not reached; Adr: adrenal gland; AxLN: axillary lymph node; BM: bone
7 marrow; Bo: bone; ChW: chest wall; CNS: central nervous system; Liv: liver; Lu: lung; Med:
8 mediastinum; Ov: ovary; Pc: pancreas; Thy: thyroid.
9
10

Table 2. Distribution of the p-mTOR, p-S6K and p-4EBP1 expression levels according to clinical and pathological variables in 218 aggressive pulmonary neuroendocrine tumors.

	p-mTOR (mean H-s)	<i>p</i>	p-S6K (mean H-s)	<i>p</i>	p-4EBP1 (mean H-s)	<i>p</i>
<u>Size (mm)</u>						
LG tumors (#97)						
≤30	68.5	0.204	63.6	0.006	87.2	0.06
>30	56.3		29.7		52.8	
HG carcinomas (#121)						
≤30	26.5	0.53	33.7	0.22	139.3	0.008
>30	23.1		19.3		95.8	
<u>Ki-67*</u>						
TCmets (#18)						
≤2	71.5	0.89	96	0.89	74	0.63
>2	72.5		96.3		107.5	
AC (#49)						
≤10	65.7	0.2	40	0.64	72.8	0.19
>10	30.2		29.5		52.6	
HG carcinomas (#83)						
≤75	13.7	0.59	24.9	0.23	102.5	0.36
>75	15.1		28.5		118.3	
<u>Nodal status</u>						
AC (#61)						
N0	81.2	0.016	48.44	0.09	77.0	0.33
N+	33.4		23.45		53.8	
HG carcinomas (#106)						
N0	25.4	0.62	27.8	0.25	112.8	0.97
N+	17.4		19.7		114.8	
<u>Clinical Stage (TNM 2002)</u>						
LG tumors (#96)						
Stages 1-2	62.5	0.80	44.6	0.75	64.8	0.96
Stages 3-4	61.2		46.7		64.3	
HG carcinomas (#101)						
Stages 1-2	21.3	0.29	23.8	0.82	115.7	0.89
Stages 3-4	24.1		21.7		114.2	
<u>Vital status</u>						
LG tumors (#96)						
NED/DOC	71.9	0.005	53.6	0.06	75	0.96
AWD/DOD	31		40		83	
HG carcinomas (#119)						
NED/DOC	21.7	0.89	28.7	0.49	122.6	0.48
AWD/DOD	21.9		24.9		111.8	

Mean Survival (months)						
LG tumors (#96)						
low	nr	0.63	104	0.152	nr	0.81
high	122		nr		122	
HG carcinomas (#119)						
low	25	0.44	34	0.258	28	0.63
high	28		23		27	

1 **Abbreviations:** H-s: H-score; TC mets: typical carcinoids with metastases; AC: atypical carcinoids;

2 LG tumors: low grade tumors, including typical carcinoids with metastases and atypical carcinoids;

3 HG carcinomas: high grade carcinomas, including large and small cell neuroendocrine carcinomas;

4 *: cut off values of Ki-67 correspond to medians in each group; NED: not evidence of disease;

5 DOC: death for other causes; AWD: alive with disease; DOD: death of disease; nr: not reached.

6

Table 3. Correlation of p-mTOR, p-S6K and 4EBP-1 with somatostatin receptors in 218 pulmonary neuroendocrine tumors.

	p-mTOR	p-S6K	p-4EBP1
p-mTOR	-	p<0.0001 <i>r</i> =0.458	p=0.0074 <i>r</i> =0.181
p-S6K	-	-	p<0.0001 <i>r</i> =0.312
SSTR-2A	p<0.0001 <i>r</i> =0.271	p=0.046 <i>r</i> =0.135	p=0.7 <i>r</i> =-0.023
SSTR-3	p=0.034 <i>r</i> =0.271	p=0.9 <i>r</i> =-0.069	p=0.9 <i>r</i> =0.016

Abbreviations: SSTR: somatostatin receptor.

- 1
- 2
- 3
- 4

p-4EBP1



- 1
- 2
- 3
- 4

2

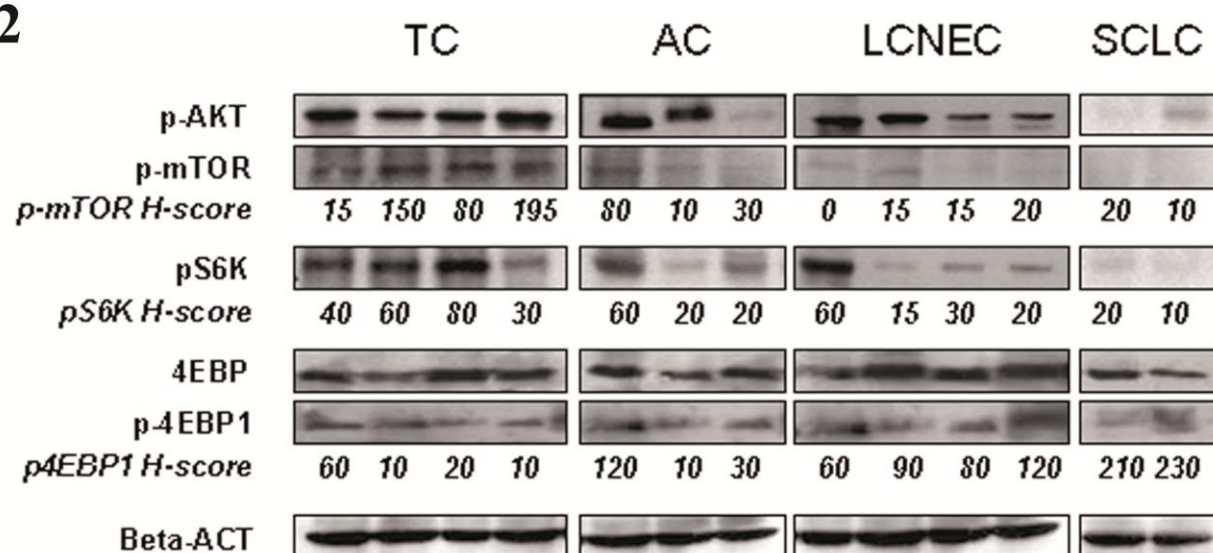

Figure 2

3



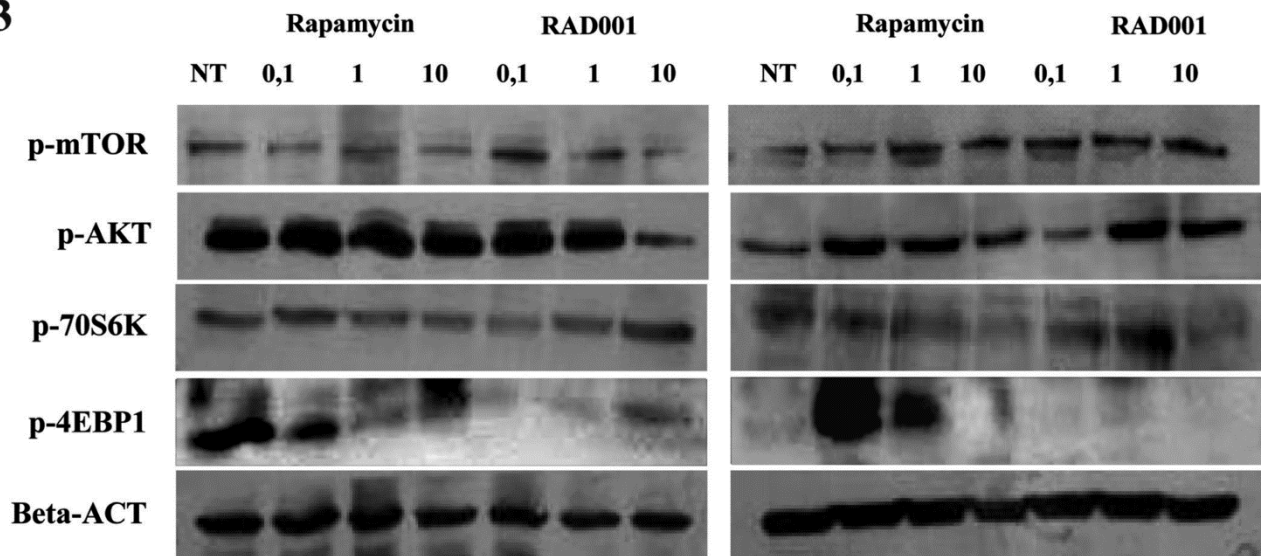

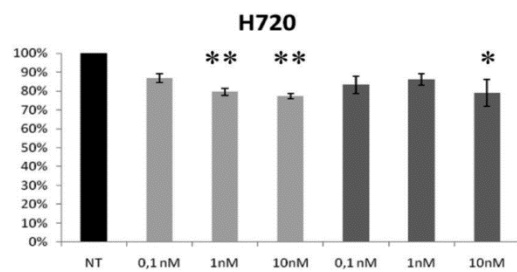

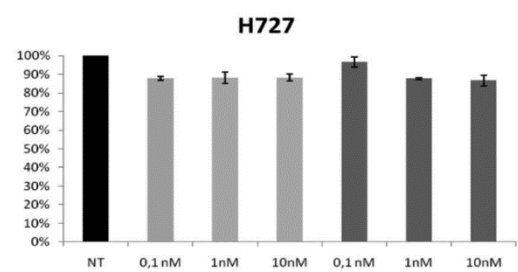

1

2 **Figure 3**