CLINICAL RESEARCH

A Three-step Etch-and-Rinse vs a Universal Adhesive in Nanohybrid Composite Anterior Restorations: A Retrospective Clinical Evaluation

Allegra Comba^a / Andrea Baldi^b / Massimo Carossa^c / Gaetano Paolone^d / Ilaria Stura^e / Giuseppe Migliaretti^f / Nicola Scotti^g

Purpose: To retrospectively evaluate the clinical behavior of direct anterior composite restorations performed with a universal adhesive or with a three-step etch-and-rinse (E&R) adhesive.

Material and Methods: Patients were randomly treated with a three-step E&R adhesive (Optibond FL, Kerr) or a universal adhesive (Clearfil Universal Bond Quick, Kuraray Noritake) applied in E&R mode. All restorations were performed with a nanohybrid composite (ClearFil Majesty ES-2, Kuraray Noritake) by the same experienced operator. Two calibrated examiners evaluated the restorations using a dental mirror and explorer, in accordance with modified United States Public Health Service (USPHS) procedures. Clinical events were registered and classified as either failure (F), survival (SR), or success (S).

Results: 168 restorations were evaluated in 90 patients with an average follow-up period of 37.9 (\pm 22.9) months. A total of 132 restorations were performed on vital teeth, and 36 were performed on endodontically treated teeth (ETT). A total of 128 Class-IV and 40 Class-III restorations were performed. In 89 restorations, a three-step E&R adhesive was applied (14 Class-III and 75 Class-IV), while in 79, a universal adhesive was used (26 Class-III and 53 Class-IV, p=0.0091). A Cox regression analysis was performed (p<0.05) to analyze which factors were involved in the failure of the restorations, considering failure (F) as restorations that needed re-intervention at the follow-up period of 37.9 (\pm 22.9) months. No statistically significant differences were observed when considering parameters directly involved with the adhesives tested. End-odontically treated teeth were more prone to fractures (p=0.0006) compared to vital teeth. Restorations made with universal adhesives failed by fracturing significantly more frequently (p=0.0234), while restorations made on endodontically treated teeth had a significantly worse outcome (p=0.0001). Restorations made on canines also failed significantly more frequently (HR=3.8, 95% CI = 1.4–10.1, p=0.0062).

Conclusions: Based on the obtained results, both the universal adhesive and the three-step E&R adhesive proved to be good treatment choices for direct anterior restorations after 37.9 (±22.9) months of follow-up. Tooth vitality seems fundamental for the prognosis of a direct anterior composite restoration over time.

Keywords: anterior teeth, Class-IV, direct restoration, etch-and-rinse, universal adhesive.

J Adhes Dent 2023; 25: 87–98. doi: 10.3290/j.jad.b4043039 Submitted for publication: 25.12.22; accepted for publication: 06.03.23

Considering posterior teeth, several studies have evaluated the longevity and compared the properties of direct nanofilled-composite restorations.¹⁰ In 2015, Beck et al² published a meta-analysis with a follow-up period of 19 years, observing that the main short-term causes of failure were fractures of the

restorations, secondary caries, and marginal gaps, while in the long-term assessment, material fracture and secondary caries were similarly distributed. Similar conclusions were reported by Alvanforoush et al¹ in a recently published study. Regarding anterior teeth, Heinze et al²² published a meta-analysis on the

- ^a Assistant Professor, Department of Surgical Sciences, Dental School, University of Turin, Turin, Italy. Wrote the manuscript.
- ^b PhD Student, Department of Surgical Sciences, Dental School, University of Turin, Turin, Italy. Patient recall management and evaluation.
- ^c PhD, Clinical Tutor, Department of Surgical Sciences, Dental School, University of Turin, Turin, Italy. Revised the manuscript.
- ^d PhD, Department of Dentistry, IRCCS San Raffaele Hospital and Dental School, Vita Salute University, Milan, Italy. Revised the manuscript.
- ^e Research Fellow, Department of Neurosciences "Rita Levi Montalcini", University of Turin, Turin, Italy. Statistical analysis.
- ^f Associate Professor, Department of Public Health and Pediatric Sciences, University of Turin, Turin, Italy. Statistical analysis.
- ⁹ Associate Professor, Department of Surgical Sciences, Dental School, University of Turin, Turin, Italy. Coordinator of the research project and patient treatment.

Correspondence: Prof. Nicola Scotti, Via Nizza 230, 10126, Turin, Italy. Tel: +39-340-2861799; e-mail: nicola.scotti@unito.it

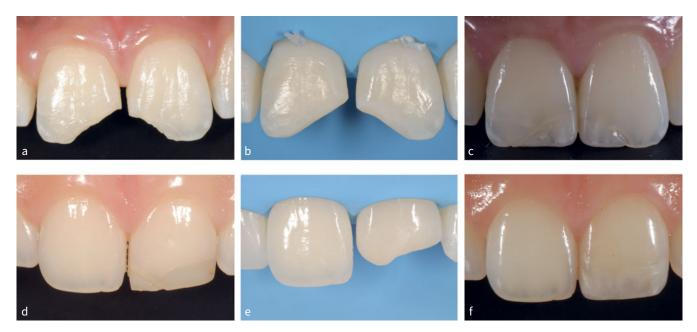

Fig 1 Example of clinical cases selected for the retrospective study (follow-up period of 58.7 months) with failure and survival of the restorations placed: a) initial pre-operative view; b) intra-operative view of the prepared cavity; c) failure of the restoration at 58.7 months with fracture of the composite material; d) initial pre-operative view; e) intra-operative picture of the prepared cavity; f) survival of the restoration at 42.1 months with marginal discoloration, surface roughness and color match.

efficacy of composite resin restorations, observing a mean overall success rate (without replacement) of 95% for Class-III and 90% for Class-IV restorations after 10 years. However, the long-term success of anterior direct restorations is influenced by several factors, such as restoration form, shade selection, marginal integrity, and surface texture. These factors are very important in the esthetic appearance and the medium- to longterm outcome of an anterior tooth restored with a composite.³⁶ Indeed, Demarco et al¹¹ pointed out that tooth/restoration fractures were the most common reason for anterior composite restoration failure, while esthetic failure was more frequent when restorations were essentially placed for esthetic reasons. However, Lambert²⁸ observed that the use of direct composite resin restorations offers the dentist the easiest and most economical way to create an esthetic change in the smiles of teenagers and young adults, with conservative and functional restorations that present excellent longevity.

The spread and success of resin composites, even in anterior teeth, are inextricably linked to the development of increasingly effective adhesives. The interaction between adhesives and dental substrates is based on two different modes: etch-andrinse (E&R) and self-etch (SE).⁴⁹ In E&R adhesives,³⁷ both enamel and dentin are conditioned with 35%–37% phosphoric acid in a dedicated step before applying the primer, and the bonding resin is applied separately (three steps) or as a single-bottle formulation (two steps). From a clinical point of view, three-step E&R adhesives demonstrate better performance in-vitro and in-vivo than do two-step adhesives.^{13,23} On the other hand, with SE adhesives, a dedicated etching step of both enamel and dentin is not required before the application of the self-etching primer

and the adhesive resin, which can be provided separately (two steps) or together in a single bottle (one step).^{45,50} However, selective etching of the enamel for 15 s has proven to be clinically successful in providing better long-term enamel bonding stability, and is usually recommended.³⁹

A recent development in adhesive science is represented by universal adhesives, a single-bottle solution that can be used in both E&R and SE modes.⁴³ As mentioned above, several studies suggested the use of phosphoric acid on enamel margins for 10-15 s to achieve better long-term clinical results in terms of marginal integrity and prevention of marginal discoloration.^{21,33,52} Universal adhesives can be optionally applied with phosphoric acid in the entire cavity due to the intrinsic acidity of interacting with the hard tissues of teeth without etching. When used in SE mode, ie, without dentin etching, the different functional monomers of universal adhesives establish a very stable chemical bond with the calcium and phosphate ions of the hydroxyapatite. However, the strong micromechanical interlocking is partially lost, which is fundamental when universal adhesives are employed in E&R mode. Therefore, with dentin pre-etching, the adhesive solution can infiltrate the exposed collagen-fiber network, thus establishing micromechanical interlocking. This one-bottle approach to treating dental tissues undoubtedly simplifies adhesive procedures. However, due to their recent introduction, studies of their applications in the treatment of direct anterior and posterior restorations are still few and lack sufficient follow-up periods to establish their effectiveness.⁴ Longer follow-up studies are limited to the treatment of non-carious cervical lesions (NCCL).14,32,41

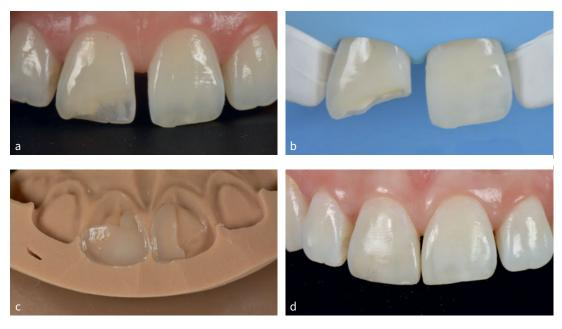

Fig 2 Example of a clinical case selected for the retrospective study (follow-up period of 36.3 months) rated as successful: a) initial pre-operative view of the initial case before treatment; b) intra-operative view of the prepared cavity; c) silicon index for palatal wall reconstruction; d) success of the restoration at 36.3 months.

Another fundamental parameter to take into consideration before proceeding with restoration is tooth vitality. Endodontically treated teeth (ETT) present several mechanical alterations, such as greater fragility, mainly due to the loss of tooth structure.^{25,27,40}

Furthermore, anterior teeth are subjected to high extraaxial forces during protrusion and lateral movements, making them more susceptible to biomechanical failure. However, modern minimally invasive dentistry has progessed to more conservative techniques, and direct restorations have been proposed to restore ETT given sufficient healthy dental hard tissue and cervical enamel.^{30,42} The advantages of conservative preparations include the reinforcement of residual dental tissues, reparability, and good esthetics at low costs. In 2013, Paolone et al³⁵ analyzed several clinical cases involving restoration of anterior ETT and concluded that direct restorations could lead to successful results. Similar conclusions were drawn by Von Stein-Lausnitz et al,⁵¹ who demonstrated how Class-III cavities might be successfully restored with direct composite restorations.

To the best of our knowledge, despite the widespread use of composite materials in the anterior area, there is a paucity of long-term clinical studies regarding their use in combination with different adhesives. Therefore, the aim of the present retrospective evaluation was to compare the clinical performance of direct Class-III and IV composite restorations applied with a universal adhesive.

The null hypotheses tested were that there are no significant differences in terms of clinical performance between 1. universal and three-step adhesives applied in E&R mode and 2. ETT and vital teeth.

MATERIALS AND METHODS

Study Characteristics, Participants, and Design

This retrospective clinical study was conducted at the Department of Cariology and Operative Dentistry, University of Turin. All patients who received direct anterior restorations in the anterior maxillary teeth by the last author were selected for this retrospective analysis. All patients were contacted by telephone or mail. Those patients who were able to participate in the study signed a written informed consent form prior to the start of the clinical evaluation. This retrospective protocol was conducted in accordance with the recommendations of the Declaration of Helsinki, as revised in Fortaleza, Brazil and adopted on 19th October 2013, for investigations with human subjects. The ethics committee of CIR Dental School – Lingotto (University of Turin) approved the study protocol (DS_00093_2018).

Sample Size Estimation

Considering a minimum success of 89% and a significant difference of 11%, the a priori sample size of 90 patients per group was chosen to reach a power of 81%.²⁶ The calculation was done by SAS Statistics Software v. 9.4 (Cary, NC, USA).

Inclusion and Exclusion Criteria

For this retrospective clinical evaluation, patients meeting the following inclusion criteria were recruited: no systemic disease, age between 14 and 40 years, good oral hygiene (fullmouth plaque score < 20%), no active periodontal or pulpal disease, occlusal stability, and maxillary, mandibular, and canine restorative treatment performed for different reasons

Table 1	Number of cases (N) considered as failed (F) and
survived	(SR) for the different groups and subgroups

			Vital teeth (N = 14)
		Class III (N = 14)	F = 0 SR = 2
		F = 0 SR = 2	ETT (N = 0)
	E&R three-step (N = 89)		F = 0 SR = 0
	F = 2 SR = 15		Vital teeth (N = 58)
		Class IV (N = 75)	F =1 SR = 10
		F = 2 SR = 13	ETT (N = 17)
al			F = 1 SR =3
restorations N = 168			Vital teeth (N= 21)
		Class III (N = 26)	F = 1 SR = 4
		F = 1 SR = 6	ETT (N = 5)
	Universal (N = 79)		F = 0 SR = 2
	F = 4 SR = 6		Vital teeth (N = 39)
		Class IV (N = 53)	F = 1 SR = 7
		F = 3 SR = 10	ETT (N = 14)
			F = 3 SR = 2

(primary and secondary caries, trauma, esthetics, and fractures).

Exclusion criteria were systemic disease, uncontrolled parafunction, reduced dimension of vertical occlusion, insufficient oral hygiene leading to multiple caries, periodontal and gingival disease, and absence of antagonist teeth. All selected restorations were performed with the same nanohybrid composite (Clearfil Majesty ES-2, Kuraray Noritake; Tokyo, Japan) by the same experienced operator. With regard to the adhesive approach, patients were randomly treated with a three-step E&R adhesive (Optibond FL, Kerr; Orange, USA) or a universal adhesive (Clearfil Universal Bond Quick, Kuraray, Tokyo, Japan) applied in E&R mode.

Restorative Procedure

Patients with the above-mentioned parameters underwent an oral hygiene session for plaque and calculus removal. Diagnostic models were obtained by taking maxillary and mandibular impressions, and a wax-up was then made to create a silicone guide for clinical procedures.

All restorations were performed following a standardized procedure according to the manufacturer's instructions: color selection through a personalized shade guide, rubber-dam placement to isolate the anterior region, tooth-surface cleaning using pumice, cavity preparation after removal of any carious tissue, and beveling of buccal enamel margins with extrafine-grit diamond burs.

The patients were randomly divided into two groups based on the adhesive approach used:

- Group 1: Three-step E&R (Optibond FL, Kerr). 30-40 s etching with 37% phosphoric acid on enamel and 10-15 s on dentin, generous water rinsing for 30 s followed by drying, primer application and evaporation, application of bonding resin, and 20- to 40-s light curing with a polywave LED unit according to the number of restorations performed (Valo, Ultradent; South Jordan, UT, USA).
- Group 2: Universal adhesive in E&R mode (Clearfil Universal Bond Quick, Kuraray). 10-15 s etching with 37% phosphoric acid on enamel and dentin, generous water rinsing for 30 s followed by drying, application of bonding resin for 15-20 s, and 20- to 40-s light curing with a polywave LED unit according to the number of restorations performed (Valo, Ultradent).

Restorations were performed as follows: composite layering using a silicon index and a transparent silicon matrix with a natural layering technique, applying a hydrophobic coating and 20-s light curing, contouring and finishing with a flame coarse- to fine-grit diamond bur (8859.314.014. 8368.204.023 Komet, Gebr Brasseler; Lemgo, Germany) and abrasive disks with decreasing grain size (Sof-Lex 3M Oral Care; St Paul, MN, USA) in a low-speed handpiece, removing rubber-dam, polishing and finishing procedures with an auto-polishing brush and felt disks. After completing restoration placement, patients were informed about oral hygiene measures for cleaning the new restorations with a toothbrush and dental floss. After one week, a chromatic evaluation was performed to check the final esthetic result, and any necessary shade corrections were performed. Intraoral photographs were then taken to support further evaluation at baseline and at each control appointment.

Evaluation Procedure

The restorations were evaluated between February and July 2019 by two blinded, calibrated examiners using a dental mirror and explorer in accordance with the modified USPHS criteria, as first described by Cvar and Ryge,⁸ adapted by Wilson et al,⁵⁴ and further revised by Lempel et al.²⁹ The dentists were trained and calibrated before the start of the evaluation. Cohen's kappa statistic was used to calculate observer agreement. This study found excellent intraobserver (kappa values of 0.78 and 0.80) and interobserver (kappa value of 0.80) agreement.

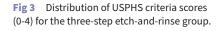

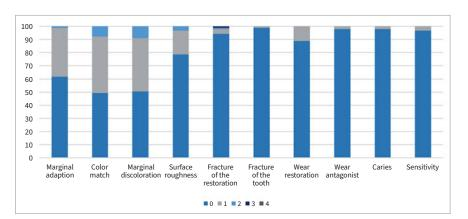

100 90 80 70 60 50 40 30 20 10 0 Marginal adaption Marginal Surface discoloration roughness Wear Wear restoration antagonist Color Fracture Fracture Caries Sensitivity match of the of the restoration tooth ■0 ■1 ■2 **■**3 **■**4

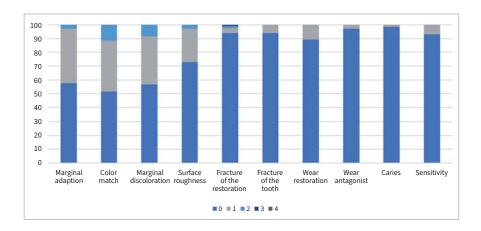

Fig 4 Distribution of USPHS criteria scores (0-4) for the universal adhesive in etch-and-rinse mode group.

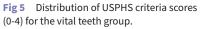

Definition of Clinical Event

Failure (F) was registered when the restoration was deeply infiltrated, fractured, or lost, making repair impossible. Survival (SR) was registered when reparable, less damaging events occurred, such as minor composite fractures, chipping, small marginal gaps, or color/surface deterioration (Figs 1 and 2). In such cases, restorations were repaired with additional composite after sandblasting the surface with 50-µm alumina oxide and application of silane and adhesive, or the surface was re-finished to recreate texture or re-polished. The type of unfavorable event was registered in the patients' record. Restorations with no failure or unfavorable events were classified as successful (S).

Statistical Analysis

Descriptive statistics were performed, and categorical variables were compared between the groups using the chi-squared test to estimate the association between vital and non-vital teeth as well as the three-step E&R adhesive and the universal adhesive employed in E&R mode. The level of significance was 5% (p<0.05), and the data were analyzed with SAS 9.4 software.

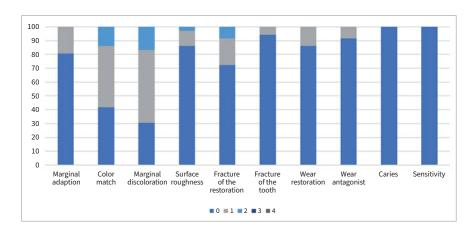

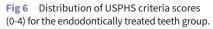

Fig 7 Distribution of USPHS criteria scores (0-4) for the class III cavity group.

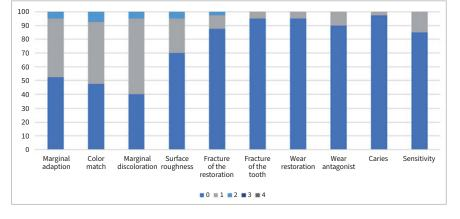

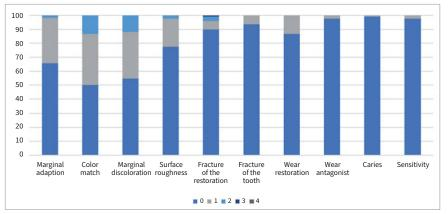

Fig 8 Distribution of USPHS criteria scores (0-4) for the class IV cavity group.

Restoration characteristics, including the number of unacceptable restorations, failures, and complications, were described with descriptive statistics using percentages of the overall number of samples. To understand which factors were involved in the failure of restorations, Cox regression analysis was performed. The variables considered were the adhesive employed, tooth element, type of restoration, and vitality of the tooth. The results are expressed as a hazard ratio (HR) with their associated 95% CI and p-values. The analysis was performed considering both single-tooth elements and patients. Moreover, Kaplan-Meier curves were plotted to graphically show the differences of each variable in the survival of the restoration. Log-rank test results between groups were reported. Statistical significance was set at p < 0.05.

RESULTS

In total, 168 restorations were evaluated in 90 patients (mean age 28.6±11.8 years; 38 male and 52 female) with an average

Table 2 Number and percentage of failures for the two adhesive systems by USPHS criteria

	E&R three-step N (%)	Universal N (%)	p-value
Failure in marginal adaptation	1 (1.12)	3 (3.8)	0.2565
Failure in color matching	7 (7.87)	13 (16.46)	0.0861
Failure in marginal discoloration	8 (8.99)	9 (11.39)	0.6061
Failure in surface roughness	3 (3.37)	2 (2.53)	0.7494
Fracture restoration	5 (5.62)	13 (16.46)	0.0234
Fracture tooth	0 (0)	0 (0)	-
Failure in wear restoration	10 (11.24)	9 (11.39)	0.9745
Failure in wear antagonist	2 (2.25)	5 (6.33)	0.1863
Caries	2 (2.25)	0 (0)	0.1801
Postoperative sensitivity	0 (0)	0 (0)	-

follow-up period of 37.9 (\pm 22.9) months. A total of 132 restorations were performed on vital teeth, and 36 were performed on ETT. A total of 128 Class-IV and 40 Class-III restorations were performed. In 89 restorations, a three-step E&R adhesive was applied (14 Class-III and 75 Class-IV), while 79 were placed with a universal adhesive (26 Class-III and 53 Class-IV). That is, 32.9% of the Class-III restorations were performed with the E&R adhesive, but 15.7% of them with a universal adhesive; this represents a statistically significant difference (p=0.0091).

Table 1 shows the collected data and the number of failures and survivals of restorations in the different groups and subgroups. Figures 3 to 9 present the qualitative evaluation at follow-up using USPHS criteria for those restorations still in situ in three-step E&R groups (Fig 3), for the universal adhesive in the E&R group (Fig 4), vital teeth (Fig 5), ETT (Fig 6), Class-III cavities (Fig 7), and Class-IV cavities. A general successful result was observed for all groups. Restoration debonding – classified as absolute failure – was recorded in 1.1% of the cases in the three-step E&R group, in 0.8% of the cases in the vital teeth group, and 0.8% of the cases in the Class-IV cavity group.

In Table 2, the details of the failures are shown. Marginal adaptation (p=0.2565), color matching (p=0.0861), marginal discoloration (p=0.6061), surface roughness (p=0.7494), wear of restoration (p=0.9745), and wear of antagonist (p=0.1863) showed no differences between the three-step E&R and universal adhesives.

Restorations placed with universal adhesives showed significantly more failures by fracture of the restoration (p=0.0234). Marginal adaptation never occurred in Class-IV cavities (p=0.0199), while in Class-III, there were more failures due to wear of the antagonist (p=0.0206). No statistical differences were noticed considering caries (p=0.1801) and postoperative sensitivity.

To understand which factors were involved in the failure of restorations in three years, a Cox regression analysis was performed. The adhesive employed (universal vs E&R, HR=2.8, 1.0–8.2 95% CI, p=0.0495) and endodontic treatment (yes vs no, HR=5.2, 2.0–13.4 95% CI, p=0.0006) are statistically signifi-

cant in the model, while tooth element (p=0.2922) and vitality of the tooth (p=0.2805) were not found to be factors leading to fracture of the restoration.

The best performance during the follow-up of the E&R adhesive can also be seen in the Kaplan-Meier plot in Fig9a, where the "universal" curve is significantly lower than the E&R curve (p=0.0377). In Fig9b, the trend of the different classes is shown: no statistically significant difference was recorded between Class-III and Class-IV (p=0.2666). Figure 9c shows that patients who had undergone endodontic treatment had a significantly worse outcome (p=0.0001). No statistically significant differences were evident between tooth elements (p=0.49; Fig9d).

The same Cox model was used considering a failure of at least one of the outcomes as an event (Table 3). The only significant factor was tooth type: restorations of canines failed more frequently (HR=3.8, 95% CI 1.4–10.1, p=0.0062). However, it should be noted that there were relatively few canines.

DISCUSSION

The first aim of the present study was to analyze the clinical longevity of direct composite restorations to restore Class-III and Class-IV cavities with a three-step E&R or universal adhesive employed using an E&R protocol. A general successful result was observed for both adhesives tested after a mean follow-up period of 37.9 (\pm 22.9) months, despite the fact that composite restorations made with universal adhesives showed significantly more failures due to fracture (16.46%, p=0.0234) compared to the three-step E&R adhesive (5.62%). Therefore, the first null hypothesis was accepted, since composite fracture is an event that could not be directly related to the adhesive. Different factors can be implicated in the fracture of anterior restorations, such as masticatory load and incisal stress¹² (especially in Class-IV restorations), parafunctional activity,³¹ and the thickness of the restoration.^{7,17} The results of the present

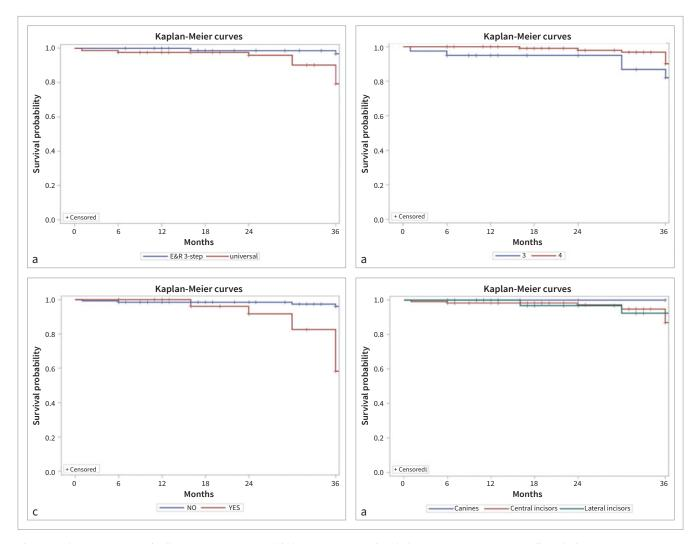

Fig 9 Kaplan-Meier curves: a) adhesive types, p=0.0377; b) classes, p=0.2666; c) endodontic treatment, p=0.0001; d) tooth element, p=0.4900.

study suggest that anterior restorations placed using a universal adhesive in E&R mode seem to be more prone to fracture over time. However, as previously mentioned, this result should be interpreted with caution. The adhesive does not directly affect the partial fracture of a composite restoration; rather, it may be involved with marginal discoloration, secondary caries, post-operative sensitivity, marginal fracture, or debonding. However, all restoration fractures observed in the universal adhesive group (16.46%) consisted of composite chipping, which did not require composite replacement, and were therefore were classified as SR. On the other hand, the absolute number of restoration fractures in the three-step E&R group was lower (5.62%), but one restoration debonding was observed. Nonetheless, no statistical differences were observed when considering parameters directly involved with the adhesives tested, such as marginal adaptation, marginal discoloration, or post-operative sensitivity, which showed similar clinical performances.

and ical factor, together with mechanical factors such as occlusal load and expansion and contraction stress due to thermal changes,²⁰ may influence the long-term mechanical behavior of the composite. All of this can explain how simplified adhesives can ensure better clinical performance when used in anterior tooth restorations, where the amount of exposed dentin and occlusal loads are lower than in posterior teeth. To date, the ability of an enamel-dentin adhesive to seal the dentin is one of key variables influencing the service life of a

One of the weaknesses inherent in the older simplified ad-

hesives, such as two-step E&R or one-step SE, which may influ-

ence the clinical success of a composite restoration over the

years was the incorporation of hydrophilic and acidic resin

monomers.⁴⁸ The presence of hydrophilic resin is correlated

with an increase in permeability to fluid movements and, con-

sequently, to an increase in water sorption, which can lead to

nanoleakage.^{46,47} Water sorption also leads to a decrease in the

elastic module and a reduction in bond strength.²⁴ This chem-

 Table 3
 Cox models HR estimation from Cox regression model with 95 % CI and p-values

	Failure in fracture restoration	
Parameter	HR (95%CI)	P value
Adhesive: Universal vs E&R	2.884 (1.002-8.297)	0.0495
Class: III vs IV	1.808 (0.617–5.299)	0.2805
Endodontic treatment: yes vs no	5.204 (2.02–13.403)	0.0006
Canines vs lateral	_	0.9934
Central vs lateral	2.206 (0.506-9.611)	0.2922
	Any failure	
Parameter	HR (95%CI)	p-value
Adhesive: Universal vs e&r	1.101 (0.771–1.571)	0.597
Class: III vs IV	1.363 (0.913–2.034)	0.1294
Endodontic treatment: yes vs no	1.478 (0.979–2.23)	0.063
Canines vs lateral	3.852 (1.466–10.12)	0.0062
Central vs lateral	0.9 (0.597-1.358)	0.6172

restoration in the oral cavity. Nevertheless, different adhesives may influence the thickness and homogeneity of the hybrid layer, which are directly correlated with bond stability.³ Concerning universal adhesives, Fujiwara et al¹⁹ investigated in vitro the effect of the number of adhesive layer applications on the mechanical properties of the hybrid layer and concluded that double-layer application of universal adhesives may enhance both initial and long-term bond stability.

The second aim of the present study was to investigate differences in clinical performance between vital and non-vital teeth. The results show that ETT were more prone to fractures (p=0.0006); thus, the second null hypothesis was rejected. However, it must be borne in mind that the two groups contained different numbers of teeth (vital teeth n=132, ETT n=36), so that any conclusions must be made with caution. Consequently, further studies are required to validate the present result. In the case of an ETT, the treatment protocol may be influenced by the amount of residual dental structure.¹⁵ Among different treatment options, such as full crown⁴⁴ or indirect restoration,¹⁶ direct restorations represent the most conservative approach, maximizing the preservation of sound tooth tissue.

On the other hand, the remaining tooth structure after cavity debridement is a key factor in the stress resistance of ETT in anterior and posterior teeth. As shown in a recent study, the loss of one or two marginal ridges, which represent the anatomical portion in anterior teeth which resists transversal loads, is immediately correlated with an increased interfacial gap, the first step of mechanical degradation that could lead to tooth fracture.⁶ Therefore, since all non-vital teeth treated in the present study presented a large amount of sound tooth structure, a direct approach was followed, as in several other studies (ETT).^{27,42} However, the obtained data showed that having an ETT may be an important risk factor for the longevity of a direct anterior restoration. This is supported by Coelhode-Souza et al,⁵ who report that direct anterior veneers on ETT have double the risk of failure compared to vital teeth.

The literature contains many in-vitro studies on the application of universal adhesives,^{34,38,53} while long-term in-vivo trials are still relatively rare, particularly for anterior teeth. To the authors' knowledge, no other studies have compared these two adhesives in direct anterior restorations. Currently, data available from previous studies is limited to the treatment of posterior teeth and NCCL. In 2019, Carvalho et al⁴ investigated the influence of different application protocols (E&R and SE) of universal adhesives in the treatment of Class-I and Class-II direct restorations over a follow-up period of 15.8±2.7 months, showing no influence of the application protocols on the clinical behavior of composite restorations. More recently, Yazici et al⁵⁵ showed that after 48 months of follow-up, the E&R approach with a universal adhesive appeared to be advantageous in terms of marginal discoloration, while other authors found that the SE approach with the same bonding system did not negatively affect clinical success when employed with bulk-fill resin restorations. In 2020, Matos et al¹⁴ showed better clinical behavior after five years of follow-up of a universal adhesive when applied in E&R mode instead of an SE strategy in the treatment of NCCL. This was in agreement with other studies that evaluated other universal adhesives but reached the same conclusion.9,18

CONCLUSION

This retrospective clinical evaluation showed that both universal and three-step E&R adhesives used for direct composite restorations on anterior teeth are a good approach in the mid term. Furthermore, tooth vitality seems to be fundamental for a good longer-term prognosis of direct composite restorations in anterior teeth. Nevertheless, in terms of composite failures and the survival rate of restorations, long-term follow-ups are still necessary to confirm the advantages of universal adhesives over multistep adhesives.

REFERENCES

- Alvanforoush N, Palamara J, Wong RH, Burrow MF. Comparison between published clinical success of direct resin composite restorations in vital posterior teeth in 1995–2005 and 2006–2016 periods. Aust Dent J 2017;62:1–14.
- Beck F, Lettner S, Graf A, Bitriol B, Dumitrescu N, Bauer P, Moritz A, Schedle A. Survival of direct resin restorations in posterior teeth within a 19-year period (1996–2015): A meta-analysis of prospective studies. Dent Mater 2015; 31:958–985.
- Breschi L, Mazzoni A, Ruggeri A, Cadenaro M, Di Lenarda R, De Stefano Dorigo E. Dental adhesion review: aging and stability of the bonded interface. Dent Mater 2008;24:90–101.
- Carvalho AA, Leite MM, Zago JKM, Nunes CABCM, Barata TJE, Freitas GC, Torres EM, Lopes LG. Influence of different application protocols of universal adhesive system on the clinical behavior of Class I and II restorations of composite resin – a randomized and double-blind controlled clinical trial. BMC Oral Health 2019;19:252.
- Coelho-de-Souza FH, Gonçalves DS, Sales MP, Erhardt MC, Corrêa MB, Opdam NJ, Demarco FF. Direct anterior composite veneers in vital and non-vital teeth: a retrospective clinical evaluation. J Dent 2015;43:1330–6.
- Comba A, Baldi A, Saratti CM, Rocca GT, Torres CRG, Pereira GKR, Valandro FL, Scotti N. Could different direct restoration techniques affect interfacial gap and fracture resistance of endodontically treated anterior teeth? Clin Oral Investig 2021;25:5967–5975.
- Comba A, Vergano EA, Baldi A, Alovisi M, Pasqualini D, Castroflorio T, Stura I, Migliaretti G, Berutti E, Scotti N. 5-year retrospective evaluation of direct composite restorations in orthodontically treated patients. J Dent 2021;104:103510.
- Cvar JF, Ryge G. Criteria for the clinical evaluation of dental restorative materials. US Public Health Service Publication No 790-244 San Francisco: Government Printing Office, 1971.
- de Albuquerque EG, Warol F, Calazans FS, Poubel LA, Marins SS, Matos T, de Souza JJ, Reis A, de Oliveira Barceleiro M, Loguercio AD. A new dual-cure universal simplified adhesive: 18-month randomized multicenter clinical trial. Oper Dent 2020;45:255–270.
- Demarco FF, Correa MB, Cenci MS, Moraes RR, Opdam NJ. Longevity of posterior composite restorations: not just a matter of materials. Dent Mater 2012;28:87–101.
- Demarco FF, Collares K, Coelho-de-Souza FH, Correa MB, Cenci MS, Moraes RR, Opdam NJ. Anterior composite restoration: a systematic review on longterm survival and reason for failure. Dent Mater 2015;31:1214–1224.
- de Moura FRR, Romano AR, Lund RG, Piva E, Rodrigues Júnior SA, Demarco F. Three-year clinical performance of composite restorations placed by undergraduate dental students. Braz Dent J 2011;22:111–116.
- De Munck J, Van Meerbeek B, Satoshi I, Vargas M, Yoshida Y, Armstrong S, Lambrechts P, Vanherle G. Microtensile bond strengths of one- and two-step selfetch adhesives to bur-cut enamel and dentin. Am J Dent 2003;16:414–420.
- de Paris Matos T, Perdiga o J, de Paula E, Coppla F, Hass V, Scheffer RF, Reis A, Loguercio AD. Five-year clinical evaluation of a universal adhesive: A randomized double-blind trial. Dent Mater 2020;36:1474-1485.
- Dietschi D, Duc O, Krejci I, Sadan A. Biomechanical considerations for the restoration of endodontically treated teeth: a systematic review of the literature, part II (evaluation of fatigue behavior, interfaces, and in vivo studies). Quintessence Int 2008;39:117–129.
- Dioguardi M, Alovisi M, Troiano G, Caponio CVA, Baldi A, Rocca GT, Comba A, Lo Muzio L, Scotti N. Clinical outcome of bonded partial indirect posterior restorations on vital and non-vital teeth: a systematic review and meta-analysis. Clin Oral Investig 2021;25:6597–6621.
- Ferracane JL. Models of caries formation around dental composite restorations. J Dent Res 2017;96:364–371.

- Follak AC, Ilha BD, Oling J, Savian T, Rocha RO, Soares FZM. Clinical behavior of universal adhesives in non-carious cervical lesions: A randomized clinical trial. J Dent 2021;113:103747.
- Fujiwara S, Takamizawa T, Barkmeier WW, Tsujimoto A, Imai A, Watanabe H, Erickson RL, Latta MA, Nakatsuka T, Miyazaki M. Effect of double-layer application on bond quality of adhesive systems. J Mech Behav Biomed Mater 2018;77:501–509.
- Gale MS, Darvell BW. Thermal cycling procedures for laboratory testing of dental restorations. J Dent 1999;27:89–99.
- Hanabusa M, Mine A, Kuboki T, Momoi Y, VanEnde A, Van Meerbeek B, De Munck J. Bonding effectiveness of a new 'multi-mode' adhesive to enamel and dentine. J Dent 2012;40:475–484.
- Heintze SD, Rousson V, Hickel R. Clinical effectiveness of direct anterior restorations – a meta-analysis. Dent Mater 2015;31:481–495.
- Inoue S, Vargas MA, Abe Y, Yoshida Y, Lambrechts P, Vanherle G, Sano H, Van Meerbeek B. Microtensile bond strength of eleven contemporary adhesives to enamel. Am J Dent 2003;16:329–334.
- Ito S, Hashimoto M, Wadgaonkar B, Svizero N, Carvalho RM, Yiu C, Rueggeberg FA, Foulger S, Saito T, Nishitani Y, Yoshiyama M, Tay FR, Pashley DH. Effects of resin hydrophilicity on water sorption and changes in modulus of elasticity. Biomaterials 2005;26:6449–6459.
- Kishen A. Mechanisms and risk factors for fracture predilection in endodontically treated teeth. Endod Top 2006;13:57–83.
- 26. Lachin JM. Introduction to sample size determination and power analysis for clinical trials. Control Clin Trials 1981;2:93-113.
- 27. Lagouvardos P, Sourai P, Douvitsas G. Coronal fractures in posterior teeth. Oper Dent 1989;14:28–32.
- Lambert DL. Conservative aesthetic solution for the adolescent and young adult utilizing composite resins. Dent Clin North Am 2006;50:87–118.
- Lempel E, Lovasz BV, Meszarics R, Jeges S, Tóth Á, Szalma J. Direct resin composite restorations for fractured maxillary teeth and diastema closure: a 7 years retrospective evaluation of survival and influencing factors. Dent Mater 2017;33:467–476.
- Lempel E, Lovász BV, Bihari E, Krajczár K, Jeges S, Tóth A, Szalma J. Long-term clinical evaluation of direct resin composite restorations in vital vs. endodontically treated posterior teeth—retrospective study up to 13 years. Dent Mater 2019;35:1308–1318.
- Lobbezoo F, Ahlberg J, Raphael KG, Wetselaar P, Glaros AG, Kato T, Santiago V, Winocur E, De Laat A, De Leeuw R, Koyano K, Lavigne GJ, Svensson P, Manfredini D. International consensus on the assessment of bruxism: report of a work in progress. J Oral Rehabil 2018;45:837–844.
- Loguercio AD, Paula EA, Hass V, Luque-Martinez I, Reis A, Perdigao J. A new universal simplified adhesive: 36-month randomized double-blind clinical trial. J Dent 2015;43:1083–1092.
- Muñoz MA, Luque I, Hass V, Reis A, Logucercio AD, Bombarda NH. Immediate bonding properties of universal adhesives to dentine. J Dent 2013;41:404–411.
- Muñoz MA, Luque-Martinez I, Malaquias P, Hass V, Reis A, Campanha NH, Loguercio AD. In vitro longevity of Bonding Properties of Universal Adhesives to Dentin. Oper Dent 2015;40:282–292.
- Paolone G, Saracinelli M, Devoto W, Putigliano A. Esthetic direct restorations in endodontically treated anterior teeth. Eur J Esthet Dent 2013;8:44–67.
- Paolone G. Direct composites in anteriors: a matter of substrate. Int J Esthet Dent 2017;12:468–481.
- Pashley DH, Tay FR, Breschi L, Tjäderhane L, Carvalho RM, Carrilho M, Tezvergil-Mutluay A. State of the art etch-and-rinse adhesives. Dent Mater 2011;27:1–16.
- Perdigao J, Munoz MA, Loguercio AD, Reis A, Sezinando A. Immediate adhesive properties to dentin and enamel of a universal adhesive associated with a hydrophobic resin coat. Oper Dent 2014;39:489–499.
- Peumans M, De Munck J, Van Landuyt KL, Poitevin A, Lambrechts P, Van Meerbeek B. Eight-year clinical evaluation of a 2-step self-etch adhesive with and without selective enamel etching, Dent Mater 2010;26:1176–1184.
- Reeh ES, Messer HH, Douglas WH. Reduction in tooth stiffness as a result of endodontic and restorative procedures. J Endod 1989;15:512–516.
- Ruschel VC, Stolf SC, Shibata S, Chung Y, Boushell LW, Baratieri LN, Walter R. Three-year clinical evaluation of universal adhesives in non-carious cervical lesions. Am J Dent 2019;32:223–228.
- Scotti N, Eruli C, Comba A, Paolino DS, Alovisi M, Pasqualini D, Berutti E. Longevity of class 2 direct restorations in root-filled teeth: A retrospective clinical study. J Dent 2015;43.499–505.
- Scotti N, Cavalli G, Gagliani M, Breschi L. New adhesives and bonding techniques. Why and when? Int J Esthet Dent 2017;12:524–535.
- Seow LL, Toh CG, Wilson NHF. Strain measurements and fracture resistance of endodontically treated premolars restored with all-ceramic restorations. J Dent 2015;43:126–132.

- Sofan E, Sofan A, Palaia G, Tenore G, Romeo U, Migliau G. Classification review of dental adhesive systems: from the IV generation to the universal type. Ann Stomtol 2017;8;J1–17.
- 46. Tay FR, King NM, Chan KM, Pashley DH. How can nanoleakage occur in selfetching adhesive systems that demineralize and infiltrate simultaneously? J Adhes Dent 2002;4:255–269.
- 47. Tay FR, Pashley DH, Yoshiyama M. Two modes of nanoleakage expression in single-step adhesives. J Dent Res 2002;81:472–476.
- Tay FR, Pashley DH. Have dentin adhesives become too hydrophilic? J Can Dent Assoc 2003;69:726–731.
- 49. Van Meerbeek B, De Munck J, Yoshida Y, Inoue S, Vargas M, Vijay P. Buonocore memorial lecture. Adhesion to enamel and dentin: current status and future challenges. Oper Dent 2003;28:215–235.
- Van Meerbeek B, Yoshihara K, Yoshida Y, Mine A, De Munck J, Van Landuyt KL. State of the art of self-etch adhesives. Dent Mater 2011;27:17–28.
- Von Stein-Lausnitz M, Bruhnke M, Rosentritt M, Sterzenbach G, Bitter K, Naumann M. Direct restoration of endodontically treated maxillary central incisors: post or no post at all? Clin Oral Investig 2018;23:381–389.
- 52. Wagner A, Wendler M, Petschelt A, Belli R, Lohbauer U. Bonding performance of universal adhesives in different etching modes. J Dent 2014;42:800–807.

- 53. Wang Y, Spencer P. Continuing etching of an all-in-one adhesive in wet dentin tubules. J Dent Res 2005;84:350–354.
- Wilson MA, Cowan AJ, Randall RC, Crisp RJ, Wilson NH. A practice-based, randomized, controlled clinical trial of a new resin composite restorative: oneyear results. Oper Dent 2002;27:423–429.
- Yazici AR, Uslu Tekce A, Kutuk ZB. Comparative evaluation of different adhesive strategies of a universal adhesive in class II bulk-fill restorations: A 48month randomized controlled trial. J Dent 2022;117:103921.

Clinical relevance: In direct class III or class IV restorations of anterior teeth, universal adhesives in E&R mode show good mid-term durability and may be a suitable alternative to traditional three-step E&R adhesives.