CASE REPORT

Open Access



First report of a gallbladder hemangioma coexisting with gallstones: a case report and literature review of a rare finding

Giulia Trucco¹, Luigi Chiusa¹, Francesco Tandoi² and Luca Bertero^{1*}

Abstract

Background: Gallbladder hemangioma is an exceptionally rare entity, with only ten cases reported in literature hitherto. The here described case is the first report of a gallbladder hemangioma coexisting with gallstones.

Case presentation: A 76-year-old male was hospitalized following repeated episodes of epigastric pain. Patient's medical history included primary hypertension, type 2 diabetes mellitus, dyslipidemia, obesity and hyperuricemia. Physical examination revealed marked pain in the right hypochondriac region, and laboratory workup was notable for mildly elevated glycemia (125 mg/dL) and pancreatic amylase (60 IU/L). Abdominal ultrasound showed multiple gallstones, a thickened gallbladder wall and mild edema of the perivisceral adipose tissue as well as a hepatic angioma. During surgery, an incidental subserosal nodule of about 1 cm was detected within the gallbladder fundus. After surgery, the clinical course was uneventful and the patient was discharged. Histopathological examination of the subserosal nodule showed multiple dilated vascular channels within a sclerosing matrix, a finding consistent with a cavernous hemangioma. Diffuse chronic cholecystitis was also present.

Conclusions: Gallbladder hemangiomas represent a rare, likely underdiagnosed condition which can be undetected during the preoperative workup.

Keywords: Gallbladder, Hemangioma, Gallstones

Background

Hemangiomas are the most common benign vascular tumors. Although ubiquitous, they usually occur as superficial, frequently cutaneous, lesions [1], and about 60% of these lesions are located in the head and neck region [1, 2]. In internal organs, hemangiomas have been mostly reported in liver, where they represent one of the most common benign neoplasms, occurring in 5% of the general population [3]. Conversely, gallbladder hemangiomas are exceptionally rare, with only ten cases reported in literature hitherto (Fig. 1). We here describe

*Correspondence: luca.bertero@unito.it

¹ Pathology Unit, Department of Medical Sciences, University of Turin, Via Santena 7, 10126 Torino, Italy

Full list of author information is available at the end of the article



the first case of a gallbladder hemangioma coexisting with gallstones.

Case presentation

A 76-year-old male was hospitalized following repeated episodes of heartburn and epigastric pain. Patient's medical history included primary hypertension, type 2 diabetes mellitus, dyslipidemia, obesity and hyperuricemia. Physical examination revealed marked pain in the right hypochondriac region, and laboratory workup was notable for mildly elevated glycemia (125 mg/dL) and pancreatic amylase (60 IU/L). Abdominal ultrasound showed multiple gallstones, a thickened gallbladder wall with mild edema of the perivisceral adipose tissue, and a hypoechogenic area measuring 12 mm in the seventh liver segment consistent with a hepatic

© The Author(s) 2022. **Open Access** This article is licensed under a Creative Commons Attribution 4.0 International License, which permits use, sharing, adaptation, distribution and reproduction in any medium or format, as long as you give appropriate credit to the original author(s) and the source, provide a link to the Creative Commons licence, and indicate if changes were made. The images or other third party material in this article are included in the article's Creative Commons licence, unless indicated otherwise in a credit line to the material. If material is not included in the article's Creative Commons licence and your intended use is not permitted by statutory regulation or exceeds the permitted use, you will need to obtain permission directly from the copyright holder. To view a copy of this licence, visit http://creativecommons.org/ficenses/by/4.0/. The Creative Commons Public Domain Dedication waiver (http://creativecommons.org/publicdomain/zero/1.0/) applies to the data made available in this article, unless otherwise stated in a credit line to the data.



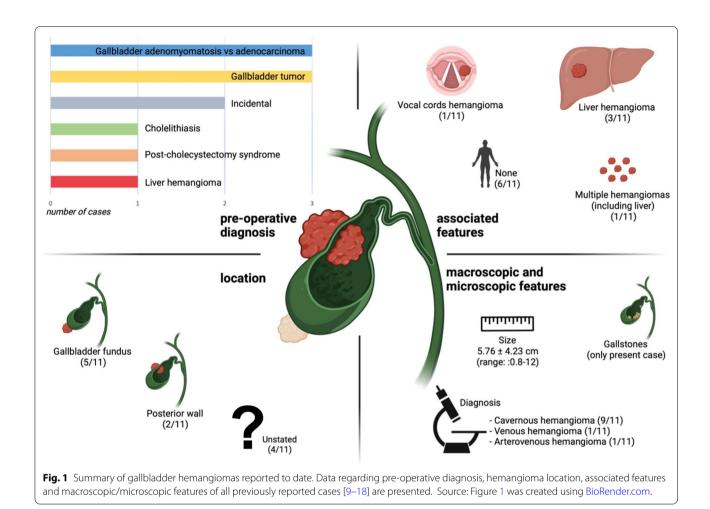

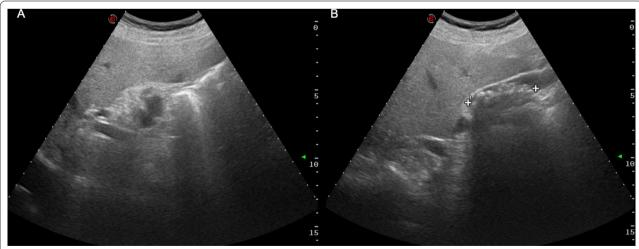

Fig. 2 Pre-operative abdominal ultrasound. The dimensions of the liver are at the upper limit of normal, and it presents with rounded margins and diffusely increased echogenicity, findings diagnostic for hepatic steatosis. In this background, in the seventh liver segment, there is a hypoechoic area, measuring 12 mm in diameter, suggestive of hepatic hemangioma (Panel **A**). The intra-hepatic and extra-hepatic biliary ducts are normal. The gallbladder contains a very small amount of liquid, and its lumen is filled by a lithiasic agglomerate, measuring 5 mm in its maximal diameter (Panel **B**). The gallbladder walls are mildly thickened, with a concomitant mild edema of the perivisceral adipose tissue

angioma (Fig. 2). Abdominal and chest radiographies were unremarkable. A laparoscopic cholecystectomy was thus performed. During surgery, an incidental finding of a subserosal nodule within the gallbladder fundus was made and the sample, after *en-bloc* removal, was submitted to our department for histopathological examination. Clinical course after surgery was uneventful and the patient was discharged.

Macroscopically, the lesion appeared as a welldefined grayish nodule, measuring 0.8 cm \times 0.5 cm, protruding from the gallbladder fundus surface. Nodule consistency was increased, without alterations of the overlying serosa. Gallstones were identified in the gallbladder lumen, but no other macroscopic alterations were found.

Random sampling of the gallbladder fundus and body showed chronic follicular inflammation, a finding consistent with chronic cholecystitis. Microscopical examination of the nodule showed multiple dilated vascular channels within a sclerosing matrix, encased in the gallbladder wall (Fig. 3). Diagnosis of a cavernous hemangioma with sclerosing features was thus made.

Page 3 of 7

Discussion

Gallbladder pathological conditions represent a wide spectrum of alterations including gallstones, the most common of all digestive diseases [4]. In comparison, other gallbladder pathologies are significantly rarer [5–7], even though some, such as gallbladder and biliary tract cancer, represent a major health burden worldwide [8]. Gallbladder hemangioma represents an exceedingly rare entity with only ten cases described in literature hitherto (Table 1 and Fig. 1) [9–18]. We here report the first case of a gallbladder hemangioma coexisting with gallstones.

Overall, gallbladder hemangiomas have been reported to occur at a mean age of 54 ± 17 years old [range: 11–76] and predominantly in males (8/11) [9–18]. Interestingly, females tend to be younger at diagnosis than males $(37\pm23 \text{ years old } vs. 60\pm11 \text{ years old})$ [9–18]. Our patient is the oldest patient ever reported with this lesion.

Clinically, gallbladder hemangiomas tend to present with poorly localized abdominal pain, and often mimic other gallbladder disorders such as choledocholithiasis, cholelithiasis and cholecystitis [9-18] (Fig. 1). Whereas the symptomatology of previous reported cases has been ascribed to the mass effect exerted by the lesion [9-18],

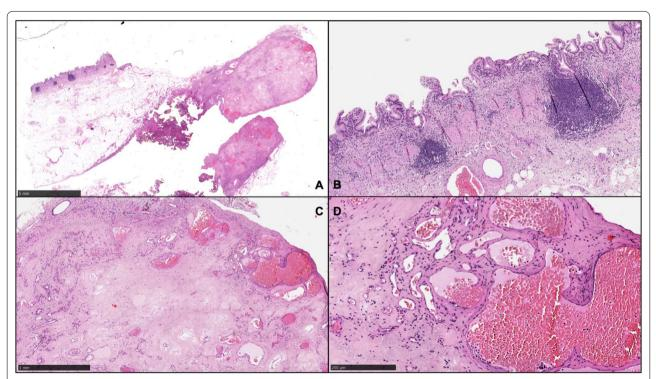

Fig. 3 Histological features of the here reported gallbladder hamangioma. A Low power (H&E 20X) image of the 0.8 cm nodule within the gallbladder fundus (arrow); B Gallbladder mucosa and submucosa showing chronic follicular inflammation (H&E 100X); C The nodule consisted of multiple dilated vascular channels lined by endothelial cells arranged in a lobular fashion and admixed with a diffuse sclerosing matrix (H&E 40X); D No cytological atypias or mitotic figures were observed, a finding consistent with a benign neoplasm (H&E 200X)

| Reference | Age | Gender | · Symptoms | Investigation | Pre-operative findings | Pre-operative diagnosis | Operation performed | Intra-operative findings | Size (cm) | Histopathological diagnosis |
|-------------------|-----|--------|--|-------------------------------|--|--|-----------------------------------|---|--------------|--------------------------------|
| PMID: 6020957 | 60 | Σ | Crampy epigastric pain | IV cholangio- graphy | None | Post- cholecystec- tomy syndrome | Resection | Lobulated heman- giomatous mass in the gallbladder fossa | 8 × 6 | Cavernous heman- gioma |
| PMID: 5793686 | 43 | Z | Vague abdominal pain | Oral cholecysto- gram | Intraluminal defect | Benign tumor of the fundus | Cholecystectomy | Purple tumor on the serosal surface of fundus | 2 × 1 | Cavernous heman- gioma |
| PMID: 4689894 | 57 | Σ | Crampy epigastric pain and obstruc- tive jaundice | Oral cholecysto- gram | Non-functioning gallbladder | Cholecystrits, choleditrinasis, choledocholithi- asis | Subtotal cholecys- tectomy | Enlarged gallblad- der with intravis- ceral arterial bleed- ing associated to a gallbladder hemangioma involving the right side of the liver | 12 × 5 | Gavernous heman- gioma |
| PMID: 594053 | 62 | Z | Symptoms sug- gestive for hepatic abscess | Post-mortem autopsy | Not applicable | Not applicable | Not applicable | Not applicable | Not reported | Cavernous heman- gioma |
| PMID: 3305129 | = | щ | Pain in the right hypochondriac region | X-Ray, US, arteriog- raphy | Hyperechoic, Iobular mass with phleboliths in Iower right hepatic Iobe | Cavernous heman- gioma of the liver | Cholecystectomy | Large heman- gioma involving the gallbladder posterior wall and hilum | 8 × 7 | Venous heman- gioma |
| PMID: 91 29455 | 56 | Z | Vague back pain | CT | Enhanced mass in gallbladder tail | Gallbladder adenomyomatosis vs adenocarci- noma | Extended chol- ecystectomy | White nodule in the gallbladder fundus within the hepatic bed | 2 × 0.8 | Arteriovenous hemangioma |
| PMID: 9065585 | 50 | Σ | Pain in the right hypochondriac region, fever, nausea | b | Large muticystic intraperitoneal mass extending from the subhe- patic region to the right iliac fossa No gallbladder detected | Cystic mesenteric tumor | Cholecystectomy | Significant enlargement of gallbladder | 10 × 0.9 × 6 | Cavernous heman- gioma |
| PMID: 16459643 | 49 | ш | None | US, CT | Echogenic, mildly enhanced mass of gallbladder fundus. Suspected invasion of the V liver segment | Gallbladder adenomyomatosis vs adenocarci- noma | Laparoscopic chol- ecystectomy | Purple lobulated mass within the gallbladder fundus wall involving the serosal surface with adhesion to liver | m | Cavernous heman- gioma |

| Reference | Age | Gender | Age Gender Symptoms | Investigation | Pre-operative findings | Pre-operative diagnosis | Operation performed | Intra-operative findings | Size (cm) | Histopathological diagnosis |
|--|-----|--------|---|-------------------|---|--|--|--|--------------|--------------------------------|
| https://doi.org/10. 9738/INTSURG-D- 15-00015.1 | 51 | щ | None | Endoscopic US, CT | Slightly hyper- dense homoge- neous and not vascularized mass on gallbladder fundus | Gallbladder adenomyomatosis or submucosal tumor | Laparoscopic chol- Dark-brown ecystectomy nodular lesic protructing fi the gallblad fundus | Dark-brown nodular lesion protruding from the gallbladder fundus | 1.8 × 1.7 | Cavernous heman- gioma |
| PMID: 31123450 | 75 | S | None | CT, MRI | Calcified mass in the gallbladder | Gallbladder carci- noma | Extended chol- ecystectomy | Hardened and thickened gallblad- der wall, adherent to the duodenum, transverse colon and bile duct | 10 × 8 × 5.5 | Cavernous heman- gioma |
| Present case | 76 | ¥ | Heartburn and abdominal pain due to the coexist- ent cholelithiasis and cholecystitis | X-Ray and US | Multiple gall- stones, a thickened gallbladder wall with mild edema of the perivisceral acipose tissue and a 12 mm hypoechogenic area in the liver consistent with a hepatic ancionat | Cholelithiasis and cholecystitis | Laparoscopic chol- ecystectomy | Laparoscopic chol- Subserosal nodule ecystectomy within the gall- bladder fundus | 0.8 × 0.5 | Cavernous heman- gioma |

especially when of large dimensions, in our case the presence of gallstones justified the clinical presentation.

In line with the current guidelines, abdominal ultrasound was performed as a first-level exam [19], revealing multiple gallstones and a thickened gallbladder wall with mild edema of the perivisceral adipose tissue (Fig. 2). Clinical and radiological findings were suggestive of cholelithiasis with cholecystitis, and thus a cholecystectomy was planned.

However, during the surgical resection a subserosal nodule was detected in the gallbladder fundus, prompting a histopathological examination of this unexpected finding. In the present case, imaging failed to identify this nodule. This possibility is well-acknowledged and can be due to multiple factors related both to the operator and patient's characteristics like body habitus. It should also be noted that imaging of intramural lesions is so far unable to reliably distinguish an early stage gallbladder malignancy from benign conditions [20], thus, even if it had been detected, surgical resection followed by histopathological examination would have been the correct diagnostic/therapeutic approach. Considering the difficulties in detecting small intramural gallbladder lesions by ultrasound imaging, the incidence of gallbladder hemangiomas is probably underestimated, but novel techniques like high-resolution ultrasound can enhance the detection of smaller lesions, also improving the evaluation of gallbladder wall layers and helping distinguish between benign and malignant conditions [21].

Macroscopically, gallbladder hemangiomas tend to present as a purplish bosselated mass encased within the gallbladder wall and protruding inside the gallbladder lumen and/or from the serosal surface (Fig. 1). Although benign, these lesions can reach remarkable dimensions (up to 12 cm) and extend to the entire gallbladder. Other than the present, only one of the previously reported cases also presented as a well-defined grayish-whitish nodule on the serosal surface (Table 1 and Fig. 1).

At microscopical examination, gallbladder hemangiomas typically present as a mass of multiple enlarged, dilated vascular channels lined by endothelial cells and arranged in a lobular pattern, without atypia or mitoses [16, 18]. In our case, prominent sclerosis was also present, suggesting a long-standing lesion (Fig. 3).

Regarding tumor location, the here reported gallbladder hemangioma was found in the fundus, a finding in line with previously described cases [9–18] (5/11, 45%; Fig. 1). The pathophysiological mechanism leading to hemangioma development in this peculiar site is still unclear, but it is known that an hypoxic environment, such as the one in the relatively poorly vascularized gallbladder fundus, may lead to an upregulation of hypoxia inducible factor- 1α (HIF- 1α)-responsive chemokines such as stromal cell derived factor- 1α (SDF- 1α) and vascular endothelial growth factors (VEGF), both of which promote the recruitment and proliferation of endothelial progenitor cells [22]. The preponderance of gallbladder hemangiomas sited within the fundus [9–18] (Table 1 and Fig. 1) may support the hypothesis that hemangiomas may be a result of a homeostatic attempt to revascularize a relatively hypoxic tissue [23].

On the other hand, the frequent co-existence of gallbladder hemangiomas with additional angiomatous lesions, in multiple [12] or in a single other organ such as the vocal cords [10] or the liver [11, 16] (Fig. 1), challenges the aforementioned hypothesis and may suggest a common predisposition for the development of these lesions. In our case, the patient also presented a hepatic angioma (Fig. 2), identified by the abdominal ultrasound.

Conclusions

The here described case is the first report of a gallbladder hemangioma coexisting with gallstones. Gallbladder hemangioma represents a rare, probably underreported entity which can be undetected. A correct estimation of the incidence of gallbladder hemangiomas could help shed a light on the underlying pathophysiological mechanisms, which are still unclear.

Abbreviations

HIF-1*a*: Hypoxia inducible factor-1*a*; SDF-1*a*: Stromal cell derived factor-1*a*; VEGF: Vascular endothelial growth factor.

Acknowledgements

Not applicable.

Authors' contributions

GT evaluated the case, reviewed the literature, prepared the figures and drafted the manuscript; LC and FT collected clinical/pathological data, reviewed the literature and edited the manuscript; LB conceptualized the case report, supervised manuscript preparation and edited the manuscript. All authors have read and approved the final manuscript.

Funding

None to report.

Availability of data and materials

Data sharing is not applicable to this article as no datasets were generated or analyzed during the current study.

Declarations

Ethics approval and consent to participate

Ethics approval was not required for single case reports. Written consent was obtained from the patient to publish the present case report.

Consent for publication

Written consent was obtained from the patient to publish the present case report.

Competing interests

The authors declare that they have no competing interests.

Author details

¹Pathology Unit, Department of Medical Sciences, University of Turin, Via Santena 7, 10126 Torino, Italy. ²General Surgery 2U, Department of Surgical Sciences, AOU Città Della Salute e Della Scienza di Torino, Turin, Italy.

Received: 20 October 2021 Accepted: 9 March 2022 Published online: 06 April 2022

References

- Goldblum J, Weiss S, Folpe AL. Enzinger and Weiss's Soft tissue tumors. 7th ed. Amsterdam: Elsevier; 2019.
- Zheng JW, Zhang L, Zhou Q, Mai HM, Wang YA, Fan XD, et al. A practical guide to treatment of infantile hemangiomas of the head and neck. Int J Clin Exp Med. 2013;6:851–60.
- Jameson LJ, Fauci AS, Kasper DL, Hauser SL, Longo DL, Loscalzo J. Harrison's principles of internal medicine. New York: McGraw-Hill Education; 2018.
- Everhart JE, Ruhl CE. Burden of digestive diseases in the United States Part III: liver, biliary tract, and pancreas. Gastroenterology. 2009;136:1134– 44. https://doi.org/10.1053/j.gastro.2009.02.038.
- Akbulut S, Karagul S, Ertugrul I, Aydin C, Yilmaz M, Yilmaz S. Histopathologic findings of cholecystectomy specimens in patients who underwent donor hepatectomy for living donor liver transplantation. Transplant Proc. 2015;47:1466–8. https://doi.org/10.1016/j.transproceed.2015.04.059.
- Akbulut S, Demyati K, Ciftci F, Koc C, Tuncer A, Sahin E, et al. Ectopic liver tissue (choristoma) on the gallbladder: a comprehensive literature review. World J Gastrointest Surg. 2020;12:534–48. https://doi.org/10.4240/wjgs. v12.i12.534.
- Zimmermann A. Mesenchymal tumors of the gallbladder. Tumors and Tumor-Like Lesions Hepatobiliary Tract. Gen. Surg. Pathol., Cham: Springer International Publishing; 2017, p. 2779–99. https://doi.org/10.1007/978-3-319-26956-6_156.
- Ouyang G, Liu Q, Wu Y, Liu Z, Lu W, Li S, et al. The global, regional, and national burden of gallbladder and biliary tract cancer and its attributable risk factors in 195 countries and territories, 1990 to 2017: a systematic analysis for the Global Burden of Disease Study 2017. Cancer. 2021;127:2238–50. https://doi.org/10.1002/cncr.33476.
- 9. Arbab AA, Brasfield R. Benign tumors of the gallbladder. Surgery. 1967;61:535–40.
- 10. Sewell JH, Miron MA. Benign cavernous hemangioma of the gallbladder. Arch Pathol. 1969;88:30–1.
- Moffat JH. Cavernous hemangioma of the gallbladder and liver. Can J Surg. 1973;16:172–5.
- Cabrera OR, Hernández Viruel JA, Colinabarranco M, Villa Fernández A. A Visceral multiple angiomatosis. Clinical case and review of the literature. Prensa Med Mex. 1977;42:325–30.
- Jones WP, Keller FS, Odrezin GT, Kelly DR. Venous hemangioma of the gallbladder. Gastrointest Radiol. 1987;12:319–21. https://doi.org/10.1007/ BF01885171.
- Furukawa H, Kanai Y, Mukai K, Yamasaki S. Arteriovenous hemangioma of the gallbladder: CT and pathologic findings. AJR Am J Roentgenol. 1997;168:1383. https://doi.org/10.2214/ajr.168.5.9129455.
- Mayorga M, Hernando M, Val-Bernal JF. Diffuse expansive cavernous hemangioma of the gallbladder. Gen Diagn Pathol. 1997;142:211–5.
- Crucitti A, La Greca A, Antinori A, Antonacci V, Magistrelli P. Cavernous hemangioma of the gallbladder. Case report and review of the literature. Tumori. 2005;91:432–5.
- Akama Y, Mizuguchi Y, Mamada Y, Shimizu T, Kanda T, Nakamura Y, et al. A case of cavernous hemangioma of the gallbladder treated with singleincision laparoscopic cholecystectomy. Int Surg. 2016;101:431–6. https:// doi.org/10.9738/INTSURG-D-15-00015.1.
- Funamizu N, Nakabayashi Y. Cavernous hemangioma of the gallbladder masquerading as a carcinoma. Case Rep Gastroenterol. 2019;13:219–24. https://doi.org/10.1159/000500079.
- National Institute for Health and Care Excellence. Gallstone disease: diagnosis and management 2014. https://www.nice.org.uk/guidance/cg188. Accessed 25 May 2021.
- Patkar S, Shinde RS, Kurunkar SR, Niyogi D, Shetty NS, Ramadwar M, et al. Radiological diagnosis alone risks overtreatment of benign disease

- Yu MH, Kim YJ, Park HS, Jung Sll. Benign gallbladder diseases: Imaging techniques and tips for differentiating with malignant gallbladder diseases. World J Gastroenterol. 2020;26:2967–86. https://doi.org/10.3748/ wjg.v26.i22.2967.
- Chang El, Chang El, Thangarajah H, Hamou C, Gurtner GC. Hypoxia, hormones, and endothelial progenitor cells in hemangioma. Lymphat Res Biol. 2007;5:237–43. https://doi.org/10.1089/lrb.2007.1014.
- Drolet BA, Frieden IJ. Characteristics of infantile hemangiomas as clues to pathogenesis: does hypoxia connect the dots? Arch Dermatol. 2010;146:1295–9. https://doi.org/10.1001/archdermatol.2010.1295.

Publisher's Note

516 17

Springer Nature remains neutral with regard to jurisdictional claims in published maps and institutional affiliations.

Ready to submit your research? Choose BMC and benefit from:

- fast, convenient online submission
- thorough peer review by experienced researchers in your field
- rapid publication on acceptance
- support for research data, including large and complex data types
- gold Open Access which fosters wider collaboration and increased citations
- maximum visibility for your research: over 100M website views per year

At BMC, research is always in progress.

Learn more biomedcentral.com/submissions

