

Citation: Bertocchi M, Pelizzone I, Parmigiani E, Ponzio P, Macchi E, Righi F, et al. (2018) Monitoring the reproductive activity in captive bred female ball pythons (*P. regius*) by ultrasound evaluation and noninvasive analysis of faecal reproductive hormone (progesterone and 17βestradiol) metabolites trends. PLoS ONE 13(6): e0199377. https://doi.org/10.1371/journal. pone.0199377

Editor: Jack Kottwitz, Auburn University College of Veterinary Medicine, UNITED STATES

Received: August 1, 2017

Accepted: June 6, 2018

Published: June 27, 2018

Copyright: © 2018 Bertocchi et al. This is an open access article distributed under the terms of the Creative Commons Attribution License, which permits unrestricted use, distribution, and reproduction in any medium, provided the original author and source are credited.

Data Availability Statement: All relevant data are within the paper and its Supporting Information files. The laboratory protocol has been deposited in protocols.io, with the following DOI: http://dx.doi.org/10.17504/protocols.io.kttcwnn.

Funding: The author(s) received no specific funding for this work.

RESEARCH ARTICLE

Monitoring the reproductive activity in captive bred female ball pythons (*P. regius*) by ultrasound evaluation and noninvasive analysis of faecal reproductive hormone (progesterone and 17β-estradiol) metabolites trends

Mara Bertocchi¹, Igor Pelizzone², Enrico Parmigiani¹, Patrizia Ponzio³, Elisabetta Macchi³, Federico Righi¹, Nicola Di Girolamo⁴, Enrico Bigliardi¹*, Laura Denti¹, Carla Bresciani¹, Francesco Di Ianni¹

Department of Veterinary Science, Università degli Studi di Parma, Via Del Taglio, Parma, Italy,
Ambulatorio Veterinario Belvedere, Reggio Emilia, Italy, 3 Department of Veterinary Science, Università degli Studi di Torino, Via Leonardo da Vinci, Grugliasco (TO), Italy, 4 Tai Wai Small Animal and Exotic Hospital, Lap Wo Building, Tai Wai, Sha Tin, Hong Kong

* enrico.bigliardi@gmail.com

Abstract

The royal python (Python regius) is commonly bred in captivity. To have a successful breeding season, accurate monitoring of the reproductive activity is necessary. The use of noninvasive monitoring methods in exotics is important in order to minimize stress. For this purpose ultrasound has been anecdotally used to monitor royal python reproductive activity. However, there is limited information regarding the reproductive cycle of this species. The aim of the present study is to monitor the female reproductive cycle of the royal python using ultrasonography and gonadal steroid metabolite measurements in the faeces. The reproductive activity of one hundred twenty-nine adult female P. regius was examined during two consecutive years. We performed brief scans on non-anaesthetized snakes using a portable ultrasound system and a 10–12 MHz linear array transducer (MyLab[™] 30 Gold, Esaote). Ultrasound features, dimension and echogenicity of the reproductive structures were determined. During the second reproductive cycle, the hormonal profiles of 30 animals were also evaluated, with a monthly collection of faecal samples. These samples were classified according to reproductive stage, as identified by ultrasonographic examination, and the mean faecal progesterone and 17β-estradiol levels were calculated using the results from an enzyme-linked immunosorbent assay (ELISA). Progesterone levels increased during the reproductive cycle. Estradiol levels showed greater variability, although they appeared to increase before coupling when compared to the levels between coupling and egg laying. The present study suggests that it is possible to identify different phases in the female royal python reproductive cycle: anovulatory phase, transition, folliculogenesis and embryogenesis. Ultrasound is also useful for identifying follicular regression or slugs. Gonadal steroid metabolite measurements from the faeces could help integrate reproductive information.



Competing interests: The authors have declared that no competing interests exist.

The use of ultrasonography in addition to the steroid metabolite measurement in the faeces gives an accurate picture of ovarian activity in captive adult female royal pythons.

Introduction

Reptiles have become increasingly popular pets in recent years, which has led to an increase in captive bred reptiles [1]. The royal python (Python regius) is one of the most common reptile bred in captivity, and proper management of its reproduction involves a growing number of veterinary practitioners. These snakes are found in West and Central Africa and are now included in Appendix II of the Convention on International Trade of Endangered Species (C. I.T.E.S., Washington D.C. USA, 1973). In the wild, their breeding season is primarily from mid-September through mid-November, correlating with the rainy season. Royal pythons are oviparous and females lay an average clutch size of 6 eggs, although clutch sizes can range from 1 to 11 [2-4]. In captivity, with proper management of environmental factors, royal python can be bred during any time of the year, including in the winter period [5]. Royal python females reach sexual maturity at a weight of about 1500 g (2 to 2.5 years of age). The ability of a female to produce fertile eggs is linked to the fat reserves of the animal itself [5]. At this point, reproductive behavior and follicular development are stimulated by conditioning, a slight decrease in temperature few months before the expected coupling. In this regard there are several methods. The room temperature can be gradually reduced from 31°C to 28°C during the day and from 29°C to 24°C at night, lowering it by about 2°C every two days, leaving a point at a higher temperature available to the animal (29–31°C) [6,7]. During conditioning, some authors suggest not only modifying the temperature but also the photoperiod [7]. The ovaries of adult females present follicles throughout the year, but these are generally small in size. Due to increased body weight and environmental factors, follicles develop during the breeding season and will be reabsorbed in case of non-fertilization [4,5]. Upon ultrasound evaluation, follicles appear initially anechoic. As vitellogenesis progresses, follicular diameter increases together with echogenicity, resulting in a typical soft tissue echogenicity [4,8]. At this point, follicles assume a target-like appearance [4]. The shape of follicles also tends to vary, changing from round to oval. From a clinical perspective, ovulation is associated with midbody swelling. However, there are no published studies that claim that vitellogenesis and midbody swelling coincide [4]. After the pre-egg laying shed, the female lays the eggs in an average of 30 days [5]. Eggs can be left to the mother or artificially incubated. In case of maternal incubation, the female must not be disturbed and the temperature and humidity conditions must be checked. The mother remains rolled around the eggs until these will start to open, tightening or loosening her coils depending on the eggs temperature [5]. Often in professional breeding, eggs are artificially incubated. Indeed, during hatching, royal pythons cease to feed, so the time needed for recovering the appropriate body weight for reproduction is greater for these females, compared with females whose eggs have been artificially incubated [5]. Monitoring the female reproductive cycle and controlling gestation and deposition are critical for successful breeding [9,10]. Therefore, it is necessary to have reliable techniques for monitoring the gonadal function in each animal [11]. In recent years, several non-invasive methods for monitoring ovarian function have been developed to reduce stress due to handling [12-14]. Palpation is commonly used to assess the reproductive status of reptiles, and though it can be informative, it is also risky, potentially traumatic, and can be complicated to perform on large specimens [15]. Radiography can identify and localize soft tissues, but they are not welldefined [16]. It also requires a motionless patient, which often involves sedation. Endoscopy

and laparoscopy allow direct visualization of internal organs but are invasive procedures requiring general anesthesia. Conversely, ultrasound allows a good assessment of the internal structures, including those not calcified, and most of the time can be performed with manual restraint [17,18]. Currently, ultrasonography is the most common techniques used in veterinary medicine for evaluating reproductive activity in both mammals and reptiles [19–30]. Ultrasound evaluation of the female gonads in reptiles has been extensively studied in chelonians [31-35], as well as in lizards [36-39] and in some species of snakes [15,16,40,41]. Sonographic examination of the female gonads presents some interspecific differences. In snakes and lizards, inactive ovaries appear anechoic and small; however, in chelonians, they appear hyperechoic [16,23,24,36]. Ovarian follicles are described as structures without the characteristic concentric appearance of calcified eggs. The latter may show a shell that is echogenic depending on the amount of calcification. Some authors have also shown ultrasound embryonic structures and movements in ovoviviparous species [16,18,23-25,36,42]. Similarities have been found in the morphology and topography of the gonads in some lizards (such as green iguanas) and snakes, but there is still a need for further research on each species due to the large number of snake species, the lack of a description of the sonographic appearance of ovarian structures during the reproductive cycle, and a lack of information on the existence of certain phases during the cycle. Knowledge of the appearance upon ultrasound of normal reproductive structures in female snakes is critical for early detection of possible diseases, such as ovarian retention and tumors [18,43]. Ultrasound appearance of reproductive organs in reticulated pythons (Python reticulatus) allowed recognition follicles in various stages of development, as well as calcified eggs [44]. In this species, ultrasound is a potential diagnostic method for highlighting pathological conditions and monitoring healthy animals to identify the optimum time for mating [44]. Ultrasonography has also been used in rattlesnakes (Crota*lus atrox*) to assess changes in reproductive structures associated to reproductive parameters such as hormonal profiles and behavioural manifestations [15,45]. To fully describe the reproductive process in a certain species, sex steroid levels during the reproductive cycle should be also evaluated [46–48]. Steroidal hormones regulate numerous physiological processes in vertebrates, including growth and reproduction, and the role of these hormones in reproduction has been widely studied [46,47,49-51]. Sex steroids are important regulators of the physiological and behavioural components of reproduction in reptiles. In some species, oestrogens, such as 17β-estradiol, stimulate sexual behaviour and vitellogenesis in females, while androgens (testosterone) stimulate sexual behaviour and spermatogenesis in males [47]. Progesterone seems to be involved in maintaining pregnancy, with high serum levels in species such as Thamnophis elegans and Vipera aspis [52-55]. Assessing sex steroids provides essential information for managing reproduction and breeding in animals. Hormonal variation is related to events such as sexual maturity, gestation and transition between phases of the reproductive cycle [48]. Although detecting concentrations of sex steroids in the serum is the most direct method of assessing hormone levels, obtaining blood samples could be difficult due to the technical complexity of the sampling. It is also stressful for the animal, particularly in exotic and wild species. Therefore, non-invasive methods of detection, such as monitoring hormone levels in faeces, urine and saliva, have been studied in many species [56-74]. Non-invasive endocrine monitoring by collecting faecal material, allows long-term repeatable sampling at frequent intervals [48,61,75,76]. Direct comparison of steroid serum concentrations and metabolites in the excrement can be difficult; thus, the variability of the methodology must be considered. However, correlations between serum hormone levels and faecal metabolites have been demonstrated in several species [11,48,77-79]. Sex steroids were evaluated in certain reptile species, primarily with plasma and serum samples [50,54,80-86]. The most common technique is the radioimmunoassay (RIA, Radio Immuno Assay) [50,81,83,85,87,88]. However, the

enzyme immunoassay (EIA) eliminates the use of radioactive material and has been used in several species [11,76,89]. There is little in the literature on royal python reproductive activity, and to date research on the assessment of sex hormones in this species have not been reported. Therefore, the aim of this study is to monitor the reproductive cycle of captive female royal pythons using ultrasonography and gonadal steroid faecal metabolite analysis.

Materials and methods

The protocol of the study was approved by the "Organismo preposto al benessere degli animali (OPBA)", ethics committee of the University of Parma (PROT.N. 24/OPBA/2014). All ultrasound sessions were performed on unsedated animals with minimal manual restraint and all efforts were made to minimize stress.

Breeding structure

The study was conducted at the professional breeding facility, "MC Snakes" (Florence, Italy). The structure houses more than 1000 adult females and approximately 100 adult males, with approximately 5000 births per year. Females being used for reproduction are all reared in standardized housing, with standard handling and environmental conditions. Each female is individually housed in a rack measuring 80x40x20 cm, with substrate comprised of dedusted beech chips and a water bowl. The warm side of the enclosure is maintained at 31°C and the cool side at 28°C. To stimulate reproduction, the enclosures are conditioned by gradually lowering the highest temperature to 25°C (1°C per day) and so maintained for three months (October, November and December), which is identified as the cooling period (CP). After the CP, the temperature is gradually raised back to 31°C (1°C per day). A probed thermostat located in the rack allows the temperature to be monitored. The humidity is kept between 50% and 60% and the L/D cycle is set at 12:12, also during the CP. After deposition, eggs are artificially incubated.

Animals

One hundred twenty-nine female royal pythons were included in this study. All were two year old adults, weighing 1800 ± 200 g and with a length of 130 ± 10 cm. The animals, all born in captivity, were fed every four days with captive bred frozen/thawed rats that weighed between 100 and 200 g. Food was offered up to the time of mating, but food intake was variable. All animals were subjected to ultrasound monitoring, and a random subgroup of 30 snakes was also evaluated for the hormonal profile, by collecting faecal samples monthly.

Management data collection

Animals were monitored over two consecutive breeding seasons in 2015 and 2016, and checked at least daily. Data collected included: medical history, conditioning, coupling, rack temperature, pre-egg shed, number of fertile eggs and number of slugs laid. Coupling occurred when at least one follicle reached 10 mm in diameter, and at this time, a male was housed with the female for 24 hours and monitored.

Ultrasound assessment

After the temperature was restored to 31°C at the end of the CP, ultrasound monitoring was performed daily until coupling. Animals were monitored at this frequency until egg deposition and then over the next 30 days. From then on, animals were monitored by ultrasound every two weeks until the end of the next CP. Ultrasounds were performed on unsedated animals,

and the animals were maintained in sternal recumbency on a table and lifted to facilitate evaluation of the ventral side. After applying ultrasound gel, brief scans (approximately 5 minutes) were performed to minimize the stress to the animals. The probe was orientated transversely, and lateral and ventral scans of the medium and caudal third of the python's body were obtained in accordance with Hochleitner and Hochleitner [24] and Schilliger [18]. We used the portable ultrasound, MyLabTM 30 Gold (Esaote, Genoa, Italy), equipped with a linear probe 533 set at 10–12 MHz. Depth and contrast were adjusted to optimize structure display. The following characteristics of the reproductive cycle were highlighted based on their sonographic appearance:

- presence of follicles, their size, and echogenicity
- presence of eggs, their size, and echogenicity
- embryonic structures and their viability (by Power Doppler)

The ultrasound session data were reported in tables for each python, including the date, the largest follicular diameter in mm, the sonographic appearance of the observed structures and any additional notes such as skin shedding, mating and egg laying. Using an Excel spreadsheet, time intervals (in days) were calculated for the most significant reproductive events: the beginning of ovarian follicular development after the CP, introduction of the male and mating, skin shedding, and the deposition of fertile eggs and/or slugs. The follicular growth rate (mm/day) was evaluated, considering the day that the eggs were laid as the zero point, we measured the period between deposition and coupling, with an intermediate evaluation at 5 mm in diameter, and the time interval between coupling and deposition.

Faecal sample collection

During all the phases of the second reproductive cycle (ie from deposition to CP end, from the CP end to coupling, and from coupling to the eggs laying), a randomly extracted subgroup of 30 animals was used to collect monthly faecal samples to assess the presence of sex steroid faecal metabolites (SSFM). Available samples were collected fresh (within a few hours after defecation), placed in plastic bags and stored at -20°C until analysis. Considering the particular physiology of the species, it was not possible to have a sample for each animal at each stage of the reproductive cycle, therefore a pool of faecal samples for each stage was collected (for a total of 88 samples collected during the reproductive cycle). Each of these samples was valid as associated with a particular stage of the reproductive cycle by performing an ultrasound scan on the same day as the sample collection. Each sample was labelled with the animal's code and date of collection. The hormone assay was performed within six months of the sample collection.

Steroid hormone measurement

To extract the steroids, we used the methanol-based procedure described by Palme et al. [90] with slight modifications. Briefly, the faeces were lyophilized, weighed, and crushed, and then two aliquots of the sample (0.25 g each) were placed into extraction tubes, sealed with a Teflon cap and stored at -20° C. Each aliquot was thoroughly mixed for 30 min using a multivortex with one mL of 80% methanol (Sigma Aldrich, St. Louis, MO, USA). The suspension was then centrifuged at 500 g for 20 min and the supernatant was recovered. An aliquot (0.5 mL) of the supernatant was transferred into a new vial and evaporated at 50°C for 14 h. After evaporation, the dried extracts were stored at room temperature in dark boxes for 15 days and then kept at -80° C until they were assayed. One day before the SSFM analyses, the dried extracts were re-

diluted in 0.5 mL of 80% methanol. An aliquot of the extract was diluted to 1:10 in the assay buffer (Arbor Assay[®], Ann Arbor, MI, USA). The mixture was then vortexed and left to rest for 5 min twice to ensure complete steroid solubility. Faecal immunoreactive progestogen (FPM) and oestrogen (FEM) metabolite concentrations were determined using two multi-species progesterone and estradiol enzyme immunoassay kits (K025-H5, K030-H5; Arbor Assay, DetectX[®], Ann Arbor, Michigan, USA) to determine steroids on different biological matrices such as faeces and urine. All analyses were repeated twice. The concentration of FPM and FEM was expressed as ng/g and pg/g of faeces dry matter.

Validation of the test

Repeatability and reproducibility. The inter- and intra-assay coefficients of variation were < 10% for all assays. All faecal samples were analysed at multiple dilutions (1:4, 1:8, 1:16 and 1:32) and all regression slopes were parallel to the standard curve (r2 = 0.987). The Recovery of the P4 and E2 (antibodies) were determined by adding increasing amounts of the analyte to six different faecal samples containing different amounts of endogenous analyte (low, medium, and high amounts). Each sample was assayed and analyte concentrations of the samples were calculated from the standard curve. The percentage recoveries were determined by comparing expected and measured values of the samples. The recovery rates of P4 and E2 (antibodies) added to the dried faeces were 94% and 72%, respectively.

Sensitivity and cross-reactivity. Sensitivity and specificity of the kit have been validated by serial dilutions of the sample, previously extracted, so as to verify a linear correspondence between dilution and result [91]. The P4 and E2 test sensitivities were determined by measuring the least amount of hormone standard consistently distinguishable from the zero concentration of the standard and were 0.96 ng/g faeces and 19.4 pg/g faeces, respectively. Per the manufacturer, the P4 antibody used to quantify faecal P cross-reacts 100% with progesterone, 172% with 3ß-hydroxy-progesterone, 2.7% with 11ß-hydroxy-progesterone, 7% with 5a-dihydroprogesterone, with corticosterone and 5.9% with pregnenolone. The E2 antibody cross-reacts 100% with 17 β -estradiol and 0.73% with oestrone.

Clinical validation. Ideally, faecal steroid profiles should be validated by evaluating the plasma hormones [92]. However, this is not always possible for non-conventional or wild animals, which are particularly sensitive to stress, as this is an invasive method of monitoring and not repeatable at regular and frequent intervals in healthy animals [93–95]. Clinical validation was performed on the animals' reproductive behaviours including acceptance of the male, mating and depositions, which were observed and recorded daily. The animal's reproductive status was clinically identified through ultrasonography. The follicular stages of development and degrees of calcification were observed from the ultrasound recording, and an absence of follicles indicates reproductive inactivity [4,18,44].

(The described protocol has been deposited in protocols.io, with the following DOI: <u>http://</u>dx.doi.org/10.17504/protocols.io.kttcwnn)

Statistical analyses

Whereas ultrasound examination is an operator-dependent technique, for a subgroup of animals (n = 15) we have evaluated intraobserver variability (IAOV) and interobserver variability (IEOV) [96]. IAOV and IEOV were measured and expressed as coefficient of variation (SD/ mean value) between measurement. In particular, IAOV was calculated on two recordings made by a single examiner during an ultrasound session. Instead, the IEOV was calculated on data measured both together by an independent second examiner during the same ultrasound session [96]. Both parameters were expressed as percentage, according to Wasmeier et al. [96] and repeated for the reproductive cycle phases (ie from deposition to CP end, from the CP end to coupling, and from coupling to the eggs laying). The statistical analysis was performed using the statistical software package SPSS for Windows (IBM SPSS Statistics for Windows, Version 21.0. Armonk, NY: IBM Corp). The analysis of variance was conducted through the Univariate Procedure of the General Linear Model (GLM), using the reproductive phases as fixed effect; Bonferroni Post Hoc Test was performed to determine the significance, which was set at P \leq 0.05. Variabilities were compared using the T-test.

Results

Ultrasound assessment

In our study, IAOV resulted similar (P>0.05) to IEOV in the first reproductive phase (1.61 vs 1.88%), in the second (0.89 vs 0.85%) and in the third one (11.05 vs 17.32%). Both variabilities were low in CP end-coupling and coupling-deposition (IAOV: 1.29 and 0.89%; IEOV: 1.89 and 0.85%, respectively) and high in deposition-CP end (IAOV: 11.05%; IEOV: 17.32%). Before the CP, anechoic ovarian follicles that are small (less than 5 mm in diameter) and round in shape are recognizable by ultrasound (Fig 1).

Once the CP is complete, more follicles can be observed by ultrasonography. These structures vary between 5 and 10 mm in diameter and often appear with "chain" alignment (Fig 2).

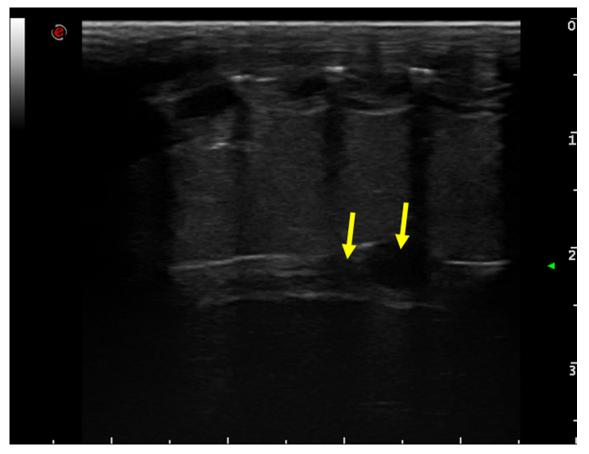

Fig 1. Long axis ovary scan. With a ventrolateral approach, few follicles (arrows) in the ovarian stroma are highlighted. The follicles appear anechoic and round. The large bars on the right side and lower border indicate a distance of 1 cm.

https://doi.org/10.1371/journal.pone.0199377.g001

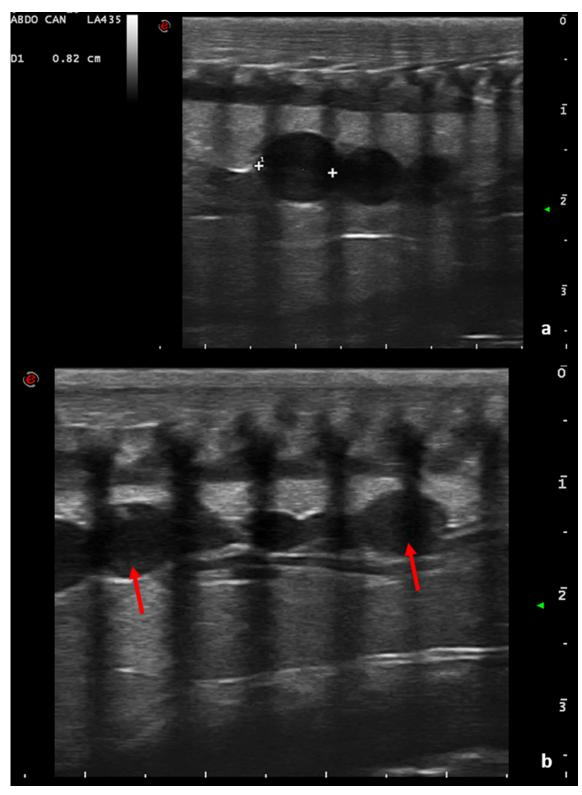

Fig 2. Follicles chain-aligned. (a) With a ventrolateral approach, follicles chain-aligned are highlighted. The follicles appear anechoic and round. The large bars on the right side and lower border indicate a distance of 1 cm. (b) Follicles chain-arranged. The follicle size varies; however, the largest are between 5 and 10 mm in diameter (arrows).

Initially, follicles are round and anechoic, and then tend to show a greater peripheral echogenicity with the increase in size. When the female has accepted the male for mating, at least 1 follicle of 10 mm in diameter is visible on the ultrasound. Follicles increase in diameter and vary in echogenicity. Initially, some follicles appeared uniformly anechoic, while others had an increased peripheral echogenicity, leading to an increased central echogenicity. In some cases, this resulted in hepatomegaly. The peripheral portion of the follicles also became gradually hyperechoic, giving the follicle a target-shaped appearance (Figs 3 and 4).

As the follicle develops, the oval shape becomes more evident, but still has irregular echogenicity (Fig 5).

Then, the appearance of fertile eggs becomes more homogeneous (Fig 6).

As they develop, eggs are characterized by a double peripheral layer, consisting of a more externally calcified outer shell and an inner membrane (Fig 7).

Structures in some animals appeared different and irregular on the ultrasound at three weeks before deposition. (Fig 8).

The embryonic vesicle can be seen on the sonogram approximately two weeks before egg deposition. By using colour Doppler, vitality, embryo vascularization and early heart activity could be assessed. Placing a sample volume over the embryo heart, systolic (0.22 m/s) and diastolic (0.07m/s) peak velocity and heart frequency were evaluated. Thus, as the deposition time approached, embryonic development, vascularization and viability were monitored (Figs 9 and 10, S1 and S2 Videos).

Evaluations after egg deposition were also performed. On the day of deposition a few rounded structures of approximately 1 cm in diameter with peripheral hyperechogenicity and central hypoechogenicity are shown. These structures cannot be seen on the day after deposition (Fig 11).

A month after deposition, a few anechoic round structures less than 5 mm in diameter corresponding to the ovaries, were recognizable (Fig 12).

Cases of follicular regression were observed. Follicles over 10 mm in diameter regressing to an appearance characteristic of the previous stages of development were observed, with a decrease in diameter and changes in echogenicity.

Follicular growth rate and mean length of time. During the first reproductive cycle, there was a statistically significant difference between the reproductive quiescence and the next period between the rise of the ambient temperature at 31° C (end of CP and at least one follicle of 5 mm in diameter) and coupling. The follicular growth rates were 0.031 ± 0.006 mm/ day and 0.110 ± 0.071 mm/day (P<0.01), respectively. There were no significant differences between the two reproductive cycles (P>0.05) (Fig 13).

The average length of time required to attain at least one follicle of 5 mm in diameter after egg laying was 166.23 ± 32.92 days, and to obtain a diameter between 5 and 10 mm was 62.79 ± 27.50 days. The average time interval between coupling and deposition was 157.33 ± 34.08 days (Fig 14). There were no significant differences between the two reproductive cycles (P>0.05).

The pre-egg laying shed occurred 28.8 ± 4.4 days before deposition, and it was possible to evaluate the embryonic vesicle 12.1 ± 2.3 days before deposition. There were no statistically significant differences between the two reproductive cycles (P>0.05).

Egg and slug counts. The mean number of eggs laid during the first reproductive cycle was 6.3 ± 2.3 , and the mean number of slugs was 1.5 ± 0.6 . There were no statistically significant differences in the mean number of eggs laid during the second reproductive cycle, 5.8 ± 2.7 (P>0.05). In contrast, the average number of slugs increased to 3.8 ± 2.4 , which was significantly different (P < 0.01)

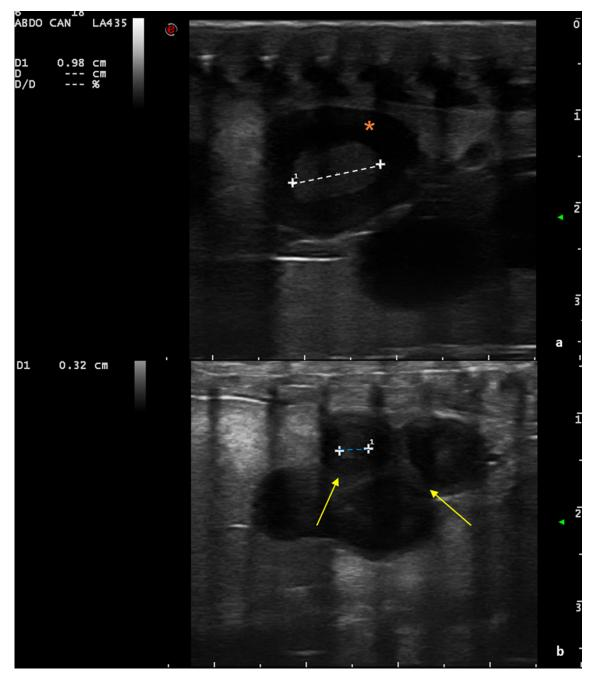

Fig 3. Follicles undergoing villogenesis (dotted lines) with some having an anechoic peripheral area. (a) (asterisk), and others with more pronounced external echogenicity (b) (arrows). The large bars on the right side and the lower margin indicate a distance of 1 cm. https://doi.org/10.1371/journal.pone.0199377.g003

Evaluation of hormonal trends

As reported in Table 1, the progesterone level increased during the reproductive cycle.

The hormone levels between deposition and the end of the CP, as well between the end of the CP and coupling, were lower than those measured between coupling and egg laying and were significantly different (P < 0.01). Although estradiol levels increased before coupling, there were no significant differences between coupling and egg laying. Hormone levels

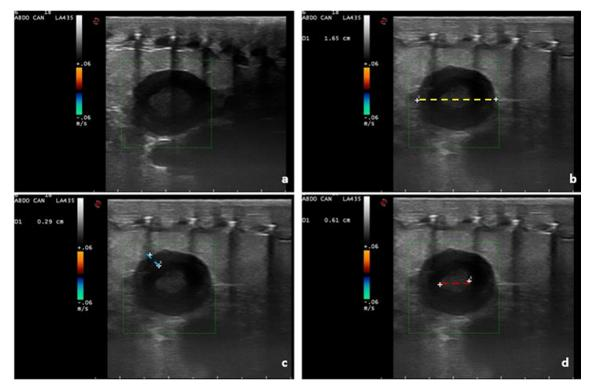

Fig 4. Follicle evaluation. Lack of vascularization (a); follicular diameter (dotted yellow line) (b); peripheral area with higher echogenicity (blue dotted line) (c); central hyperechoic area—yolk (red dotted line) (d).

PLOS ONE

increased almost 3-fold between deposition and the end of the CP, and those levels were maintained over the subsequent subperiods (Table 2).

This subdivision had some significant variations in relation to the FEM level. In particular, a higher level of FEM appeared within one month post-deposition, compared with that of the subsequent period, which ended with a rise in room temperature to 31° C (P<0.05). Between this rise in temperature and the coupling, the FEM level increased significantly and then decreased again after coupling (P<0.05) (Table 2).

Discussion

To improve the effectiveness of professional breeding programs, reliable techniques to monitor the animals' gonadal function are needed [7,11]. Our study is the first one to integrate anamnestic and behavioural evaluations with the use of two non-invasive diagnostic techniques, i.e. ultrasonography and faecal sex steroids analysis.

Ultrasound assessment

For many unconventional species including reptiles, it is important to consider the animal's sensitivity and stress levels and choose minimally invasive procedures, particularly if frequent monitoring of healthy individuals if needed [13,76,86]. Concerns about ultrasonography may be operator-dependence and the presence of artifacts [4,18,96]. Differently to Wasmeier et al. [96], IAOV was always similar to IEOV, being numerically lower in the first interval, higher in the second and lower in the third phase. Despite the differences between the average values, not significant differences were found, probably in relation to the wide range in follicle dimensions within phases. Based on our results we can affirm that the single operator approach can

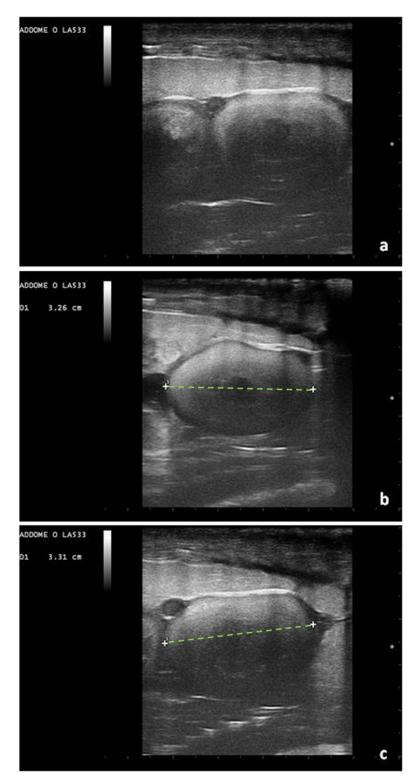

Fig 5. Follicular diameter >30 Mm (dotted lines). (b, c); oval shape (a, b, c). A less echogenic central area is present. The calcified shell is not yet noticeable.

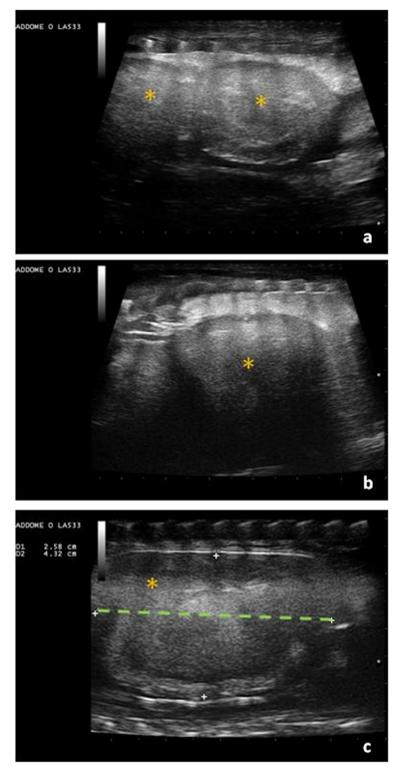

Fig 6. A more advanced stage of development. Structures (asterisks) greater than 30 mm in diameter (dotted line), in a more advanced stage of development. (a, b, c).

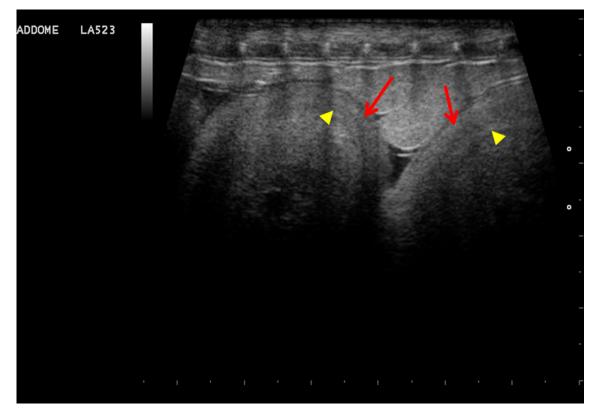

Fig 7. Eggs with calcified shell (arrows) and inner wall (arrowheads). https://doi.org/10.1371/journal.pone.0199377.g007

be accurate in this kind of measurement. The higher variabilities found in the last phase are probably dependent on the small dimensions of the follicles inducing a higher measurement error. The presence of air trapped under the scales as well as rib shadowing, are possible ultrasonographic artifacts which could compromise an adequate highlighting of coelomic structures [4,18]. Penetration of ultrasound waves has been optimized by applying an abundant layer of ultrasound gel between the probe and the animals body. Also, considering that rib shadowing may mimic the presence of follicles if near a large vessel, it was helpful useful to use the Color Doppler [4,18]. Usually the presence of these artifacts does not prevent a clear visualization of follicular structures [4]. Also in the present study, although the artifacts mentioned have been recognized, a clear evaluation of reproductive structures has been possible. Through manual containment and a ventro-lateral approach, visualization of the python's ovarian structures was possible, which is in accordance with the literature [18,24]. In this study a better visualization of structures was obtained by approaching on the right, except in one subject, who showed no substantial difference between sides. Currently, there is no data in the literature regarding a side preference for visualizing the tissues. Pythons have remarkable phenotypic plasticity of their visceral organs in response to ingestion of meals [97]. However, we did not notice significant displacement of the reproductive structures in relation to the time since the last meal, so as to prevent their evaluation. Follicles and eggs showed different ultrasound characteristics during the reproductive cycle, suggesting the existence of successive and distinct phases. Based on data collected from the animal's medical history, behavioural observation and ultrasound evaluation, we identified four phases of the reproductive cycle as follows:

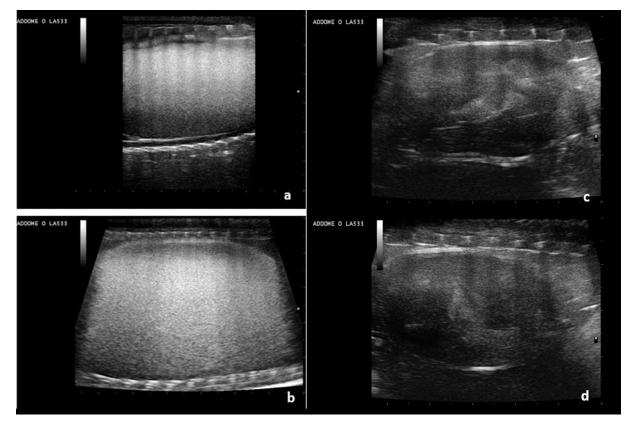

Fig 8. Three weeks before deposition. Some eggs are similar in size and appearance, i.e., oval-shaped and uniformly hyperechoic (a, b); Two eggs show irregular echogenicity (c, d); The female later deposited 7 fertile eggs and two slugs.

PLOS ONE

- Anovulatory phase, from egg laying to the end of the CP and the appearance of at least one follicle ≥5 mm in diameter
- Transition, from the end of the previous phase to coupling
- · Folliculogenesis, from coupling to the ultrasound recognition of the embryo
- Embryogenesis, from the end of folliculogenesis to egg laying

We also noted an additional phase that occurs when follicular development is not complete, indicated as follicular regression. This is similar to what has been previously reported in the literature about royal pythons, regarding the distinction between "follicular quiescence, atresia, and development to oviposition" [4]. Other authors have noted the presence of pre-vitellogenic follicles, vitellogenic follicles and eggs for both royal pythons and other snake species, such as the rainbow boa (*Epicrates cenchria*) and the reticulated python (*Python reticulatus*) [7,44,98].

Anovulatory phase. The anovulatory phase is characterized by the absence of significant ovarian activity. Prey was consumed regularly throughout this phase, as reported in the literature [2,5], and it was possible to recognize the ovarian stroma, due to the presence of small anechoic follicles. Egg deposition in the wild occurs primarily during the second half of the dry season, i.e., from mid-February to early April, then the females go into a period of reproductive quiescence until the second rainy season, between mid-September and mid-November [2,5,99]. In captivity, these environmental stimuli are simulated through conditioning, to

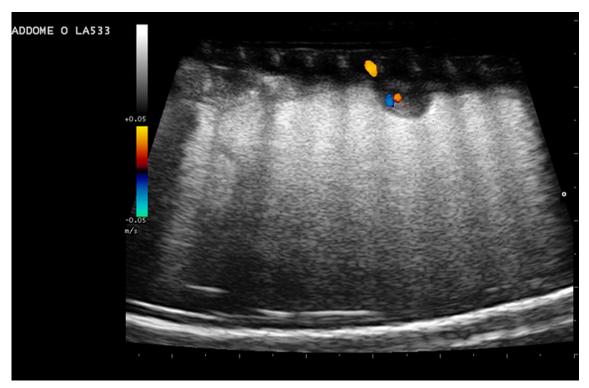

Fig 9. Eggs two weeks before deposition. The embryonic vesicle can be seen, and blood flow is highlighted by colour doppler. https://doi.org/10.1371/journal.pone.0199377.g009

encourage ovarian activity and passage from the anovulatory phase to the transition phase. Animals bred in standardized conditions experience a similar duration of the anovulatory phase and a fairly homogeneous response to the artificial variation in environmental conditions (especially temperature); therefore, they typically resume follicular development. This is in line with what has been reported in the literature; several authors emphasize the importance and effectiveness of conditioning [5,6,7].

Transition phase. In this study, the resumption of follicular development was identified as a transition phase. Considering the average duration of this phase, variability among individuals was noted by the high standard deviation value. This is in accordance with the literature, in relation to both interspecific and intraspecific variability in reptile reproduction [5,100,101]. Therefore, despite the uniform response of the females to this conditioning, the continuation of follicular development and ovarian activity could be influenced by other factors in addition to temperature, probably linked to the female itself, though without obvious clinical alteration. These factors diversify the reproductive response of individuals reared in standardized conditions, resulting in different follicular growth rates and different durations of the transition phase. Prior to mating, the animals fed regularly, in accordance with the literature [2,5].

Folliculogenesis. After mating, and the start of folliculogenesis, prey was still offered but the intake was less. The females also spent more time on the colder side of the rack, as well as inside the water dish. This is in line with the data reported in the literature regarding follicular development, less food intake, and the attempt to lower their body temperature [2,5]. At this stage, the ultrasound showed that the central echogenicity of the follicles was intensifying, likely due to yolk formation. This corresponds to the literature, in that during vitellogenesis the follicles change their colour from white to yellow and increase their size by 10 to 100 times

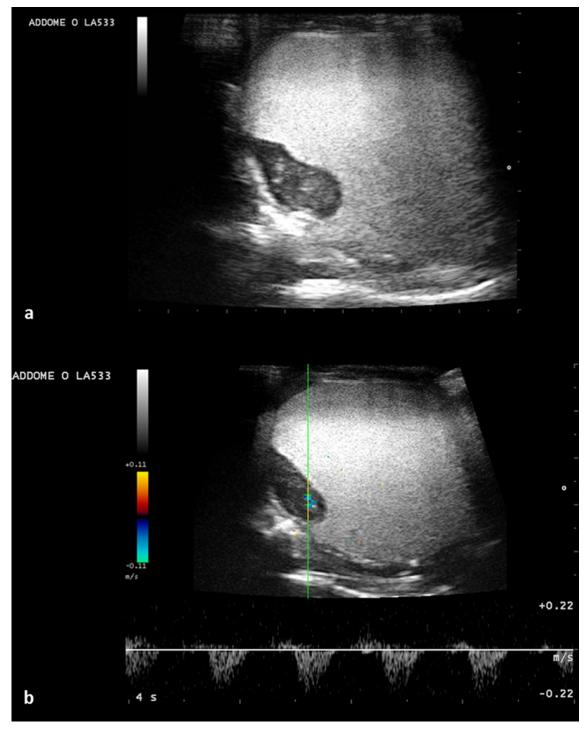

Fig 10. One day before deposition. evaluation of initial cardiac activity: Image from a B-mode video. (a) with Pulsed-Wave (PW) Doppler (b).

[102–104]. Additionally, during folliculogenesis, hepatomegaly was observed in some specimens. This confirms the literature in other reptile species, which reports that the liver significantly increases in volume during vitellogenesis, due to the role of the liver itself in transforming lipids into vitellogenin wich is subsequently deposited in the follicles [103,105].

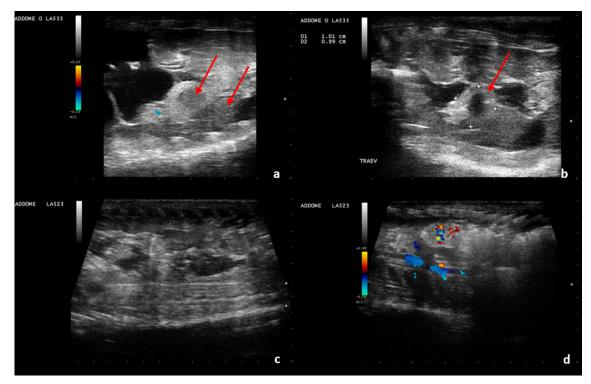

Fig 11. Few hours post-deposition. Ultrasound Evaluation. (a, b) A few hours after deposition some rounded structures characterized by peripheral hyperechogenicity and central hypoechogenicity are shown (arrows). Some anechoic fluid is also present. (c, d) One day after deposition, these structures are no longer clearly recognizable.

PLOS ONE

Although we can not exclude that the phenomenon is related to the digestion of a meal. Ovulation occurs during the follicular phase and is described as a phenomenon accompanied by the swelling of the caudal third of the female's body, with considerable variability among animals [2,5,6,7]. In this study, it was not possible to consistently identify the moment of ovulation; however, the pre-egg laying shed was seen about a month prior to egg deposition, confirming the literature [5]. Non-fertilized eggs, called slugs, are sometimes laid and are characterized by reduced dimensions and altered colour (yellowish) [5]. We evaluated the possibility of differentiating fertilized eggs from slugs early in the cycle, and due to the slugs' irregular appearance, they can be recognized about three weeks prior to deposition. There is no current literature on this subject.

Embryogenesis. Ultrasonography to evaluate embryonic vitality has been used in some reptiles species with good results [16,18,23–25,36,42]. We evaluated the embryos in *P. regius*, an oviparous species. Indeed, the embryonic vesicle can be observed about two weeks before deposition. By colour Doppler, it is possible to estimate the degree of the vascularization and initial cardiac activity near deposition. In particular, the systolic and diastolic peak velocity as well as heart frequency can be highlighted. This could be an important tool for monitoring the embryo viability. In the case of the royal python, it is possible to monitor the embryo development by following the increased size and evaluating the vascularization.

Follicular regression. We observed cases of follicular regression and distinguished such cases from physiological atresia that affects follicles during follicular development. Physiological atresia implies the normal reduction in follicle number during the reproductive cycle, from the highest number of follicles in the beginning to the lowest number of eggs deposited [4,47,106]. We considered follicular regression as the phenomenon that involves a massive

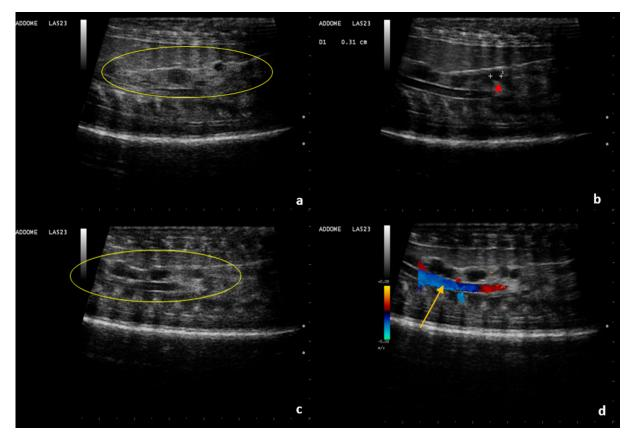

Fig 12. One month post-deposition ultrasound evaluation. (a, b, c) In the ovarian stroma (yellow oval), small roundish anechoic structures less than 5 mm in diameter are highlighted (arrowhead). (d) Aorta (arrow).

PLOS ONE

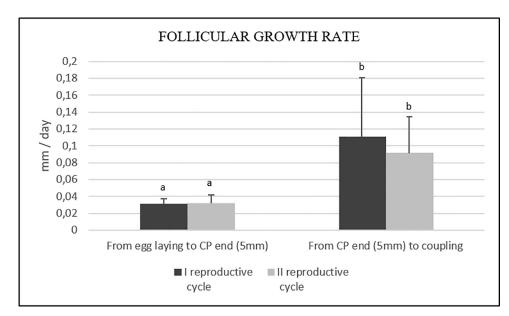

Fig 13. Average follicular growth rate (MM/Day) during the first and second reproductive cycles. Error bars represent the standard deviation. a, b: $P \le 0.05$.

https://doi.org/10.1371/journal.pone.0199377.g013

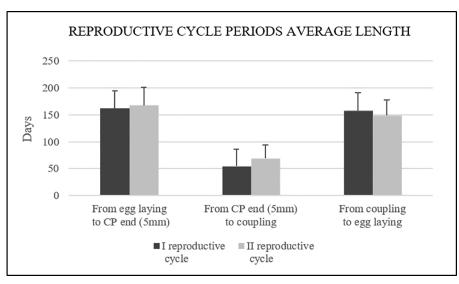

Fig 14. Phases average length in days during the first and second reproductive cycles. Error bars represent the standard deviation.

reabsorption of follicles that had already reached development, typical of the folliculogenesis, resulting in a return to the previous phases (anovulatory or transitional) until the beginning of the next cycle. This is in line with the literature. Cases of follicular regression where the reproductive cycle was completed without egg deposition have been reported in the royal python, as well as other snakes [4,8]. The causes of this phenomenon are not currently known. In the *Python brongersmai*, a connection with the presence or absence of the male at the time of follicular development was suggested [8], but has not been verified, as all reproductive females in the study were individually housed during follicular development, but not all experienced follicular regression.

Egg and slug counts. In this study, the average number of fertile eggs by deposition was equal to 6.3, which is consistent with the literature. In royal pythons, the average number of eggs laid is 6.5, and the average range is from 1 to 11 [6,7]. In comparing the two successive cycles, there were no significant differences in the phase duration, the follicular growth rate or the average number of fertile eggs laid. A significant increase in the average number of slugs was noted, without substantial changes in the management of the snakes. Slugs have been highlighted both in viviparous and oviparous species. To date, there are no clear explanations in the literature about their aetiology, but it seems to be linked to the presence of underlying pathologies of the females [107].

Hormonal trends evaluation. In addition to ultrasound evaluations, hormone tests for progesterone and 17β -estradiol were performed. To have a better picture of the female's reproductive activity, the ultrasonography data was integrated with the data on the sex steroids

Table 1. Mean FPM (ng/g) and mean FEM (pg/g) levels during the reproductive cycle. The number of fecal samples obtained for each phase of the reproductive cycle is shown in brackets. The analysis of variance was conducted through the Univariate Procedure of the General Linear Model (GLM), using the reproductive phases as fixed effect; Bonferroni Post Hoc Test was performed. Mean value \pm SE is reported. A, B: P ≤ 0.05 .

	From egg laying to CP end (5mm) (n = 14)	From CP end (5mm) to coupling (n = 8)	From coupling to egg laying (n = 66)	Р
FPM (ng/g)	38,71±4.52 a	66,75±4.15 ab	99,54±6.61 b	<0,001
FEM (pg/g)	82,55±15.90	103,57±8.39	75±4.78	0,382

https://doi.org/10.1371/journal.pone.0199377.t001

	From egg laying to CP end (5mm)		From CP end (5mm) to	From coupling to egg laying			Р
	Within one month of laying eggs (n = 6)	After at least 1 month from laying eggs (n = 8)	coupling (n = 8)	Follicles <20mm (n = 35)	Follicles 20- 30mm (n = 9)	Follicles >30mm (n = 22)	
FPM (ng/ g)	26,67±3.44 a	47,75±5.73 ab	66,75±4.15 abc	96,28±9.42 b	86,33±16.06 abc	110,12±11.26 bc	0,002
FEM (pg/ g)	110,31±25.41 b	61,74±18.20 a	103,57±14.85 b	65,16±5.25 a	103,09±14.85 b	79,15±9.14 a	0,023

Table 2. Mean FPM (ng/g) and Mean FEM (pg/g) levels during the reproductive cycle, further subdivided. The number of fecal samples obtained for each subperiod of the reproductive cycle is shown in brackets. ANOVA and Bonferroni Post Hoc Test was performed. A, B, C: $P \leq 0.05$.

https://doi.org/10.1371/journal.pone.0199377.t002

[108]. Detection of sex steroid levels in the serum is the most direct method of data collection; however, blood sampling can be difficult due to venous access and animal stress. Therefore, non-invasive detection methods were used, including the analysis of faecal and urinary hormone metabolites [60,61,63-74]. However, biological and technical factors related to the sampling and analysis (such as sex, age, and reproductive status of the animal, sample storage and transportation, the representativeness of the sub-sample selected for extraction and analysis if is not possible to collect the entire faecal mass) could complicate the interpretation of these results and must be considered and possibly standardized [78,109-112]. In this study, an increase in progesterone levels was observed during the reproductive cycle and then dropped sharply at the end of embryogenesis. Progesterone levels appeared significantly higher in the period between pairing and egg laying than in the anovulatory and transition phases. Progesterone levels increase during gestation in many vertebrate species to maintain the pregnancy. Also with regard to the non-mammalian vertebrates, this hormone seems to play important reproductive roles, such as deposition of egg-white proteins and inhibition of myometrium contractility. Egg progression is also favored by progesterone, as well as eggshell formation [49,55]. In viviparous species, the level of this hormone decreases after giving birth [49]. To date, there are no studies in the literature on the level of sex steroids in the royal python, either for plasma or faeces. However, some studies have been carried out on plasma sex steroid assays in other snake species. Considering the trend in hormonal levels, there appears to be a correlation between the increased progesterone in the royal python and the levels reported in other species. The plasma progesterone level appears to be significantly higher during gestation than during follicular development, which lowers after egg deposition in different snake species of snakes including the western diamondback rattlesnake (Crotalus atrox), monocled cobra (Naja kaouthia), cascavel (Crotalus durissus terrificus), western garter snake (Thamnophis elegans) and water moccasin (Agkistrodon piscivorus) [49,52,53,106,113,114]. Thus, the results from our study seem to support what is reported in the literature about the likely role of this hormone in maintaining gestation among reptile species [52–55]. Progesterone trend appears to be inversely related to the number of follicles and directly proportional to the follicles size. The faecal metabolites of this hormone appear to increase after the coupling, when the number of follicles decreases and instead the size of the follicles increases. However, these hypotheses cannot be expressed for estradiol, for which no trend with statistically significant variations during the reproductive cycle has been highlighted. Indeed, in this study the trend of faecal 17β -estradiol metabolites appeared irregular, with higher values within one month after deposition, and shortly before coupling. These results, however, are not in agreement with those reported in the literature, and differ from those of the plasma hormone levels for other snake species. The rattlesnake (Crotalus atrox), the monocled cobra (Naja kaouthia) and cascavel (Crotalus durissus terrificus) show higher levels of estradiol during follicular development and coupling than during gestation [49,106,113]. In the western rattlesnake (Crotalus oreganus), no

significant increase during the reproductive cycle has been reported [115]. There are currently few studies about the levels of sex steroid faecal metabolites in chelonians, veiled chameleons (*Chamaeleo calyptratus*) and blue-tongued lizards (*Tiliqua nigrolutea*), the latter was evaluated by monitoring the male reproductive activity [48,94,95]. Researchers considered the reproductive cycle of female veiled chameleons and noted a significant correlation between the plasma level concentrations of 17β -estradiol, progesterone and testosterone faecal metabolites and their respective hormones [48]. In addition, a high level of progesterone shortly before egg deposition was noted [48]. There are currently no reported studies on this method in ophidians. Though similarities between some lizards and snakes in the morphology and topography of the gonads were found. Due to the large number of species and the scarcity of available information in the literature, further studies regarding the appearance of ovarian structures during the reproductive cycle are needed [12]. Thus, it is important to carry out studies on individual species to expand our knowledge about it.

Study limitations. Although this study has achieved its aim, some limitations are present. First of all, hormonal profiles have not been validated in plasma measurements. This implies that we do not really know if there is a correlation between faecal and plasma hormonal levels. Moreover, having no precise numerical ranges and a sure match with plasma hormone levels, further interesting correlations can only be hypothesized, such as a correlation between hormonal levels and the size of the follicles. This limit mostly due to compliance with legislation (D.Lgs. of March 4, 2014, no. 26 which has implemented the Directive n. 2010/63 / EU), which requires that scientific studies not carried out on experimental animals kept in experimental establishments approved by the Ministry of Health, but bred for example by a private breeder (as in the case of the present study) cannot rely on techniques that cause pain equivalent to or greater than that caused by inserting a needle and therefore cannot rely on performing blood sampling. Moreover, due to the physiology of the species, in the subgroup considered for hormonal analysis every month the available samples were collected but it was not possible to have a sample for each animal at each stage of the reproductive cycle. Therefore, we got a pool of faecal samples for each reproductive stage. However, this study is intended as a descriptive evaluation of the reproduction cycle of the Royal python in the highest respect for animal welfare and hence in an absolutely noninvasive way. Thus, ss regards the hormonal evaluation, the aim of the study was not to identify numerical reference ranges, but rather only to evaluate whether for one or both of the hormones studied (progesterone and 17β-estradiol) was recognizable a trend of faecal metabolites apparently linked to the phases of the reproductive cycle, characterized by ultrasound. This evaluation has never been done before, and is just preliminary. Highlighted this apparent trend for a hormone (progesterone) and not to the other $(17\beta$ estradiol), surely we aim to deepen this topic evaluating the existence of a correlation with their plasma levels, on experimental animals, as a purpose of further study. Another limitation of the study, is related to the breeding management. After the oviposition all eggs have been removed and incubated separately; this may imply a change in hormone levels compared to those evaluated in females left with their eggs for the incubation period. However, having no control group, this study does not lend itself to a comparison in these terms.

Conclusions

This study confirms previous published findings that the different phases of a female ball pythons reproductive cycle can be identified by ultrasonography [4]. This technique has also proved to be important to early recognize the presence of slugs. Furthermore, our findings highlight the utility of colour Doppler in monitoring the embryo viability, evaluating vascularization and early heart activity. This study suggests that the evaluation of sex steroid faecal

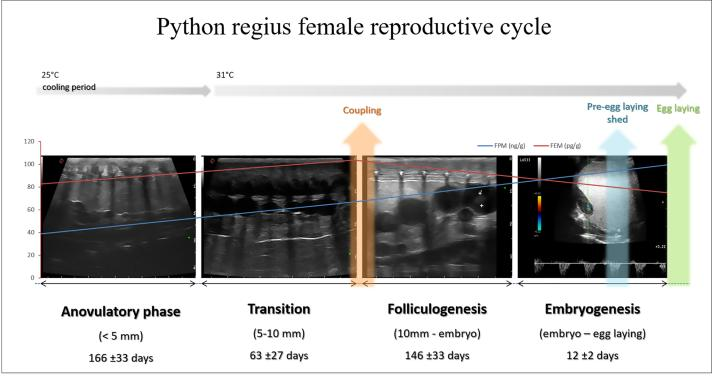

Fig 15. P. regius female reproductive cycle.

https://doi.org/10.1371/journal.pone.0199377.g015

metabolites levels, particularly progesterone, may provide further information on the reproductive cycle of females of this species. We believe that the female reproductive cycle of royal pythons kept in captivity can be schematized as shown in Fig 15.

In conclusion, the association between ultrasonography and the analysis of sex hormone faecal metabolites allows us to monitor the reproductive activity of female royal pythons bred in captivity.

Supporting information

S1 Video. One day before deposition. Evaluation of initial cardiac activity. B-mode video with pulsed-wave (PW) Doppler. (AVI)

S2 Video. Evaluation of initial cardiac activity by colour doppler. B-mode video with Colour Doppler, one day before deposition. (AVI)

Acknowledgments

We would like to thank the staff of "MC Snakes" for the technical support provided.

Author Contributions

Conceptualization: Mara Bertocchi, Igor Pelizzone, Francesco Di Ianni.

Data curation: Mara Bertocchi, Patrizia Ponzio, Elisabetta Macchi, Federico Righi, Nicola Di Girolamo, Enrico Bigliardi, Carla Bresciani.

Formal analysis: Patrizia Ponzio, Elisabetta Macchi, Federico Righi.

Investigation: Mara Bertocchi, Igor Pelizzone, Enrico Bigliardi, Laura Denti, Francesco Di Ianni.

Methodology: Mara Bertocchi, Igor Pelizzone, Nicola Di Girolamo, Francesco Di Ianni.

Supervision: Mara Bertocchi, Enrico Parmigiani, Enrico Bigliardi, Francesco Di Ianni.

Validation: Patrizia Ponzio, Elisabetta Macchi.

Writing - original draft: Mara Bertocchi, Patrizia Ponzio, Elisabetta Macchi.

References

- 1. Stahl SJ. Reptile production medicine. Seminars in Avian and Exotic Pet Medicine. 2001; 10: 140–150.
- 2. De Vosjoli P, Klingenberg R, Barker T, Barker D. The ball python manual. Santee, California: Advanced Vivarium Systems; 1995.
- Sillman AJ, Carver JK, Loew ER. The photoreceptors and visual pigments in the retina of a boid snake, the ball python (*Python regius*). J Exp Biol. 1999; 202: 1931–1938. PMID: 10377274
- 4. Nielsen EL, Maxence-Hespel A, Kottwitz JJ, Cole R. Evaluation of the follicular cycle in ball pythons (*Python regius*). J Herpetol Med Surg. 2016; 26: 108–116.
- 5. Sutherland C. Ball pythons: a complete guide to *Python regius*. Neptune City, NY: TFH Publications, Incorporated; 2009.
- 6. Rossi J, Rossi R. Husbandry of North American colubrid snakes. J Herpetol Med Surg. 2000; 10: 24–33.
- 7. Stahl SJ. Veterinary management of snake reproduction. Vet Clin Exot Anim. 2002; 5: 615–636.
- 8. DeNardo DF, Autumn K. Effect of male presence on reproductive activity in captive female blood pythons, *Python curtus*. Copeia. 2001; 2001: 1138–1141.
- Sykes JMT. Updates and practical approaches to reproductive disorders in reptiles. Vet Clin North Am Exot Anim Pract. 2010; 13: 349–373. https://doi.org/10.1016/j.cvex.2010.05.013 PMID: 20682424
- Di Ianni F, Parmigiani E, Pelizzone I, Bresciani C, Gnudi G, Volta A, et al. Comparison between intramuscular and intravenous administration of oxytocin in captive-bred red-eared sliders (*Trachemys* scripta elegans) with nonobstructive egg retention. Journal of Exotic Pet Medicine. 2014; 23: 79–84.
- Graham L, Schwarzenberger F, Möstl E, Galama W, Savage A. A versatile enzyme immunoassay for the determination of progestogens in feces and serum. Zoo Biol. 2001; 20: 227–236.
- Lasley BL, Kirkpatrick JF. Monitoring ovarian function in captive and free-ranging wildlife by means of urinary and fecal steroids. J Zoo Wildl Med. 1991; 212: 23–31.
- Schwarzenberger F, Möstl E, Palme R, Bamberg E. Faecal steroid analysis for non-invasive monitoring of reproductive status in farm, wild and zoo animals. Anim Reprod Sci. 1996; 42: 515–526.
- Brown JL, Wasser S, Wildt D, Graham LH, Monfort S. Faecal steroid analysis for monitoring ovarian and testicular function in diverse carnivore, primate, and ungulate species. Int J Mam Biol. 1997; 62: 27–31.
- Stahlschmidt Z, Brashears J, Denardo D. The use of ultrasonography to assess reproductive investment and output in pythons. Biol J Linn Soc. 2011; 103: 772–778.
- Isaza R, Ackerman N, Jacobson ER. Ultrasound imaging of the coelomic structures in the Boa constrictor (Boa constrictor). Vet Radiol Ultrasound. 1993; 34: 445–450.
- Redrobe S. Aspects of ultrasonography of the snake. Proceedings of the Association of Reptilian and Amphibian Veterinarians. 1997; 183–186.
- Schilliger LH. Ultrasound examination in reptiles: restraint, positioning, artifacts and patient examination. 2010. Available from: http://clinvet-auteuil.com/IMG/pdf/LS-Ultrasound.pdf. Cited 30 May 2016.
- Wallace SS, Mahaffey MB, Miller DM, Thompson FN, Chakraborty PK. Ultrasonographic appearance of the ovaries of dogs during the follicular and luteal phases of the estrous cycle. Am J Vet Res. 1992; 53: 209–215. PMID: 1575386
- Silverman S. Diagnostic imaging of exotic pets. Vet Clin North Am Exot Anim Pract. 1993; 23: 1287– 1299.

- Schildger B, Casares M, Kramer M, Spörle H, Gerwing M, Rübel A, et al. Technique of ultrasonography in lizards, snakes and chelonians. Seminars in Avian and Exotic Pet Medicine. 1994; 3: 147–155.
- 22. Hanzen C, Pieterse M, Scenczi O, Drost M. Relative accuracy of the identification of ovarian structures in the cow by ultrasonography and palpation per rectum. Vet J. 2000; 159: 161–170. https://doi.org/10. 1053/tvjl.1999.0398 PMID: 10712804
- Hernandez-Divers S, Hernandez-Divers SH. Diagnostic imaging of reptiles. In Practice. July/August 2001: 370–390.
- 24. Hochleitner C, Hochleitner M. Ultrasound in reptiles. Proc Assoc Rept Amph Vet. 2004: 41–44.
- Stetter MD. Ultrasonography. In: Mader DR, editor. Reptiles Medicine and Surgery, 2nd edition. St Louis, Missouri: Saunders Elsevier; 2006. pp665–674.
- Gnudi G, Volta A, Di Ianni F, Bonazzi M, Manfredi S, Bertoni G. Use of ultrasonography and contrast radiography for snake gender determination. Vet Radiol Ultrasound. 2009; 50: 309–311. PMID: 19507397
- 27. Bigliardi E, Ferrari L. Contrast-enhanced ultrasound of the normal canine prostate gland. Vet Radiol Ultrasound. 2011; 52: 107–110. PMID: 21322396
- Volta A, Manfredi S, Vignoli M, Russo M, England GC, Rossi F, et al. Use of contrast-enhanced ultrasonography in chronic pathologic canine testes. Reprod Domest Anim. 2014; 49: 202–209. https://doi. org/10.1111/rda.12250 PMID: 24237178
- 29. Di lanni F, Volta A, Pelizzone I, Manfredi S, Gnudi G, Parmigiani E. Diagnostic sensitivity of ultrasound, radiography and computed tomography for gender determination in four species of lizards. Vet Radiol Ultrasound. 2015; 56: 40–45. https://doi.org/10.1111/vru.12186 PMID: 25065912
- **30.** Kuchling G. Ultrasound scanning as an effective tool in the conservation of Chelonians. Int Zoo Yearb. 2015; 49: 22–30.
- Casares M, Rubel A, Honegger RE. Observations on the female reproductive cycle of captive giant tortoises (*Geochelone spp.*) using ultrasound scanning. J Zoo Wildl Med. 1997; 28: 267–273. PMID: 9365938
- Hofmeyr MD. Egg production in *Chersina angulata*: an unusual pattern in a Mediterranean climate. J Herpetol. 2004; 38: 172–179.
- Manire CA, Byrd L, Therrien CL, Martin K. Mating-induced ovulation in loggerhead sea turtles, caretta. Zoo Biol. 2008; 27: 213–225. https://doi.org/10.1002/zoo.20171 PMID: 19360619
- **34.** Chen TY, Lee YT, Chi CH. Observation of reproductive cycle of female yellow-margined box turtle (*Cuora flavomarginata*) using radiography and ultrasonography. Zoo Biol. 2011; 30: 689–698. <u>https://doi.org/10.1002/zoo.20376 PMID: 22147596</u>
- Kawazu I, Suzuki M, Maeda K, Kino M, Koyago M, Moriyoshi M, et al. Ovulation induction with folliclestimulating hormone administration in hawksbill turtles *Eretmochelys imbricata*. Curr Herpetol. 2014; 33: 88–93.
- Sainsbury AW, Gili C. Ultrasonographic anatomy and scanning technique of the coelomic organs of the bosc monitor (*Varanus exanthematicus*). J Zoo Wildl Med. 1991; 22: 421–433.
- 37. Sacchi R, Pellitteri-Rosa D, Capelli A, Ghitti M, Di Paoli A, Bellati A, et al. Studying the reproductive biology of the common wall lizard using ultrasonography. J Zool. 2012; 287: 301–310.
- Prades RB, Lastica EA, Acorda JA. Ultrasound features of the kidneys, urinary bladder, ovarian follicles and vaginal sacs of female water monitor lizard (*Varanus marmoratus*, Weigmann, 1834). Philippine Journal of Veterinary and Animal Sciences. 2013; 39: 115–124.
- Pimm RH, Dutton C, O'Handley S, Mastromonaco GF. Assessment of the reproductive status of female veiled chameleons (*Chamaeleo calyptratus*) using hormonal, behavioural and physical traits. Zoo Biol. 2015; 34: 20–32. https://doi.org/10.1002/zoo.21185 PMID: 25393418
- Schilliger L, Tessier D, Pouchelon JL. Proposed standardization of the two-dimensional echocardiographic examination in snakes. J Herpetol Med Surg. 2006; 16: 90–102.
- Snyder PS, Shaw NG, Heard DJ. Two-dimensional echocardiographic anatomy of the snake heart (*Python molurus bivittatus*). Vet Radiol Ultrasound. 1999; 40: 66–72. PMID: 10023997
- Wilkinson R, Hernandez-Divers S, Lafortune M, Calvert I, Gumpenberger M, Mac Arthur S. Diagnostic imaging techniques. In: McArthur S, Wilkinson R, Meyer J, editors. Medicine and surgery of tortoises and turtles. Ames, Iowa: Blackwell Publishing; 2004. pp. 187–238.
- 43. Banzato T, Russo E, Finotti L, Milan MC, Gianesella M, Zotti A. Ultrasonographic anatomy of the coelomic organs of boid snakes (*Boa constrictor imperator, Python regius, Python molurus molurus*, and *Python curtus*). Am J Vet Res. 2012; 73: 634–645. https://doi.org/10.2460/ajvr.73.5.634 PMID: 22533394
- Enriquez KL, Lastica EA, Acorda JA. Ultrasonographic features of the reproductive organs of captive Asian reticulated pythons, *Python reticulatus* (Schneider, 1801)(Reptilia: Squamata: Pythonidae). Philippine Journal of Veterinary Medicine. 2011; 48: 70–76.

- Taylor EN, DeNardo DF. Reproductive ecology of western diamond-backed rattlesnakes (*Crotalus atrox*) in the Sonoran desert. Copeia. 2005; 2005: 152–158.
- 46. Schatz S, Palme R. Measurement of faecal cortisol metabolites in cats and dogs: a non-invasive method for evaluating adrenocortical function. Vet Res Commun. 2001; 25: 271–287. PMID: 11432429
- 47. Norris DO. Vertebrate endocrinology. Tokio: Elsevier Academic Press; 2007.
- Kummrow MS, Gilman C, Mackie P, Smith DA, Mastromonaco GF. Noninvasive analysis of fecal reproductive hormone metabolites in female veiled chameleons (*Chamaeleo calyptratus*) by enzyme immunoassay. Zoo Biol. 2011; 30: 95–115. https://doi.org/10.1002/zoo.20318 PMID: 21319212
- 49. Taylor EN, DeNardo DF, Jennings DH. Seasonal steroid hormone levels and their relation to reproduction in the western diamond-backed rattlesnake, *Crotalus atrox* (Serpentes: Viperidae). Gen Comp Endocrinol. 2004; 136: 328–337. https://doi.org/10.1016/j.ygcen.2004.01.008 PMID: 15081832
- Alkindi AY, Mahmoud IY, Woller MJ, Plude JL. Oviductal morphology in relation to hormonal levels in the snapping turtle, *Chelydra serpentina*. Tissue Cell. 2006; 38: 19–33. <u>https://doi.org/10.1016/j.tice</u>. 2005.10.001 PMID: 16384588
- Bigliardi E, Bresciani C, Callegari D, Di Ianni F, Morini G, Parmigiani E, et al. Use of aglepristone for the treatment of P(4) induced insulin resistance in dogs. J Vet Sci. 2014; 15: 267–271. <u>https://doi.org/</u> 10.4142/jvs.2014.15.2.267 PMID: 24378588
- 52. Highfill DR, Mead RA. Sources and levels of progesterone during pregnancy in the garter snake, *Thamnophis elegans*. Gen Comp Endocrinol. 1975; 27: 389–400. PMID: 1222903
- Naulleau G, Fleury F. Changes in plasma progesterone in female Vipera aspis L. (Reptilia, Viperidae) during the sexual cycle in pregnant and nonpregnant females. Gen Comp Endocrinol. 1990; 78: 433– 443. PMID: 2347489
- Bonnet X, Naulleau G, Bradshaw D, Shine R. Changes in plasma progesterone in relation to vitellogenesis and gestation in the viviparous snake *Vipera aspis*. Gen Comp Endocrinol. 2001; 121: 84–94. https://doi.org/10.1006/gcen.2000.7574 PMID: 11161773
- Custodia-Lora N, Callard IP. Progesterone and progesterone receptors in reptiles. Gen Comp Endocrinol. 2002; 127: 1–7. PMID: 12161195
- Cooper TR, Trunkfield HR, Zanella AJ, Booth WD. An enzyme-linked immunosorbent assay for cortisol in the saliva of man and domestic farm animals. J Endocrinol. 1989; 123: R13–R16. PMID: 2607243
- Vincent IC, Michell AR. Comparison of cortisol concentrations in saliva and plasma of dogs. Res Vet Sci. 1992; 53: 342–345. PMID: 1334567
- Graham LH, Brown JL. Cortisol metabolism in the domestic cat and implications for non-invasive monitoring of adrenocortical function in endangered felids. Zoo Biol. 1996; 15: 71–82.
- Berkeley EV, Kirkpatrick JF, Schaffer NE, Bryant WM, Threlfall WR. Serum and fecal steroid analysis of ovulation, pregnancy, and parturition in the black rhinoceros (*Diceros bicornis*). Zoo Biol. 1997; 16: 121–132.
- Goymann W, Mostl E, Van't Hof T, East ML, Hofer H. Noninvasive fecal monitoring of glucocorticoids in spotted hyenas, *Crocuta crocuta*. Gen Comp Endocrinol. 1999; 114: 340–348. https://doi.org/10. 1006/gcen.1999.7268 PMID: 10336822
- Harper JM, Austad SN. Fecal glucocorticoids: a noninvasive method of measuring adrenal activity in wild and captive rodents. Physiol Biochem Zool. 2000; 73: 12–22. <u>https://doi.org/10.1086/316721</u> PMID: 10685902
- Wasser SK, Hunt KE, Brown JL, Cooper K, Crockett CM, Bechert U, et al. A generalized fecal glucocorticoid assay for use in a diverse array of nondomestic mammalian and avian species. Gen Comp Endocrinol. 2000; 120: 260–275. https://doi.org/10.1006/gcen.2000.7557 PMID: 11121291
- **63.** Dehnhard M, Clauss M, Lechner-Doll M, Meyer HH, Palme R. Noninvasive monitoring of adrenocortical activity in roe deer (*Capreolus capreolus*) by measurement of fecal cortisol metabolites. Gen Comp Endocrinol. 2001; 123: 111–120. https://doi.org/10.1006/gcen.2001.7656 PMID: 11551112
- Hayssen V, Harper JM, DeFina R. Fecal corticosteroids in agouti and non-agouti deer mice (*Peromyscus maniculatus*). Comp Biochem Physiol A Mol Integr Physiol. 2002; 132: 439–446. PMID: 12020660
- Morrow CJ, Kolver ES, Verkerk GA, Matthews LR. Fecal glucocorticoid metabolites as a measure of adrenal activity in dairy cattle. Gen Comp Endocrinol. 2002; 126: 229–241. <u>https://doi.org/10.1006/ gcen.2002.7797</u> PMID: 12030779
- 66. Dehnhard M, Schreer A, Krone O, Jewgenow K, Krause M, Grossmann R. Measurement of plasma corticosterone and fecal glucocorticoid metabolites in the chicken (*Gallus domesticus*), the great

cormorant (*Phalacrocorax carbo*), and the goshawk (*Accipiter gentilis*). Gen Comp Endocrinol. 2003; 131: 345–352. PMID: <u>12714017</u>

- Ganswindt A, Palme R, Heistermann M, Borragan S, Hodges JK. Non-invasive assessment of adrenocortical function in the male African elephant (*Loxodonta africana*) and its relation to musth. Gen Comp Endocrinol. 2003; 134: 156–166. PMID: 14511986
- Good T, Khan MZ, Lynch JW. Biochemical and physiological validation of a corticosteroid radioimmunoassay for plasma and fecal samples in oldfield mice (*Peromyscus polionotus*). Physiol Behav. 2003; 80: 405–411. PMID: 14637242
- Touma C, Sachser N, Mostl E, Palme R. Effects of sex and time of day on metabolism and excretion of corticosterone in urine and feces of mice. Gen Comp Endocrinol. 2003; 130: 267–278. PMID: 12606269
- Turner JW, Nemeth R, Rogers C. Measurement of fecal glucocorticoids in parrotfishes to assess stress. Gen Comp Endocrinol. 2003; 133: 341–352. PMID: 12957478
- Hunt KE, Trites AW, Wasser SK. Validation of a fecal glucocorticoid assay for steller sea lions (*Eume-topias jubatus*). Physiol Behav. 2004; 80: 595–601. <u>https://doi.org/10.1016/j.physbeh.2003.10.017</u> PMID: 14984791
- 72. Negrao JA, Porcionato MA, De Passille AM, Rushen J. Cortisol in saliva and plasma of cattle after ACTH administration and milking. J Dairy Sci. 2004; 87: 1713–1718. <u>https://doi.org/10.3168/jds.</u> S0022-0302(04)73324-X PMID: 15453483
- Groschl M. Current status of salivary hormone analysis. Clin Chem. 2008; 54: 1759–1769. https://doi. org/10.1373/clinchem.2008.108910 PMID: 18757583
- 74. Hernandez CE, Thierfelder T, Svennersten-Sjaunja K, Berg C, Orihuela A, Lidfors L. Time lag between peak concentrations of plasma and salivary cortisol following a stressful procedure in dairy cattle. Acta Vet Scand. 2014; 56: 56–61.
- 75. Touma C, Palme R. Measuring fecal glucocorticoid metabolites in mammals and birds: the importance of validation. Ann N Y Acad Sci. 2005; 1046: 54–74. <u>https://doi.org/10.1196/annals.1343.006</u> PMID: 16055843
- 76. Brasfield SM, Talent LG, Janz DM. Reproductive and thyroid hormone profiles in captive western fence lizards (*Sceloporus occidentalis*) after a period of brumation. Zoo Biol. 2008; 27: 36–48. <u>https:// doi.org/10.1002/zoo.20159 PMID</u>: 19360602
- Walker SL, Waddell WT, Goodrowe KL. Reproductive endocrine patterns in captive female and male red wolves (*Canis rufus*) assessed by fecal and serum hormone analysis. Zoo Biol. 2002; 21: 321– 335.
- Millspaugh JJ, Washburn BE. Use of fecal glucocorticoid metabolite measures in conservation biology research: considerations for application and interpretation. Gen Comp Endocrinol. 2004; 138: 189– 199. https://doi.org/10.1016/j.ygcen.2004.07.002 PMID: 15364201
- 79. Goymann W. Noninvasive monitoring of hormones in bird droppings: physiological validation, sampling, extraction, sex differences, and the influence of diet on hormone metabolite levels. Ann N Y Acad Sci. 2005; 1046: 35–53. https://doi.org/10.1196/annals.1343.005 PMID: 16055842
- Moore MC, Whittier JM, Crews D. Sex steroid hormones during the ovarian cycle of an all-female, parthenogenetic lizard and their correlation with pseudosexual behavior. Gen Comp Endocrinol. 1985; 60: 144–153. PMID: 4065527
- Amey AP, Whittier JM. Seasonal patterns of plasma steroid hormones in males and females of the bearded dragon lizard, *Pogona barbata*. Gen Comp Endocrinol. 2000; 117: 335–342. https://doi.org/ 10.1006/gcen.2000.7426 PMID: 10764545
- Rhen T, Sakata JT, Zeller M, Crews D. Sex steroid levels across the reproductive cycle of female leopard geckos, *Eublepharis macularius*, from different incubation temperatures. Gen Comp Endocrinol. 2000; 118: 322–331. https://doi.org/10.1006/gcen.2000.7477 PMID: 10890571
- Edwards A, Jones SM. Changes in plasma progesterone, estrogen, and testosterone concentrations throughout the reproductive cycle in female viviparous blue-tongued skinks, *Tiliqua nigrolutea* (Scincidae), in Tasmania. Gen Comp Endocrinol. 2001; 122: 260–269. https://doi.org/10.1006/gcen.2001. 7634 PMID: 11356038
- Radder RS, Shanbhag BA, Saidapur SK. Pattern of plasma sex steroid hormone levels during reproductive cycles of male and female tropical lizard, *Calotes versicolor*. Gen Comp Endocrinol. 2001; 124: 285–292. https://doi.org/10.1006/gcen.2001.7711 PMID: 11742511
- Lovern MB, Wade J. Sex steroids in green anoles (*Anolis carolinensis*): uncoupled maternal plasma and yolking follicle concentrations, potential embryonic steroidogenesis, and evolutionary implications. Gen Comp Endocrinol. 2003; 134: 109–115. PMID: 14511980

- Ganesh C, Yajurvedi H. Profile of serum sex-steroids during vitellogenic and oviductal egg-retention phases of the reproductive cycle in the oviparous lizard, *Mabuya carinata* (Schnn.). Journal of Advanced Zoology. 2007; 28: 84–88.
- Holmes KM, Cree A. Annual reproduction in females of a viviparous skink (*Oligosoma maccanni*) in a subalpine environment. J Herpetol. 2006; 40: 141–151.
- Heulin B, Garnier D, Surget-Groba Y, Deunff J. Plasma levels of estradiol during vitellogenesis and early gestation in oviparous and viviparous lacerta (Zootoca) vivipara. Amphib-Reptil. 2008; 29: 135– 139.
- Schwarzenberger F, Fredriksson G, Schaller K, Kolter L. Fecal steroid analysis for monitoring reproduction in the sun bear (*Helarctos malayanus*). Theriogenology. 2004; 62: 1677–1692. https://doi.org/ 10.1016/j.theriogenology.2004.03.007 PMID: 15511554
- Palme R, Touma C, Arias N, Dominchin M, Lepschy M. Steroid extraction: get the best out of faecal samples. Wien Tierarztl Monatsschr. 2013; 100: 238–246.
- García-Valdez MV, Chamut S, Jahn GA, Arce OEA, Manes ME. Plasmatic Estradiol and Progesterone Variations During the Reproductive Cycle of Captive Female Argentine Red Tegu Lizards, *Tupinambis rufescens*. Herpetological Conservation and Biology. 2016; 11: 519–526.
- Pryce CR, Jurke M, Shaw HJ, Sandmeier IG, Doebeli M. Determination of ovarian cycle in goeldi's monkey (*Callimico goeldii*) via the measurement of steroids and peptides in plasma and urine. J Reprod Fertil. 1993; 99: 427–435. PMID: 8107025
- Dobeli M, Ruhli M, Pfeiffer M, Rubel A, Hon-Egger R, Isenbugel E. Preliminary results on faecal steroid measurements in tortoises. In: Scaftenaar, Buiter RM, Dielman SJ, editors. The first international symposium on faecal steroid monitoring in zoo animals. Rotterdam; 1992. pp. 73–83.
- Casares VM. Untersuchungen zum fortpflanzungsgeschehen bei riesenschildkröten (*Geochelone elephantopus* und *G. gigantea*) und landschildkröten (*Testudi graeca* und *T. hermanni*) anhand von ultraschalldiagnostik und steroidanalysen im kot. Zool Gart. 1995; 65: 50–76.
- Atkins N, Jones SM, Edwards A. Fecal testosterone concentrations may not be useful for monitoring reproductive status in male blue-tongued lizards (*Tiliqua nigrolutea*: Scincidae). J Herpetol. 2002; 36: 106–109.
- 96. Wasmeier GH, Melnychenko I, Voigt JU, Zimmermann WH, Eschenhagen T, Schineis N, et al. Reproducibility of transthoracic echocardiography in small animals using clinical equipment. Coron Artery Dis. 2007; 18(4):283–91. https://doi.org/10.1097/MCA.0b013e3280d5a7e3 PMID: 17496492
- Hansen K, Pedersen PBM, Pedersen M, Wang T. Magnetic Resonance Imaging Volumetry for Noninvasive Measures of Phenotypic Flexibility during Digestion in Burmese Pythons. Physiol. Biochem. Zool. 2013; 86(1): 149–58. https://doi.org/10.1086/668915 PMID: 23303329
- De Camilo JEM, Asa CS, Ettling JA. Comparative follicular dynamics between the Brazilian rainbow boa (Epicrates cenchria cenchria) and the ball python (Python regius). In Proceedings, Annual Conference of the American Association of Zoo Veterinarians; Columbus, OH; 1999. pp. 95–96.
- Aubret F, Bonnet X, Harris M, Maumelat S. Sex differences in body size and ectoparasite load in the ball python, *Python regius*. J Herpetol. 2005; 39: 315–320.
- 100. Shine R. Reproductive strategies in snakes. Proc Biol Sci. 2003; 270: 995–1004. https://doi.org/10. 1098/rspb.2002.2307 PMID: 12803888
- 101. Vitt LJ. Diversity of reproductive strategies among Brazilian lizards and snakes: the significance of lineage and adaptation. In: Hamlett WC, editor. Reproductive biology of South American vertebrates. New York: Springer-Verlag; 1992. pp. 135–149.
- Zug GR. Herpetology: an introductory biology of amphibians and reptiles. San Diego, California: Academic Press Inc; 1993.
- 103. Jones SM. Hormonal regulation of ovarian function in reptiles. In: Norris DO, Lopez KH, editors. Hormones and reproduction of vertebrates: reptiles. San Diego: Elsevier/Academic Press; 2011. pp. 89–113.
- Taylor EN, DeNardo DF. Hormones and reproductive cycles in snakes. In Norris DO, Lopez KH, editors. Hormones and reproduction of vertebrates. San Diego: Elsevier; 2011. pp. 355–372.
- 105. Gavaud J. Vitellogenesis in the lizard lacerta vivipara jacquin. II. Vitellogenin synthesis during the reproductive cycle and its control by ovarian steroids. Gen Comp Endocrinol. 1986; 63: 11–23. PMID: 3770443
- 106. Tumkiratiwong P, Meesuk W, Chanhome L, Aowphol A. Reproductive patterns of captive male and female monocled cobra, *Naja kaouthia* (lesson, 1831). Zool Stud. 2012; 51: 692–700.
- Mader DR. Perinatology. In: Mader DR, editor. Reptiles Medicine and Surgery, 2nd edition. St Louis, Missouri: Saunders Elsevier; 2006. Pp365–375.

- 108. Lance VA, Rostal DC, Elsey RM, Trosclair PL 3rd. Ultrasonography of reproductive structures and hormonal correlates of follicular development in female American alligators, *Alligator mississippiensis*, in southwest Louisiana. Gen Comp Endocrinol. 2009; 162: 251–256. https://doi.org/10.1016/j.ygcen. 2009.03.021 PMID: 19344723
- Khan MZ, Altmann J, Isani SS, Yu J. A matter of time: evaluating the storage of fecal samples for steroid analysis. Gen Comp Endocrinol. 2002; 128: 57–64. PMID: 12270788
- **110.** Terio KA, Brown JL, Moreland R, Munson L. Comparison of different drying and storage methods on quantifiable concentrations of fecal steroids in the cheetah. Zoo Biol. 2002; 21: 215–222.
- 111. Lynch JW, Khan MZ, Altmann J, Njahira MN, Rubenstein N. Concentrations of four fecal steroids in wild baboons: short-term storage conditions and consequences for data interpretation. Gen Comp Endocrinol. 2003; 132: 264–271. PMID: 12812774
- Tempel DJ, Gutiérrez R. Factors related to fecal corticosterone levels in California spotted owls: implications for assessing chronic stress. Conserv Biol. 2004; 18: 538–547.
- 113. Almeida-Santos SM, Abdalla FM, Silveira PF, Yamanouye N, Breno MC, Salomao MG. Reproductive cycle of the neotropical *Crotalus durissus terrificus*: I. Seasonal levels and interplay between steroid hormones and vasotocinase. Gen Comp Endocrinol. 2004; 139: 143–150. https://doi.org/10.1016/j. ygcen.2004.09.001 PMID: 15504392
- 114. Graham SP, Earley RL, Guyer C, Mendonca MT. Innate immune performance and steroid hormone profiles of pregnant versus nonpregnant cottonmouth snakes (*Agkistrodon piscivorus*). Gen Comp Endocrinol. 2011; 174: 348–353. https://doi.org/10.1016/j.ygcen.2011.09.015 PMID: 21986088
- 115. Lind CM, Husak JF, Eikenaar C, Moore IT, Taylor EN. The relationship between plasma steroid hormone concentrations and the reproductive cycle in the northern Pacific rattlesnake, *Crotalus oreganus*. Gen Comp Endocrinol. 2010; 166: 590–599. https://doi.org/10.1016/j.ygcen.2010.01.026 PMID: 20138180