

AperTO - Archivio Istituzionale Open Access dell'Università di Torino

**Natural trematode infestation in feral Nebrodi Black pigs: pathological investigations**

**This is the author's manuscript**

*Original Citation:*

*Availability:*

This version is available <http://hdl.handle.net/2318/59726> since

*Terms of use:*

Open Access

Anyone can freely access the full text of works made available as "Open Access". Works made available under a Creative Commons license can be used according to the terms and conditions of said license. Use of all other works requires consent of the right holder (author or publisher) if not exempted from copyright protection by the applicable law.

(Article begins on next page)



## UNIVERSITÀ DEGLI STUDI DI TORINO

This Accepted Author Manuscript (AAM) is copyrighted and published by Elsevier. It is posted here by agreement between Elsevier and the University of Turin. Changes resulting from the publishing process - such as editing, corrections, structural formatting, and other quality control mechanisms - may not be reflected in this version of the text. The definitive version of the text was subsequently published in

*Vet Parasitol*, 159(1):37-42, 2009, doi: 10.1016/j.vetpar.2008.10.017.

You may download, copy and otherwise use the AAM for non-commercial purposes provided that your license is limited by the following restrictions:

- (1) You may use this AAM for non-commercial purposes only under the terms of the CC-BY-NC-ND license.
- (2) The integrity of the work and identification of the author, copyright owner, and publisher must be preserved in any copy.
- (3) You must attribute this AAM in the following format: Creative Commons BY-NC-ND license (<http://creativecommons.org/licenses/by-nc-nd/4.0/deed.en>),

<http://dx.doi.org/10.1016/j.vetpar.2008.10.017>

**Natural trematode infestation in feral Nebrodi Black pigs:**

# Pathological investigations

Capucchio Maria Teresa<sup>a,\*</sup>, Catalano Deborah<sup>a</sup>, Di Marco Vincenzo<sup>b</sup>,  
Russo Miriam<sup>b</sup>, Aronica Vincenzo<sup>b</sup>, Tomaselli Amedeo<sup>d</sup>, Lazzara Alessandro<sup>c</sup>,  
Amedeo Stefano<sup>a</sup>, Scaglione Frine Eleonora<sup>a</sup>, Dore Bruno<sup>c</sup>, Guarda Franco<sup>a</sup>

<sup>a</sup> Department of Animal Pathology, School of Veterinary Medicine, University of Torino, Via Leonardo Da Vinci 44, 10095 Grugliasco (Torino), Italy

<sup>b</sup> Istituto Zooprofilattico Sperimentale della Sicilia, Via S. Andrea 96, 98051 Barcellona P.G. (Messina), Italy

<sup>c</sup> Human and Animal Biology Department, University of Torino, Via Accademia Albertina 13, 10100 Torino, Italy

<sup>d</sup> AUSL n85, Via Medici, 98076 S. Agata di Militello (Messina), Italy

<sup>e</sup> Region of Sicily, Development Services, Agriculture and Forest Local Authority, Viale Regione Siciliana, 90145 Palermo, Italy

Few studies describe the parasites of pigs bred in the wild state, although pigs are a known reservoir of trematode infestation. This article reports the results of a retrospective study carried out from January 2003 to June 2007 on 3021 Nebrodi Black male and female pigs, regularly slaughtered, aged between 8 months and 4 years. *Fasciola hepatica* and *Dicrocoelium dendriticum* flukes were detected in 143 (4.37%) of 3021 livers. The predominant histological features were multifocal to diffuse chronic hepatitis, with fibrosis and severely thickened walls of the bile ducts and chronic parietal, sometimes nodular inflammation. *F. hepatica* infestation was frequently associated with marked hyperplasia and hypertrophy of the submucosal glands. The study results confirm the important role swine play in the transmission of trematode infestations, indicate the prevalence of these parasites in the Nebrodi Park area, and draw attention to the need for a prophylaxis plan to prevent the spread of infestation to ruminants and humans living in the area.

## 1. Introduction

In the last 50 years, intensive pig breeding has reduced the incidence of parasite infestation and the number of different parasite species. Because of the lack of spontaneous feeding on the natural external environment, helminth infestations in pigs housed in intensive systems have nearly disappeared. Nonetheless, infestations by parasites with a direct or an indirect biological cycle can often be observed in swine living in the wild, such as Nebrodi Black pigs (Poglayen et al., 1991).

Here, we describe trematode infestations (*Fasciola hepatica* and *Dicrocoelium dendriticum*) and liver involvement in a wild population of Black pigs living in the Nebrodi Park protected area (Messina, Sicily).

Trematodes are flukes of the Trematoda class in the phylum Platyhelminthes that affect animals and humans. *F. hepatica* may be the main pathogen for fascioliasis, or 'liver rot' quite common in ruminants, but rare in pigs, horses, dogs, cats, rabbits, guinea pigs, squirrels, deer and beavers (Jones et al., 1997). However, a wide variety of mammals including humans (Bergsmann et al., 1957; Gironi and Brambilla, 1964; Ziegler et al., 1975; Beresford, 1976; Jones et al., 1977; Helfenstein et al., 2000; Cristmann et al., 2002; Sorokina et al., 2003) may be infested by ingestion, with watercress ingestion the most common

Corresponding author. Tel.: +39 011 6709035; fax: +39 011 6709031.  
E-mail address: mariateresa.capucchio@unito.it (M.T. Capucchio).

cause of the infestation. The parasite is much less well adapted to non-ruminants hosts, and ectopic infestations may develop in the lungs or subcutaneous tissues.

These parasites have a worldwide distribution throughout the temperate and tropical regions.

The life cycle of *F. hepatica* needs an intermediate host, typically snails of the genus *Lymnaea*. Eggs hatch miracidia which penetrate the snails and undergo a series of developmental stages (sporocysts-redia-daughter redia), leading to the release of cercariae. The cercariae are released into the external environment and deposited on vegetation, where they remain until ingested by the final host.

*D. dendriticum* is another trematode responsible for hepatobiliary damage. The adult worms reside in the bile ducts of ruminants (Camara et al., 1996; Otranto and Traversa, 2002, 2003), and can also be found in camels, horses, pigs, rabbits, dogs, cervids but rarely in humans (Vasallo Matilla, 1971; Bygbjerg and Gomme, 1980; Azizova et al., 1988; Drabick et al., 1988; Helmy and Al Mathal, 2003; Rack et al., 2004). The adult worms produce eggs which are excreted with the feces. Two intermediate hosts are known: a terrestrial snail and an ant. The final host is infested by ingestion of ants during grazing.

All sorts of mammalian species are exposed to trematode infection, but species susceptibility and pathological findings differ widely. Ruminants (cattle and sheep) have low resistance to these parasites, especially to *F. hepatica* which produces severe bile duct lesions. Cattle are more resistant to fascioliasis than sheep, and acquired resistance is well known in the adult cow (Doyle, 1973; Haroun and Hillyer, 1986).

*F. hepatica* may occasionally parasitize other mammals, particularly pigs and horses (Nansen et al., 1975; Prestwood et al., 1975; Owen, 1977; Luengo et al., 1984; Apt et al., 1993). Pigs are considered highly resistant to this parasite, and in experimentally infested pigs an intense fibrotic tissue encapsulating the flukes has been reported (Nansen et al., 1972).

Here we describe the macroscopical and histologic features of lesions observed in cases of natural distomatosis in feral Black pigs caused by parasites of the Fasciolidae family (*F. hepatica*) and of the Dicrocoelidae family (*D. dendriticum*).

## 2. Materials and methods

The study was conducted over a 54-month period from January 2003 to June 2007 on 3021 Nebrodi Black pigs, regularly slaughtered at a private slaughterhouse under official veterinary control. The pigs were between 8

months and 4 years old, both male and female, and came from different farms in the Nebrodi Park area.

Livers samples were collected from October to March, in the period when most Nebrodi Black pigs are slaughtered for the production of typical local products.

All livers were macroscopically observed and those found positive for flukes were sent to the laboratory for detailed investigation. The gall bladders and common bile duct were opened and grossly visible flukes were identified. The parasites were collected and fixed in 10% buffered formalin. After washing under running water (12-24 h), the parasites were diaphanized in lactophenol of Amman and then examined by light microscopy (Leica Microsystems S.p.A., DM LS2) for identification.

Prevalence, mean intensity of infection, standard deviation, median and range were calculated for each detected parasite species.

Samples with gross appearance of evident lesions (n = 96) were fixed in 10% neutral buffered formalin and stained with hematoxylin and eosin. The composition of glandular secretions was analyzed by histochemical staining with periodic acid Schiff (PAS) and Alcian blue using the critical electrolyte concentration technique (CEC) at different concentrations of magnesium chloride (0.1-1.0 M) (Pearse, 1985; Salvetti et al., 2003).

Small samples from six livers were also processed for electron microscopy. After formalin fixation, the tissue was post-fixed in 1% osmium for 2 h, dehydrated in acetone and embedded in Spurr resin. Semithin sections were stained with toluidine blue and ultrathin sections were contrasted with uranyl acetate and lead citrate. The grids were read on a transmission electron microscope (Zeiss mod. EM 109 JD).

## 3. Results

*F. hepatica* and *D. dendriticum* flukes were detected in 143 (4.73%) of 3021 livers: 54 livers contained *F. hepatica* and 64 contained *D. dendriticum* flukes; co-infestation with both parasites was determined in 25 pigs aged >12 months (Table 1).

The intensity of infestation varied across the study period, since most samples were collected from October to March of each year (Table 2). The mean intensity of infestation, standard deviation, median values and range are shown in Table 1. Except for the 14 cases of massive infestation (10-50 flukes in the liver sample), in the remaining 129 samples, 1-10 flukes per sample were detected (Table 1). Almost all (90%) affected pigs were aged between 10 months and 2 years and the most intense infestation was detected in animals aged >12 months.

**Table 1**  
Number of flukes recovered, mean, standard deviation, median values and range.

Parasite species	No. of positive livers (%)	No. of flukes recovered (no. of cases)	Mean	S.D.	Median values	Range
<i>Fasciola hepatica</i>	54 (37.76)	1-10 (48)	5.16	2.75	5	1-10
		10-50 (6)	13.5	2.73	13	11-18
<i>Dicrocoelium dendriticum</i>	64 (44.76)	1-10 (56)	7.19	1.99	7.5	3-10
		10-50 (8)	23.25	5.23	23	15-31
Co-infestation	25 (17.48)	<i>Fasciola hepatica</i> 1-10	4.04	2.16	4	1-8
		<i>Dicrocoelium dendriticum</i> 1-10	8.36	1.68	9	5-10

**Table 2**

Number of Nebrodi Black pigs collected in different periods between 2003 and 2007 and prevalence of liver flukes.

Year	Period	No. of pigs	No. of parasitized livers	%
2003	January 2003–March 2003	314	17	5.14
	April 2003–September 2003	17		
2004	October 2003–March 2004	717	26	3.44
	April 2004–September 2004	38		
2005	October 2004–March 2005	407	8	1.86
	April 2005–September 2005	24		
2006	October 2005–March 2006	798	37	4.40
	April 2006–September 2006	42		
2007	October 2006–March 2007	647	55	8.28
	April 2007–June 2007	17		
		Total 3021	Total 143 (4.73%)	Mean 4.62

Histological examination was carried out on 96 livers that showed gross lesions: 47 showed lesions caused by *F. hepatica* and 49 showed lesions caused by *D. dendriticum*.

The livers infested by *D. dendriticum* showed severe lesions associated with many different parasites of the bile ducts (Figs. 1 and 2). Multifocal areas of fibrosis with granulomatous foci characterized by mixed cells infiltration and numerous eosinophils were present. In one liver sample the lesions caused by *D. dendriticum* were especially conspicuous, with severe diffuse sclerosis and severe suppurative angiitis involving the entire organ. Also observed were multifocal granulomas with many parasite eggs surrounded by mononuclear inflammatory cells and giant cells (Fig. 3). Dilated bile ducts with normal wall thickness were noted. No calcium deposits were observed.

Infestation by *F. hepatica* involving the entire organ was determined in 47 livers. Macroscopic migratory tracts were diffuse on the surface. The gall bladder and bile ducts appeared dilated with thickened walls and the inner surface was covered by a yellow-greenish material. Numerous mature flukes were observed in the bile ducts (Fig. 4).

Histologically, a perlobular chronic hepatitis with pronounced increase of interlobular connective tissue



Fig. 1. Pig, liver. Surface disseminated with evident tracks of migratory flukes in *Dicrocoelium dendriticum* infestation.

was seen. The biliary ducts showed thickened walls with parietal chronic inflammation involving the mucosa and submucosa. The inflammatory cells (lymphocytes, monocytes, plasma cells, macrophages and numerous eosinophils) were organized in granulomatous nodules around

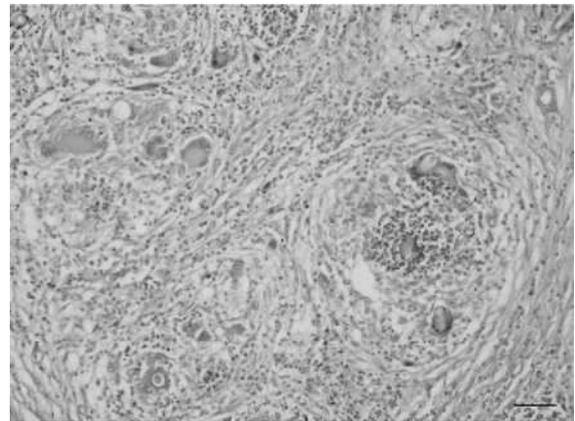

Fig. 2. Pig, liver. Bile duct containing a cross-section of a *Dicrocoelium dendriticum* fluke. Severe inflammatory and reparative reaction present in the surrounding parenchyma. Hematoxylin and eosin. Bar = 250  $\mu$ m.

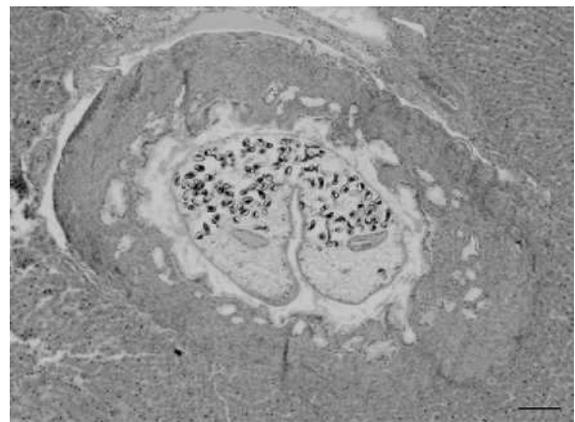

Fig. 3. Pig, liver. Granuloma with numerous parasite eggs, surrounded by mononuclear inflammatory cells and giant cells. Hematoxylin and eosin. Bar = 100  $\mu$ m.

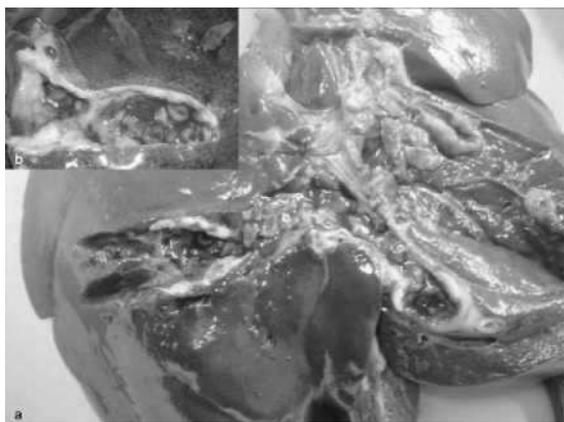

Fig. 4. Pig, liver surface. (a) Gall bladder and dilated bile ducts with thickened walls and an inner surface covered by a yellow-greenish material. Numerous mature *Fasciola hepatica* flukes in the bile ducts. (b) Gall bladder with evident thickened wall and chronic granulomatous inflammation.

the bile ducts. The surrounding parenchyma were infiltrated by a large number of cells, mainly eosinophils and lymphoid cells. Diffuse fibroblastic reaction noted throughout the liver was organized in small nodules associated with the inflammatory cells in some cases. The bile duct epithelium was frequently necrotic as was the submucosal layer (Fig. 5). In the major bile ducts, marked hyperplasia and hypertrophy of the branching adenomeres were observed in the submucosa. The proliferation composed of voluminous mucous cells with a spherical nucleus and clear cytoplasm was surrounded by fibrous tissue and infiltrated by lymphocytes and eosinophils. The glandular secretions stained strongly positive with PAS. The Alcian blue CEC method showed alcianophilia only at a concentration of 0.1 M magnesium chloride. Ultrastructural investigations revealed the presence of glandular cells in the submucosa of the bile ducts. The cytoplasm of

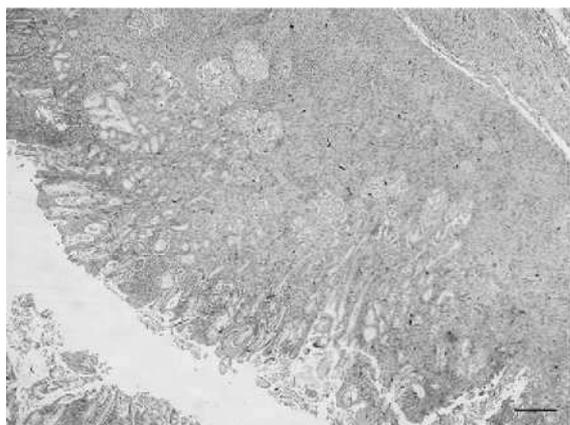

Fig. 5. Pig, liver. Bile ducts with parietal chronic inflammation involving the mucosa and the submucosa. Inflammatory cells (lymphocytes, monocytes, plasma cells, macrophages and numerous eosinophils) around the bile ducts and infiltrating the surrounding parenchyma. Marked hyperplasia and hypertrophy of submucosal glandular cells. Hematoxylin and eosin. Bar = 500  $\mu$ m.

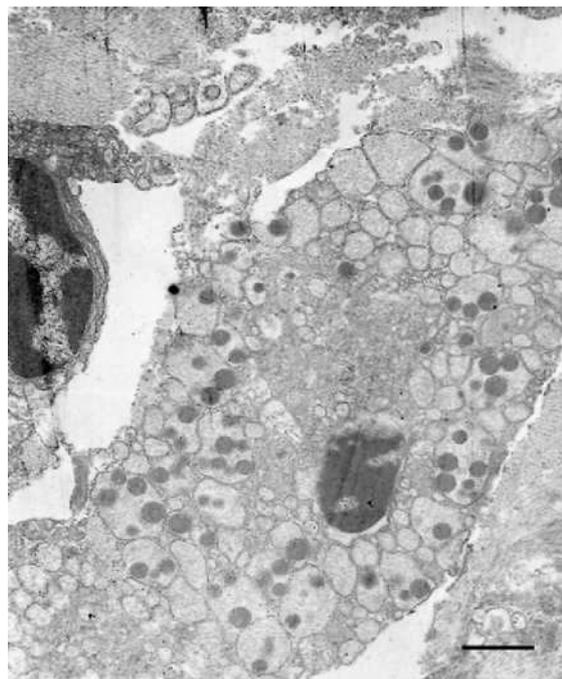

Fig. 6. Pig, liver. Glandular cell of the bile duct submucosa; the cytoplasm contains many clear vacuoles with dark granules. Electron microscopy. Bar = 1196 nm.

the cells was characterized by many clear vacuoles, with some dark granules that appeared to be prosecretory structures migrating to the apical cell surface and discharging their contents into the gland lumen (exocytosis) or to be directly released into the lumen (apocrine secretory mechanism) (Fig. 6).

Bile duct thickening and marked hyperplasia of the glands observed in the submucosa were detected only in the livers affected by fascioliasis and especially where infestation was massive (six cases).

#### 4. Discussion and conclusions

Few published data describe the parasites of pigs bred in a wild state and of wild boars (Boch and Horchner, 1961; Foreyt and Tood, 1972; Prestwood et al., 1975; Cotteleer and Fameree, 1982; Arru et al., 1983; Barutzki et al., 1990; Poglayen et al., 1991; Eslami and Farsad-Hamdi, 1992; Bollo et al., 1993; Boucher et al., 2005; Jarvis et al., 2007). With this study, we were able to examine numerous feral pigs and so obtain interesting information on hepatic parasitosis in these animals. Of particular interest was finding parasites like *F. hepatica* and *D. dendriticum* which are considered infrequent in the pig. In a recent study by Valero and Mas-Coma (2000) on the viability of meta-cercariae of *F. hepatica* experimentally obtained from eggs shed by naturally infected sheep, cattle, pigs and donkeys on the Northern Bolivian Altiplano, it was found that the metacercarial viability in pigs is similar to that in sheep and cattle, suggesting that the pig may have a high transmission capacity. However, the descriptions of natural infestation by trematodes in this species are

sporadic (Foreyt and Tood, 1972; Barutzki et al., 1990; Eslami and Farsad-Hamdi, 1992; Apt et al., 1993; Bollo et al., 1993; Valero and Mas-Coma, 2000) and detailed investigations about lesions are rare (Ross et al., 1967; Dalchow et al., 1971). Experimentally, the pig is a resistant animal to these parasites. Trematode infestation causes serious hepatic lesions mainly characterized by severe fibrosis (Horchner and Dalchow, 1972; Nansen et al., 1972, 1974).

In the feral Black pigs examined in our study, the lesions caused by *F. hepatica* were noted to be severe and diffuse. In cattle, this parasite generally involves the visceral aspect of liver, causing serious chronic angiocolitis with secondary increased bile duct wall thickness and calcium deposition. In sheep and other species, the lesions are more widespread, calcium deposition is normally absent, and fibrous reaction is less severe, allowing to the parasite to survive and dilate the bile duct lumen. In pigs and horses, the lesions are diffuse, calcification is absent, and the duct walls are rarely thickened with severe glandular proliferations. In our study, the bile duct walls were conspicuously thickened and severe hypertrophy/hyperplasia of the mucous glands was detected in almost all cases. Generally, the bile ducts are composed of a simple cuboidal/columnar epithelium, with goblet cells in the largest ducts, and mucous and serous glands disseminated in the mucosal layer. In the pig, however, this glandular tissue is normally scarce (Nickel et al., 1979). The conspicuous engrossment of these glands represents a reaction to pathological insults caused in this case by the passage of *Fasciolae* which are able to survive at length in the pig's bile ducts.

In experimental studies on pigs, glandular hyperplasia has been observed in association with marked hyperplasia and hypertrophy of the epithelium of the bile ducts (Nansen et al., 1972). In our study, we never observed nodular lesions like those in domestic pigs Nieberle and Cohrs (1970) reported to be caused by larval forms during migration in the liver parenchyma.

Histochemical staining to reveal the nature of the glandular secretions indicated that they contain both neutral (PAS positive) and acidic non-sulphated mucosubstances. In fact, the Alcian blue CEC method stained the secretions blue only at a very low electrolyte concentration (0.1 M); this excluded sulphated glycosaminoglycans, but neutral glycoproteins were revealed by PAS staining.

Parasitism is a biological indicator of an animal's welfare and state of health. Severe natural infestation by trematodes in feral Black pigs reflects the prevalence of these parasites in the Nebrodi Park area. The Nebrodi Park is a natural park near the city of Messina. It encompasses some of Sicily's most extensive woodlands, along with meadows and cultivated lands. Because of the park's environmental variety, it sustains complex faunal communities of small mammals, reptiles, amphibians and nesting or migratory birds. Many different animal species such as cattle, small ruminants, horses and pigs breed within the park territory.

The study by Valero and Mas-Coma (2000) confirmed the important role of swine in the transmission of fascioliasis and the great importance for controlling

human and animal fascioliasis. The presence of many animal species breeding in the same habitat, such as pigs and cattle in the Nebrodi, requires mandatory activation of intense prophylactic measures to prevent the spread of this parasitosis and of other infectious diseases (such as tuberculosis) to ruminants and humans.

## Acknowledgments

This study was funded by grants from the Region of Sicily, Agriculture and Forest Local Authority, Development Services.

The authors wish to thank Giuseppina Bellonio, Alessandra Sereno, Laura Chiappino, Grazia Rubino and Antonio Lastra for their technical assistance and Drs. Filippo Settineri and Giuseppe Vivaldi Maimone for providing the samples.

## References

- Apt, W., Aguilera, X., Vega, F., Alcaino, H., Zulantay, I., Apt, P., Gonzales, V., Retamal, C., Rodriguenze, J., Sandoval, J., 1993. Prevalence of fascioliasis in humans, horses, pigs, and wild rabbits in 3 Chilean provinces. *Bol. Ofic. Sanit. Panam.* 115, 405-414. Arru, E., Leoni, A., Guarda, F., Pau, S., Sapino, S., 1983. *Anatomia Patologica delle parassitosi dello stomaco nei cinghiali sardi vissuti allo stato libero. Selezione Veterinaria* 24, 61-72. Azizova, O.M., Sagieva, A.T., Israilova, S., Sadykov, V.M., Shirinova, N.S., 1988. *Dicrocoelium lanceatum* infestation in humans (based on autopsy data). *Med. Parasitol.* 2, 26-28. Barutzki, D., Schoierer, R., Gothe, R., 1990. Helminth infections in wild boars in enclosures in southern Germany: species spectrum and infection frequency. *Tierarztliche-Praxis* 18, 529-534. Beresford, O.D., 1976. A case of fascioliasis in man. *Vet. Rec.* 98, 15. Bergsmann, O., Marek, A., Ninol, H., 1957. A case of *Fasciola hepatica* in man. *Munch. Med. Wochenschr.* 99, 985-987. Bollo, E., Rosignoli, M., Morosino, A., Schoder, C., 1993. *Patologia dell'infestazione da Fasciola epatica nel cinghiale. Obiettivi e Documenti Veterinari* 14, 55-58. Boch, J., Horchner, F., 1961. Untersuchungen iiber Helminthen des Schwarzwildes. *Z. Parasitenk.* 21, 113-122. Boucher, J.M., Hanosset, R., Augot, D., Bart, J.M., Morand, M., Piarroux, R., Pozet-Bouhier, F., Losson, B., Cliquet, F., 2005. Detection of *Echinococcus multilocularis* in wild boars in France using PCR techniques against larval form. *Vet. Parasitol.* 129, 259-266. Bygbjerg, I.C., Gomme, G., 1980. *Dicrocoelium dendriticum* eggs in human feces. A case report from Denmark. *Ugeskr. Laeger.* 142, 523. Camara, L., Pfister, K., Aeschlimann, A., 1996. Histopathological analysis of bovine livers infested by *Dicrocoelium dendriticum*. *Vet. Res.* 27, 87-92. Cotteleer, C., Fameree, L., 1982. Eimeriidae and helminths of swine and wild boar in Belgium. Incidence of antitoxoplasmic antibodies. *Schweizer. Arch. Tierheilk.* 124, 37-47. Cristmann, M., Henrick, R., Mayer, G., Ell, C., 2002. Infection with *Fasciola hepatica* causing elevated liver-enzyme results and eosinophilia—serologic and endoscopic diagnosis and therapy. *Z. Gastroenterol.* 40, 801-806. Dalchow, W., Horchner, F., Zschneid, K., 1971. Occurrence and extent of *Fasciola hepatica* in pigs. *Berl. Munch. Tierarztl. Wochenschr.* 84, 402-405. Doyle, J.J., 1973. The relationship between the duration of a primary infection and the subsequent development of an acquired resistance to experimental infections with *Fasciola hepatica* in calves. *Res. Vet. Sci.* 14, 97-103. Drabick, J.J., Egan, J.E., Brown, S.L., Vick, R.G., Sandman, B.M., Neafie, R.C., 1988. Dicroceliasis (lancet fluke disease) in an HIV seropositive man. *JAMA* 259, 567-568. Eslami, A., Farsad-Hamdi, S., 1992. Helminth parasites of wild boar, *Sus scrofa* in Iran. *J. Wild. Dis.* 28, 316-318. Foreyt, W.J., Tood, A.C., 1972. The occurrence of *Fascioloides magna* and *Fasciola hepatica* together in the livers of naturally infected cattle in south Texas, and the incidence of the flukes in cattle, white-tailed deer, and feral hogs. *J. Parasitol.* 58, 1010-1011.

- Gironi, G., Brambilla, R., 1964. Infestation by *Fasciola hepatica* in man. Presentation of a case. *Minerva. Med.* 55, 3972-3977. Haroun, E.M., Hillyer, G.V., 1986. Resistance to fascioliasis—a review. *Vet. Parasitol.* 20, 63-93. Helmy, M.M., Al Mathal, E.M., 2003. Human infection with *Dicrocoelium dendriticum* in Riyadh district (Saudi Arabia). *J. Egypt. Soc. Parasitol.* 33, 139-144. Helfenstein, E., Kayser, S., Locher, G., 2000. Human fascioliasis symptoms. A case report with review of the literature. *Schweiz. Rundsch. Med. Prax.* 89, 1427-1435. Horchner, F., Dalchow, W., 1972. Experimental *Fasciola hepatica* infection in swine. *Berl. Munch. Tierarztl. Wochenschr.* 85, 184-188. Jarvis, T., Kapel, C., Moks, E., Talvik, H., Magi, E., 2007. Helminths of wild boar in the isolated population close to the northern border of its habitat area. *Vet. Parasitol.* 150, 366-369. Jones, T.C., Hunt, R.D., King, N.W. (Eds.), 1997. *Veterinary Pathology*. 6th ed. Williams and Wilkins, Baltimore, pp. 658-663. Jones, E.A., Kay, J.M., Milligan, H.P., Owens, D., 1977. Massive infection with *Fasciola hepatica* in man. *Am. J. Med.* 63, 836-842. Luengo, J., Arata, N., Luengo, M., Araya, N., 1984. Anatomopathological study of the liver in horses with fascioliasis. *Bol. Chil. Parasitol.* 39, 43-46. Nansen, P., Andersen, S., Harmer, E., Riising, H.J., 1972. Experimental fascioliasis in the pig. *Exp. Parasitol.* 31, 247-254. Nansen, P., Andersen, S., Harmer, E., 1974. The course of an experimental liver fluke infection in the pig. *Acta Vet. Scand.* 5, 138-140. Nansen, P., Andersen, S., Hesselholt, M., 1975. Experimental infection of the horse with *Fasciola hepatica*. *Exp. Parasitol.* 37, 15-19. Nieberle, K., Cohrs, P. (Eds.), 1970. *Lehrbuch der speziellen pathologischen Anatomie der Haustiere*. Fischer, Stuttgart, pp. 550-555. Nickel, R., Schummer, A., Seiferle, E. (Eds.), 1979. *Trattato di Anatomia degli animali domestici*. Ambrosiana, Milano, 120 pp. Otranto, D., Traversa, D., 2003. Dicrocoeliosis of ruminants: a little known fluke disease. *Trends Parasitol.* 19, 12-15. Otranto, D., Traversa, D., 2002. A review of dicrocoeliosis of ruminants including recent advances in the diagnosis and treatment. *Vet. Parasitol.* 107, 317-335. Owen, J.M., 1977. Liver fluke infection in horses and ponies. *Equine Vet. J.* 1, 29-31. Pearse, A.G.E., 1985. *Histochemistry. Theoretical and Applied Analytical technology*, 4th ed., vol. 2. Churchill, Livingstone, Edinburgh. Poglayen, G., Ambrosi, M., Capelli, G., Piancastrelli, M., 1991. Fauna elmintica gastro-intestinale del cinghiale (*Sus scrofa*): esperienze in Italia centrale. *Obiettivi e Documenti veterinari* 10, 49-54. Prestwood, A.K., Kellogg, F.E., Pursglave, S.R., Hayes, F.A., 1975. Helminth parasitisms among intermingling insular populations of white-tailed deer, feral cattle, and feral swine. *J. Am. Vet. Med. Assoc.* 166, 787-789. Rack, J., Adusu, E., Jelinek, T., 2004. Human infection with *Dicrocoelium dendriticum*. *Dtsch. Med. Wochenschr.* 129, 2538-2540. Ross, J.G., Dow, C., Todd, J.R., 1967. The pathology of *Fasciola hepatica* infection in pigs: a comparison of the infection in pigs and other hosts. *Br. Vet. J.* 123, 317-322. Salvetti, N.R., Gimeno, E.J., Canal, A.M., Lorente, J.A., Ortega, H.H., 2003. Histochemical study of the extracellular matrix components in the follicular wall of induced polycystic ovaries. *Braz. J. Morphol. Sci.* 20, 93-100. Sorokina, N.P., Moskvina, A.S., Gorokhov, V.V., 2003. Human fascioliasis caused by *Fasciola hepatica*. *Med. Parazitol. (Mosk)* 1, 37-39. Valero, M.A., Mas-Coma, S., 2000. Comparative infectivity of *Fasciola hepatica* metacercariae from isolates of the main and secondary reservoir animal host species in the Bolivian Altiplano high human endemic region. *Folia Parasitol.* 47, 17-22. Vasallo Matilla, F., 1971. Finding of *Dicrocoelium dendriticum* eggs in human feces. *Med. Trop.* 47, 134-142. Ziegler, K., Osten, M., Lafrenz, M., Moller, F.W., 1975. Human infestation with liver flukes. *Z. Gesamte. Inn. Med.* 30, 344-346.